

Sections for practical exam

Introduction to Histology Course

First year Medical Students

2015/2016

Epithelium

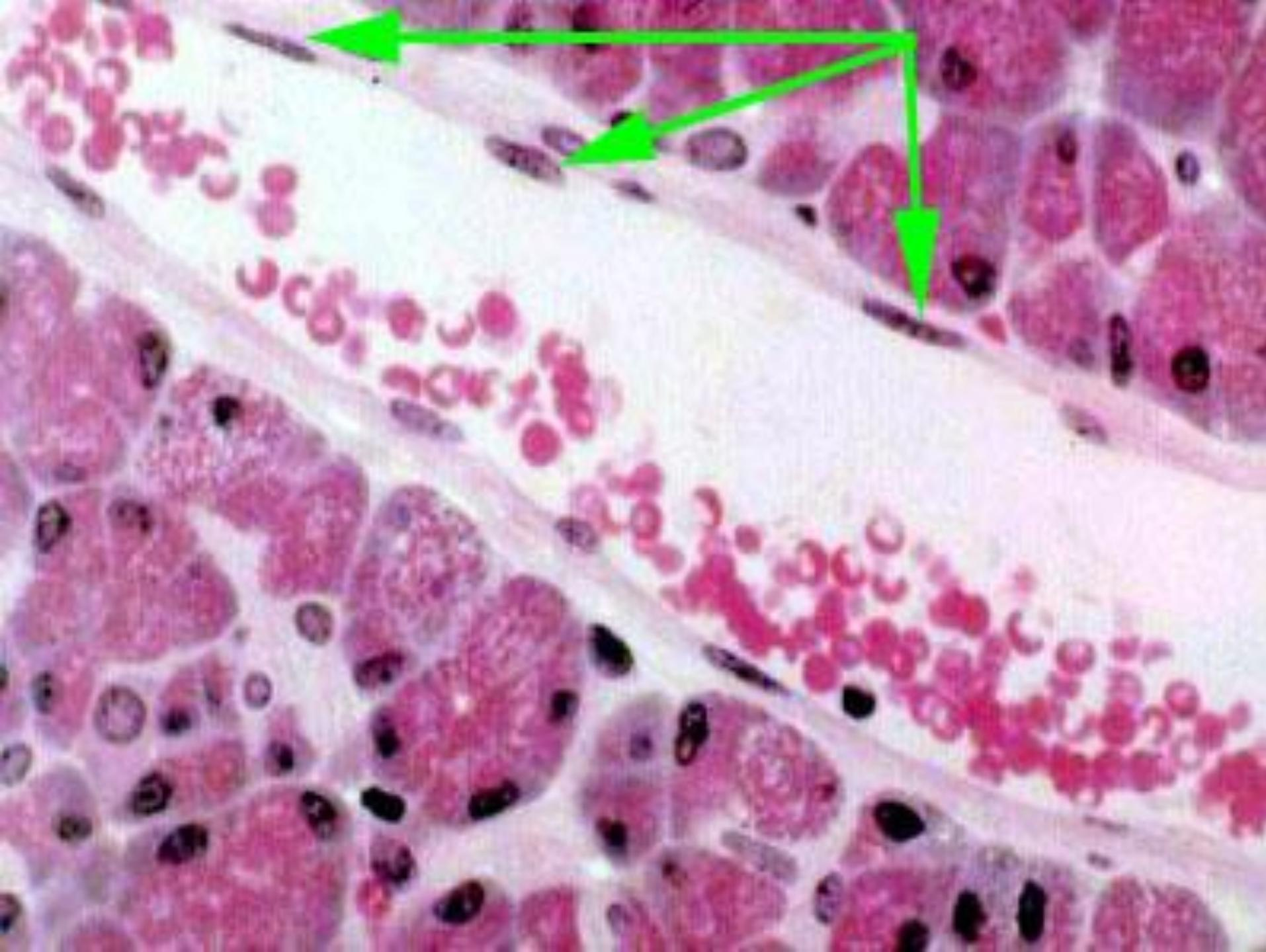

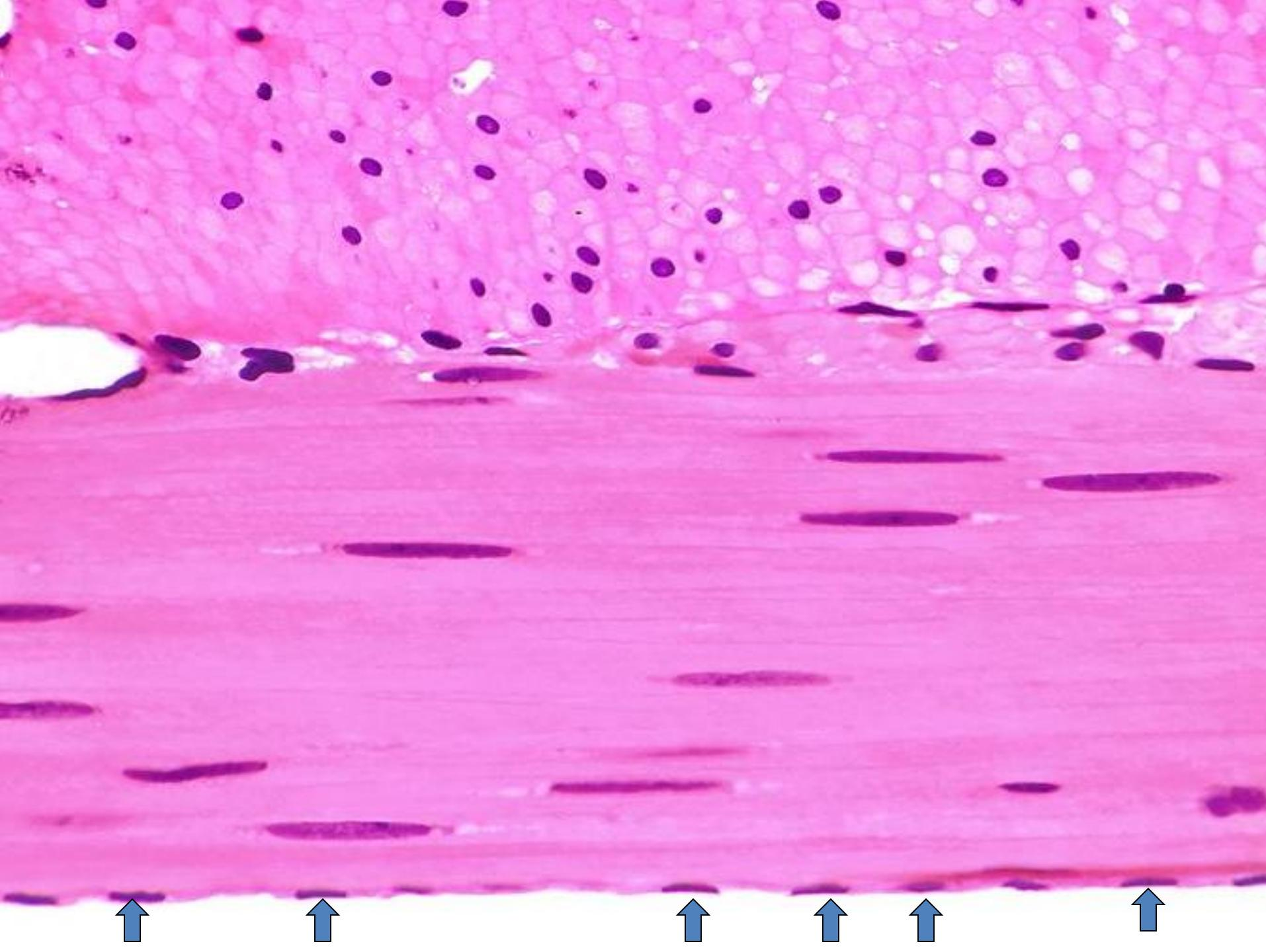

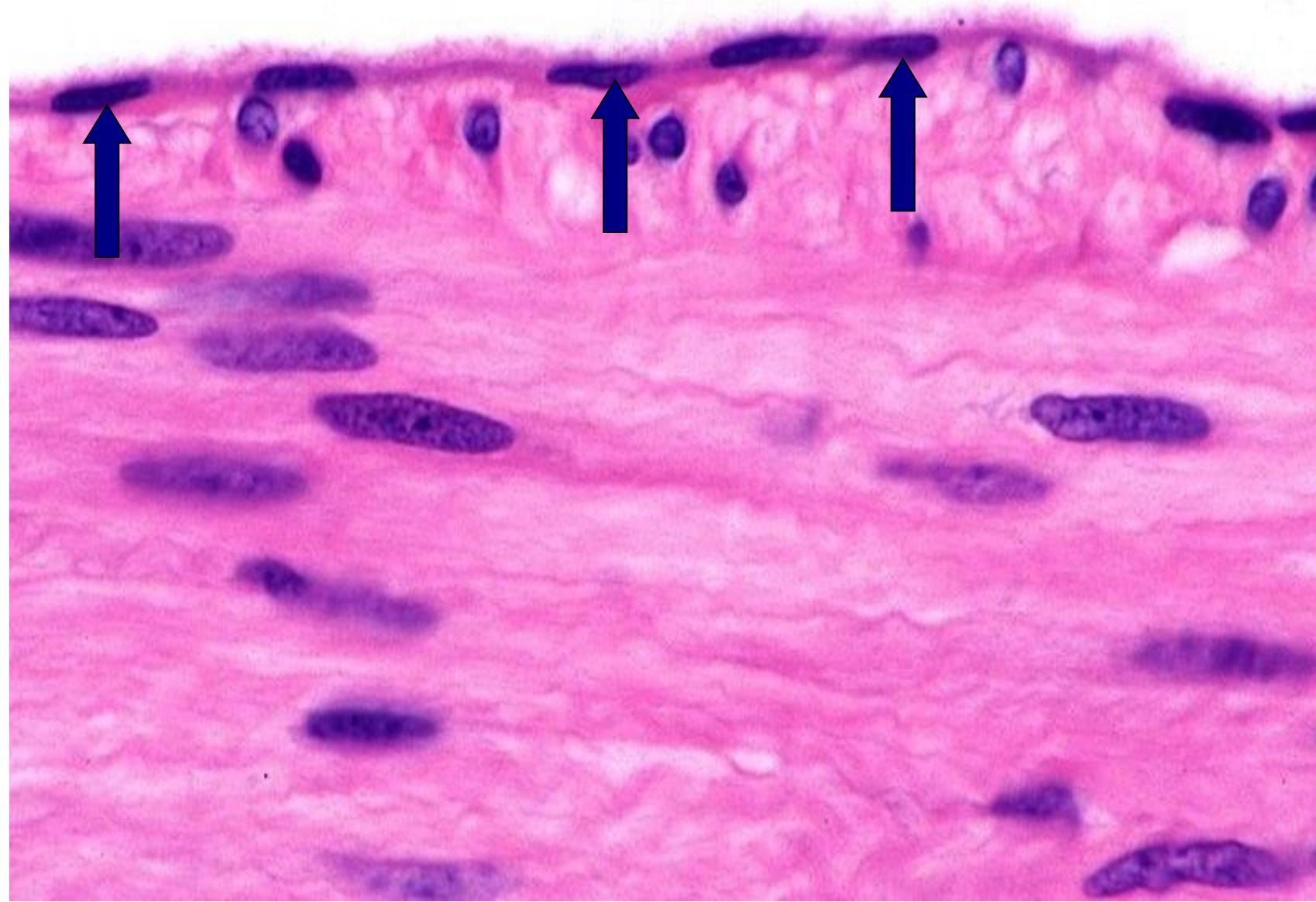

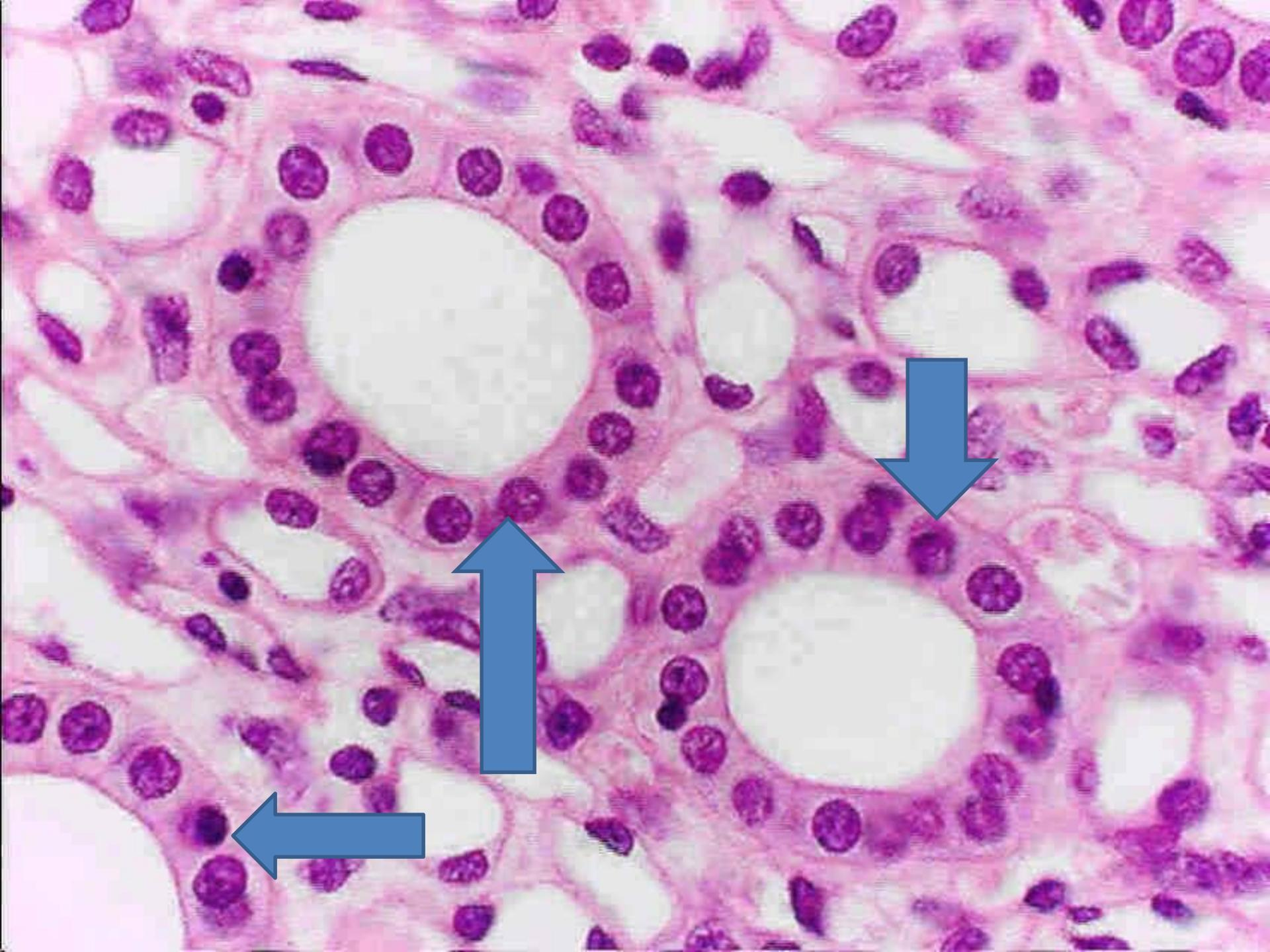

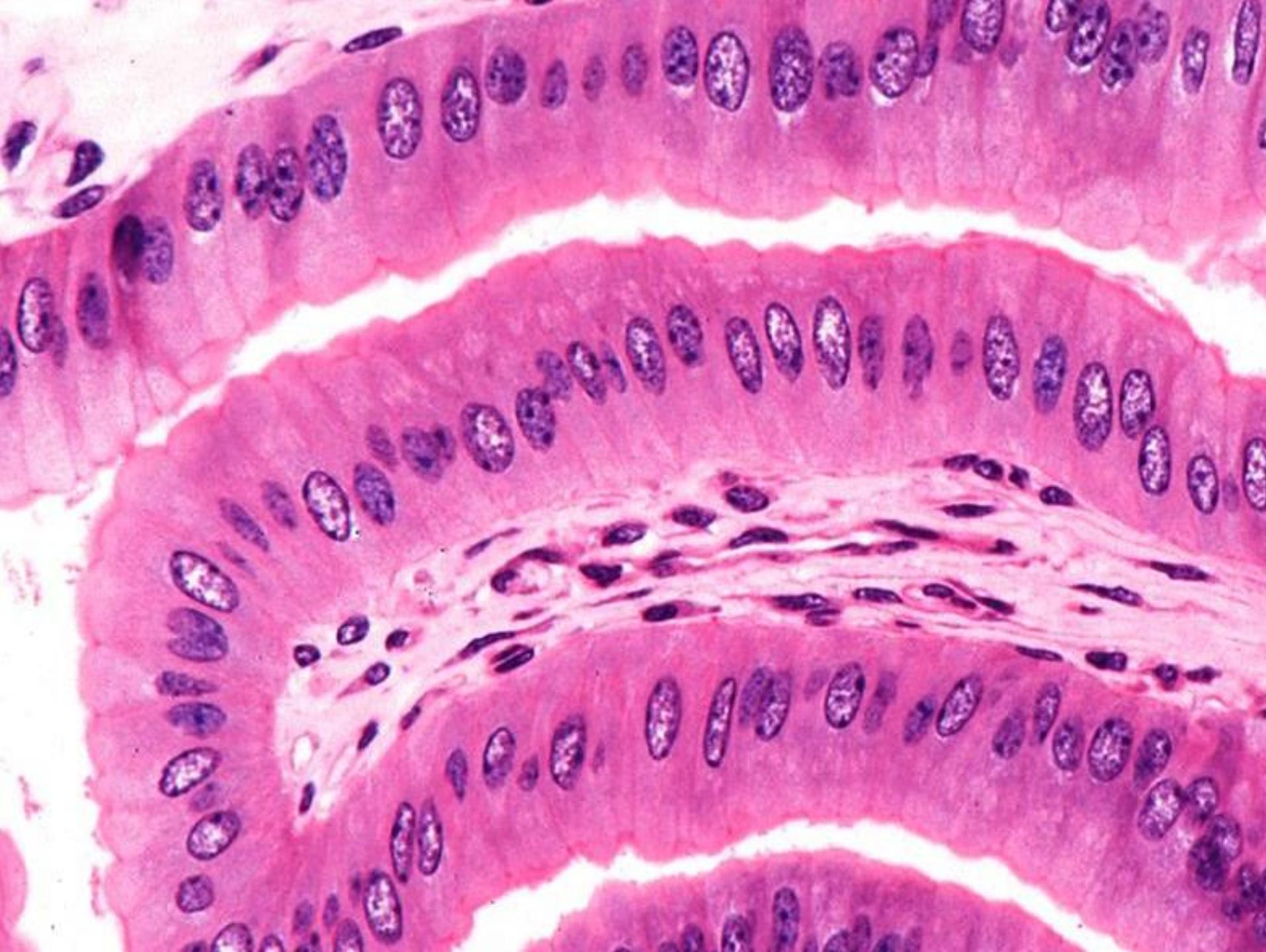

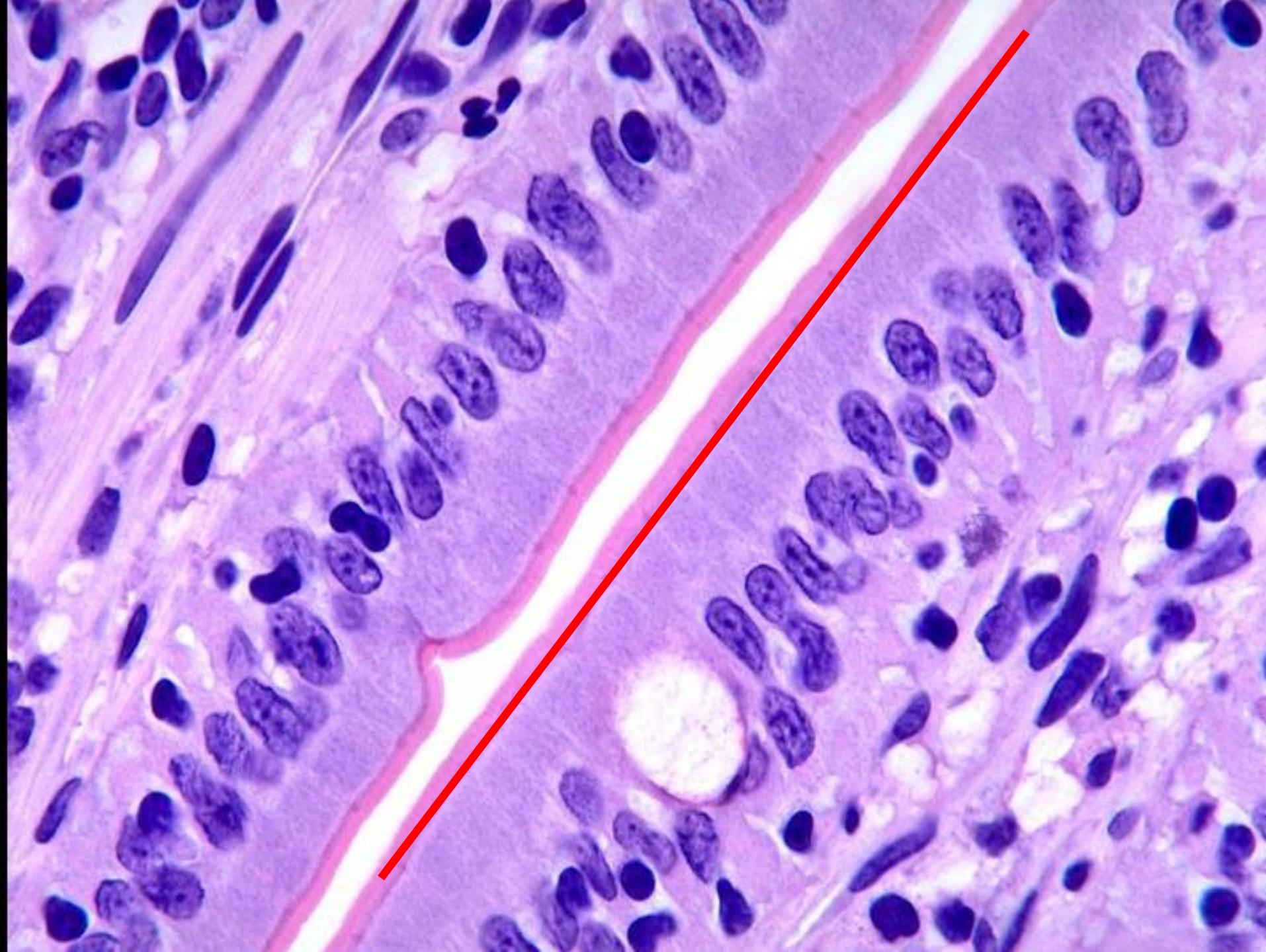

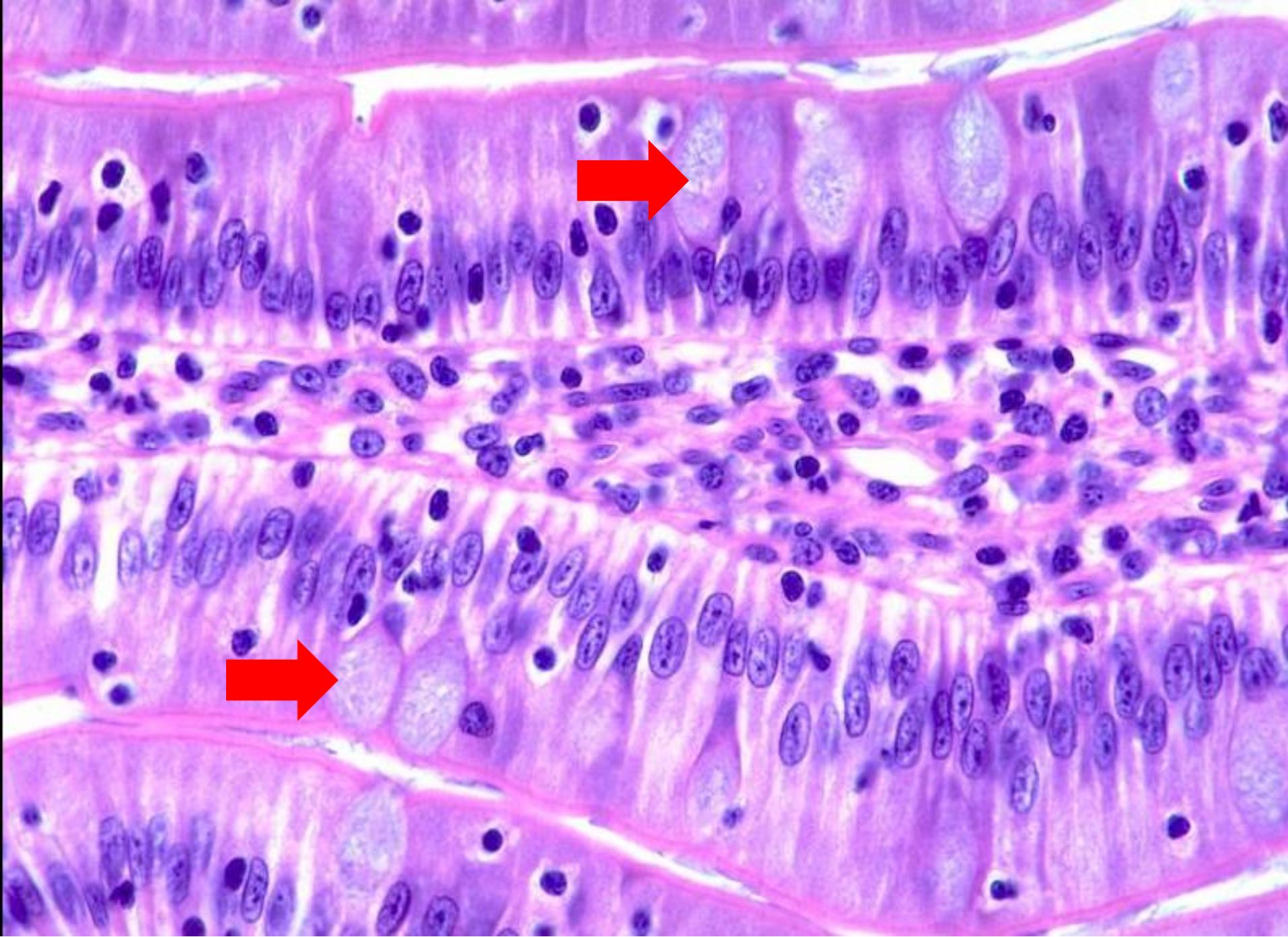

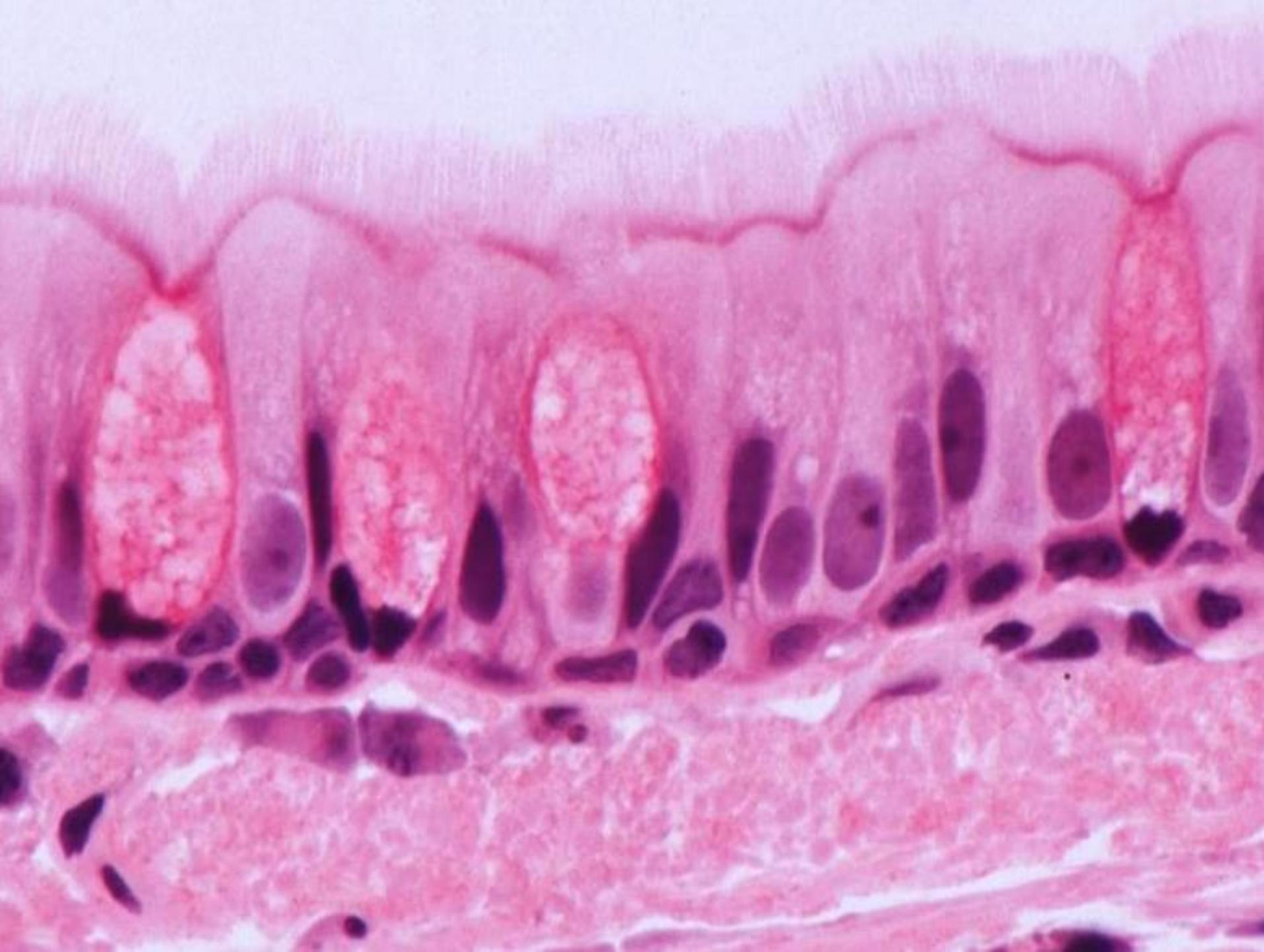

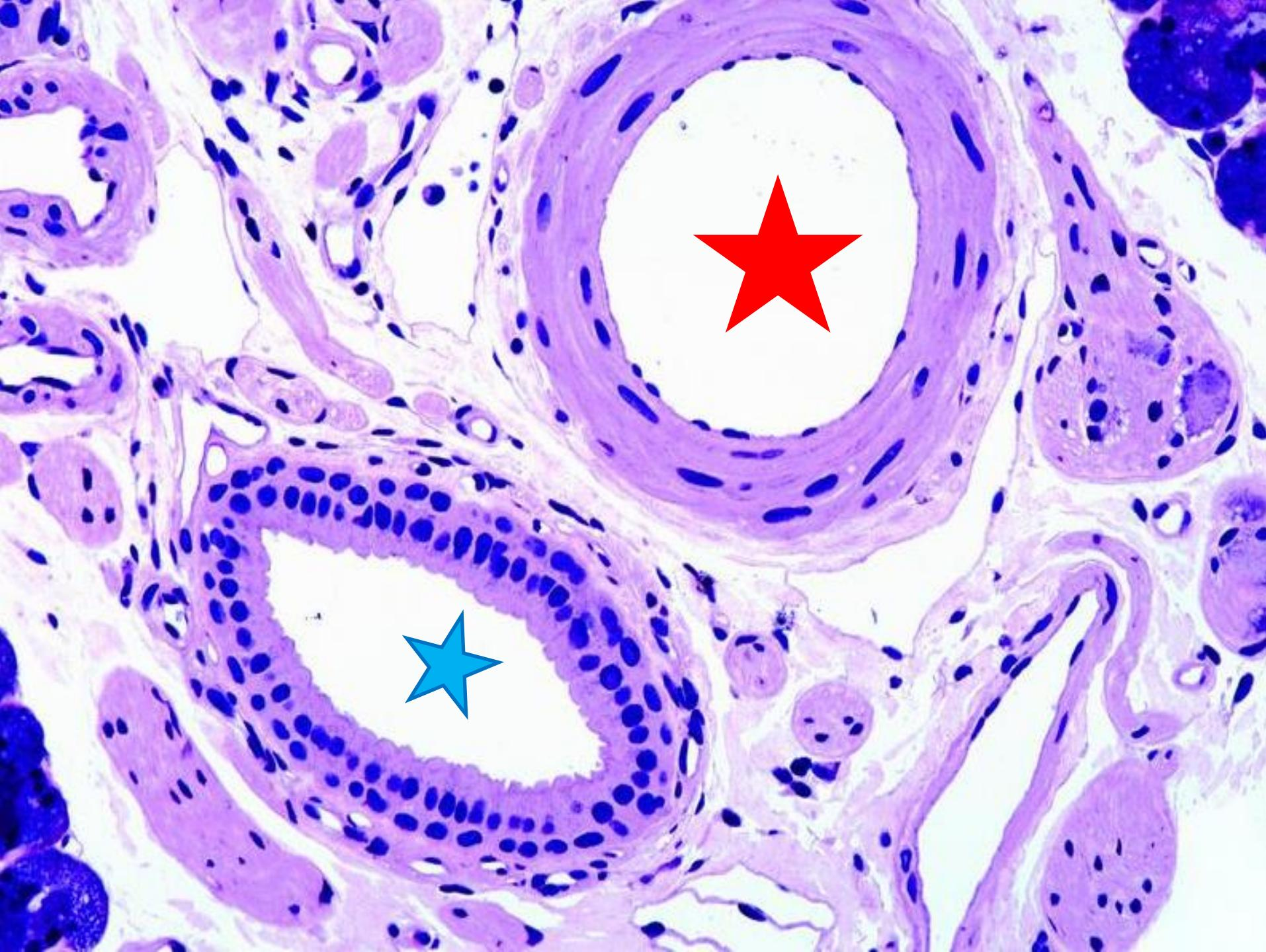

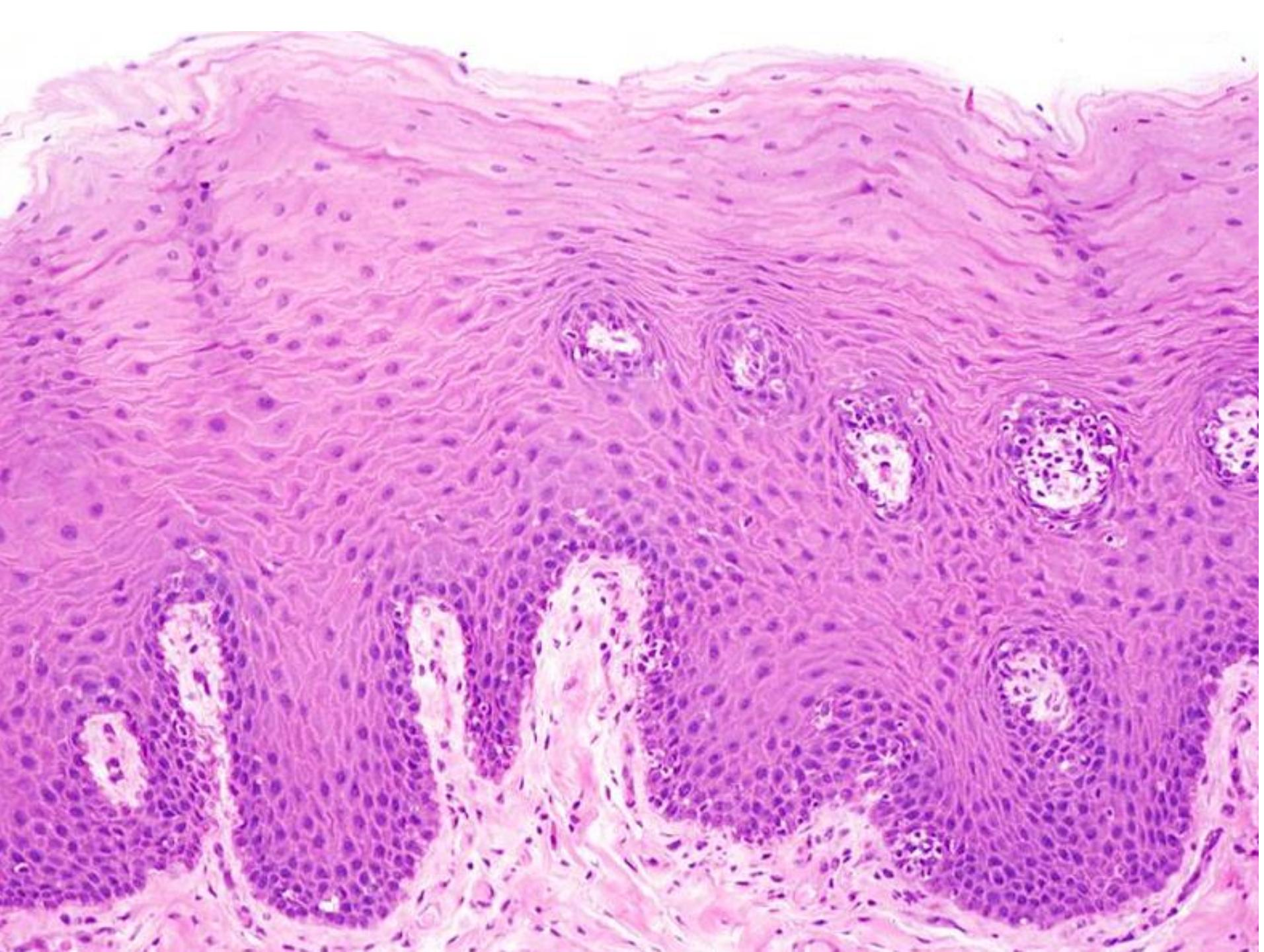

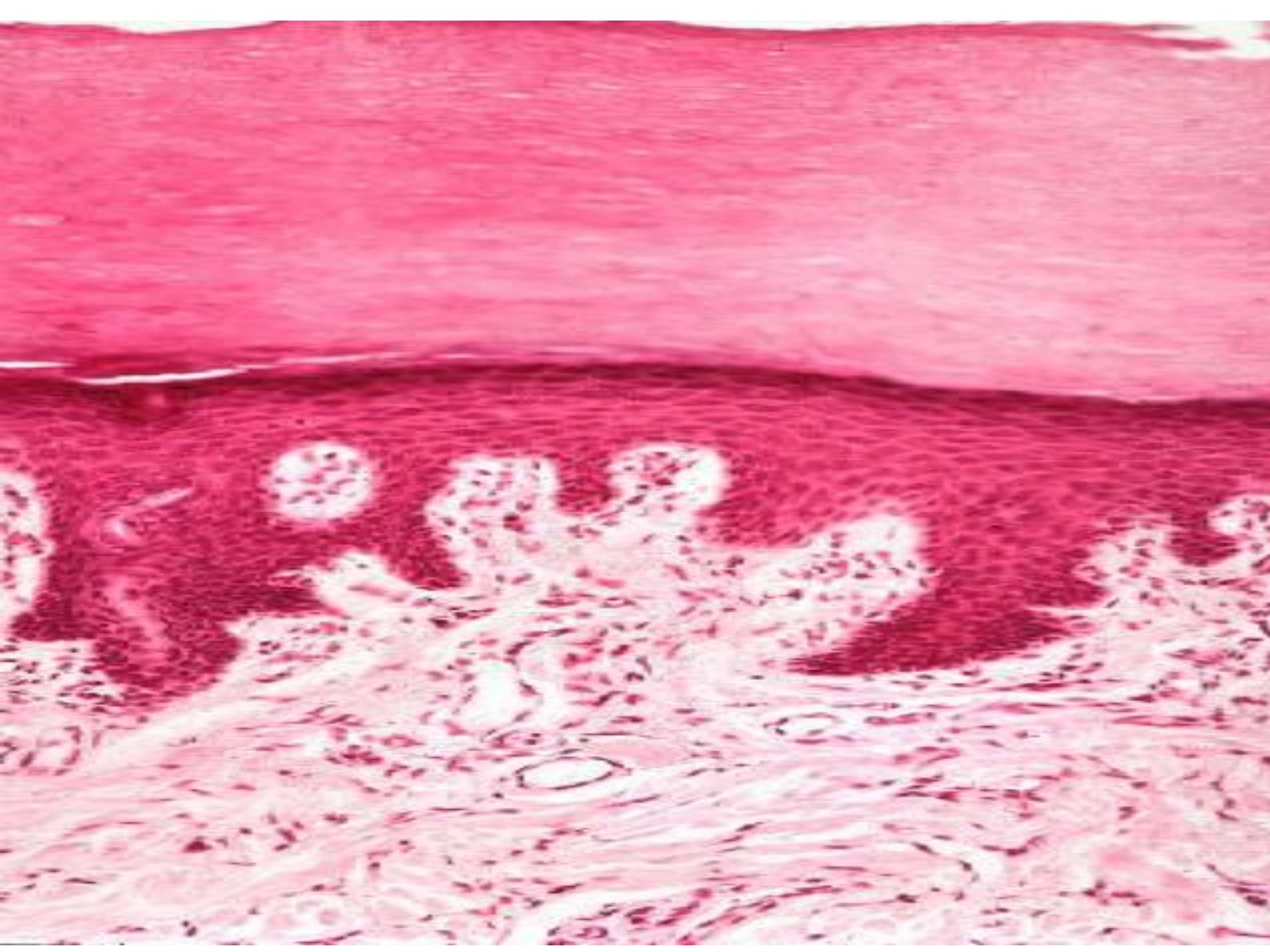

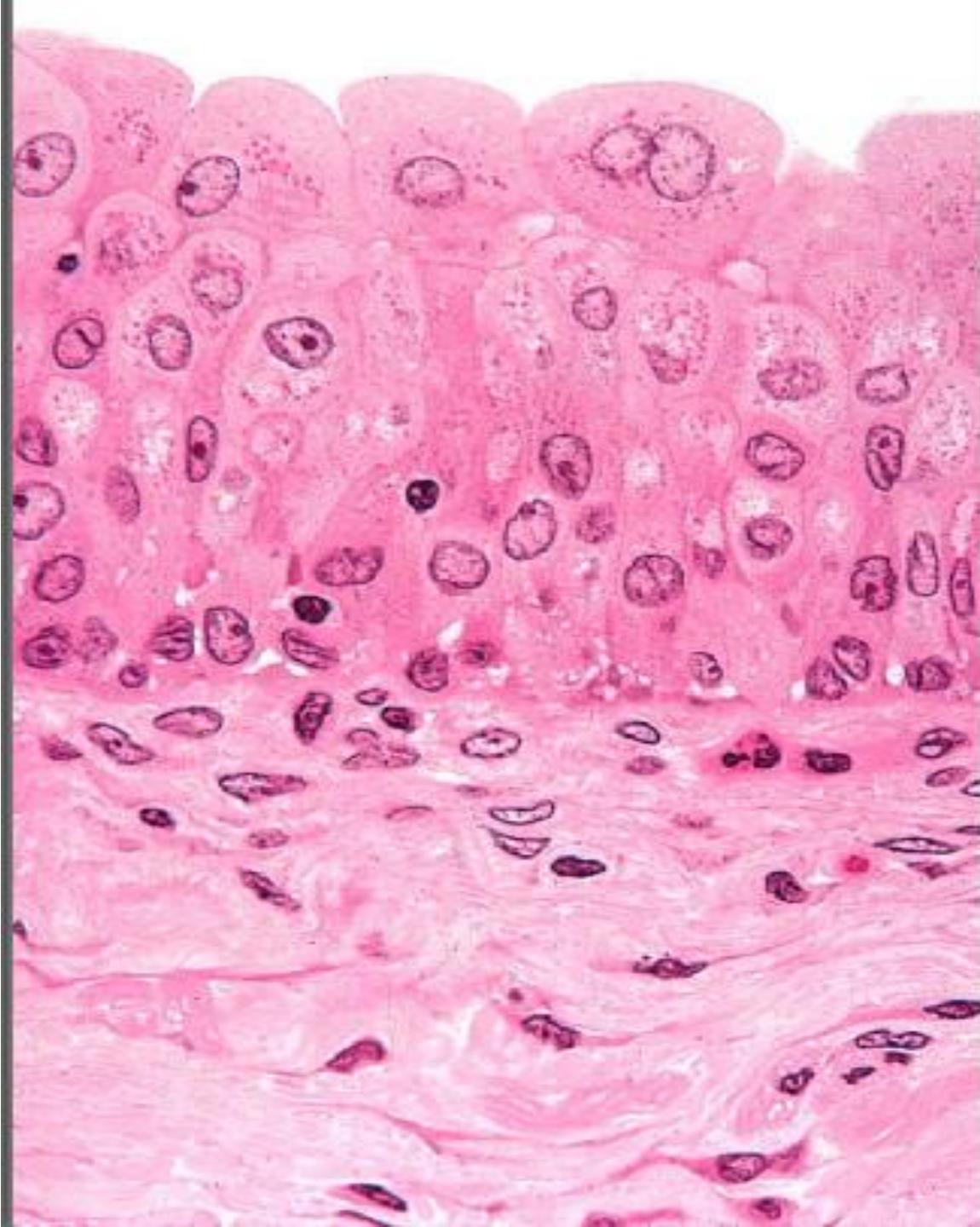

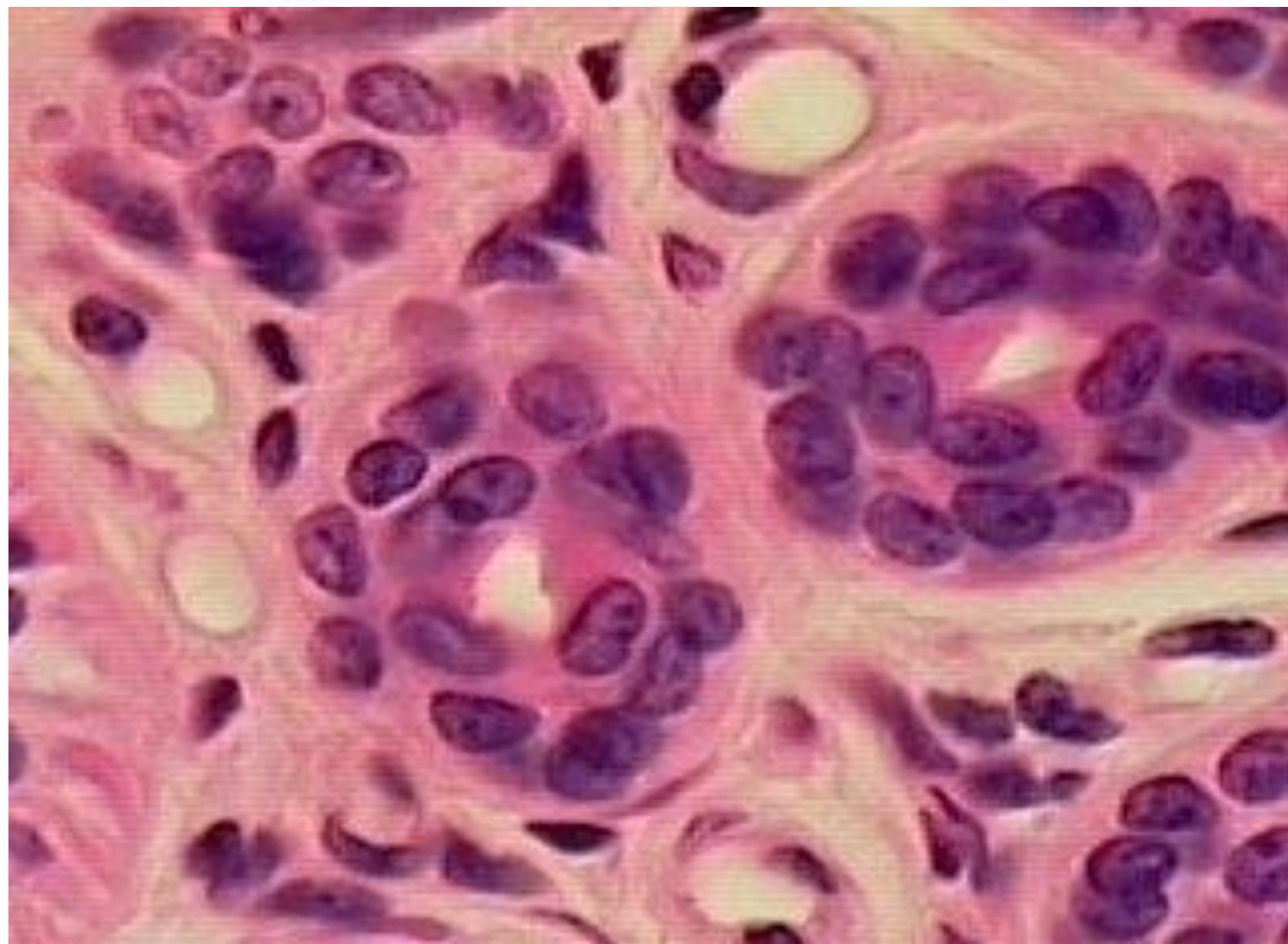

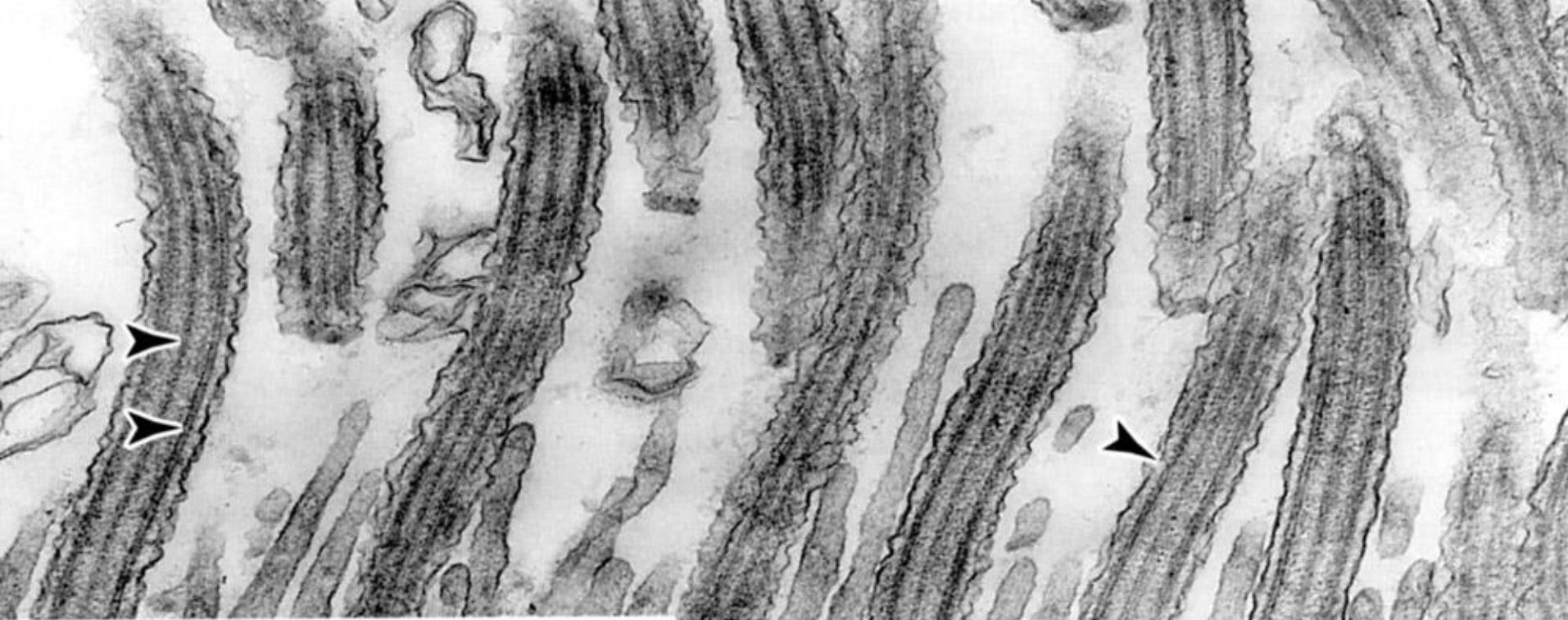

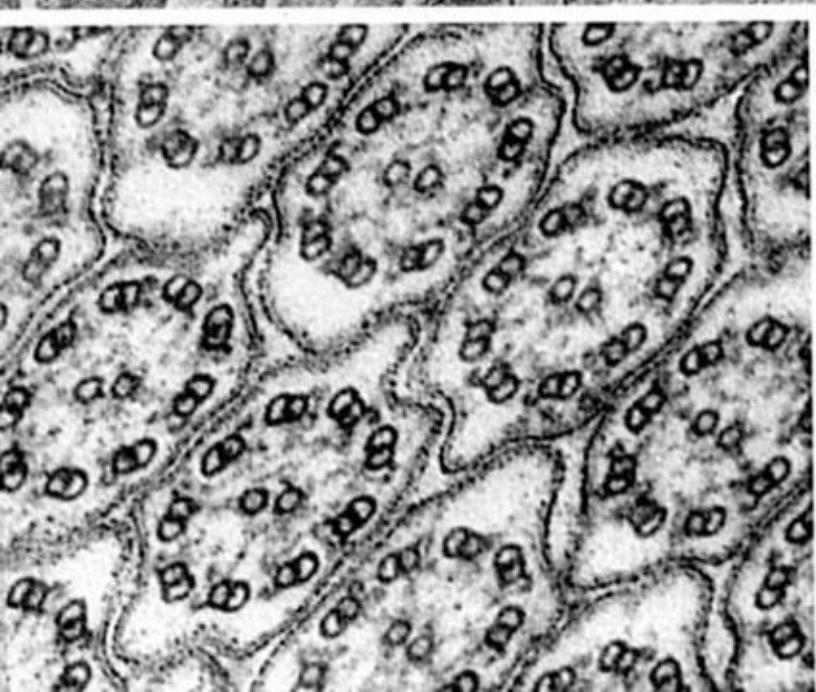

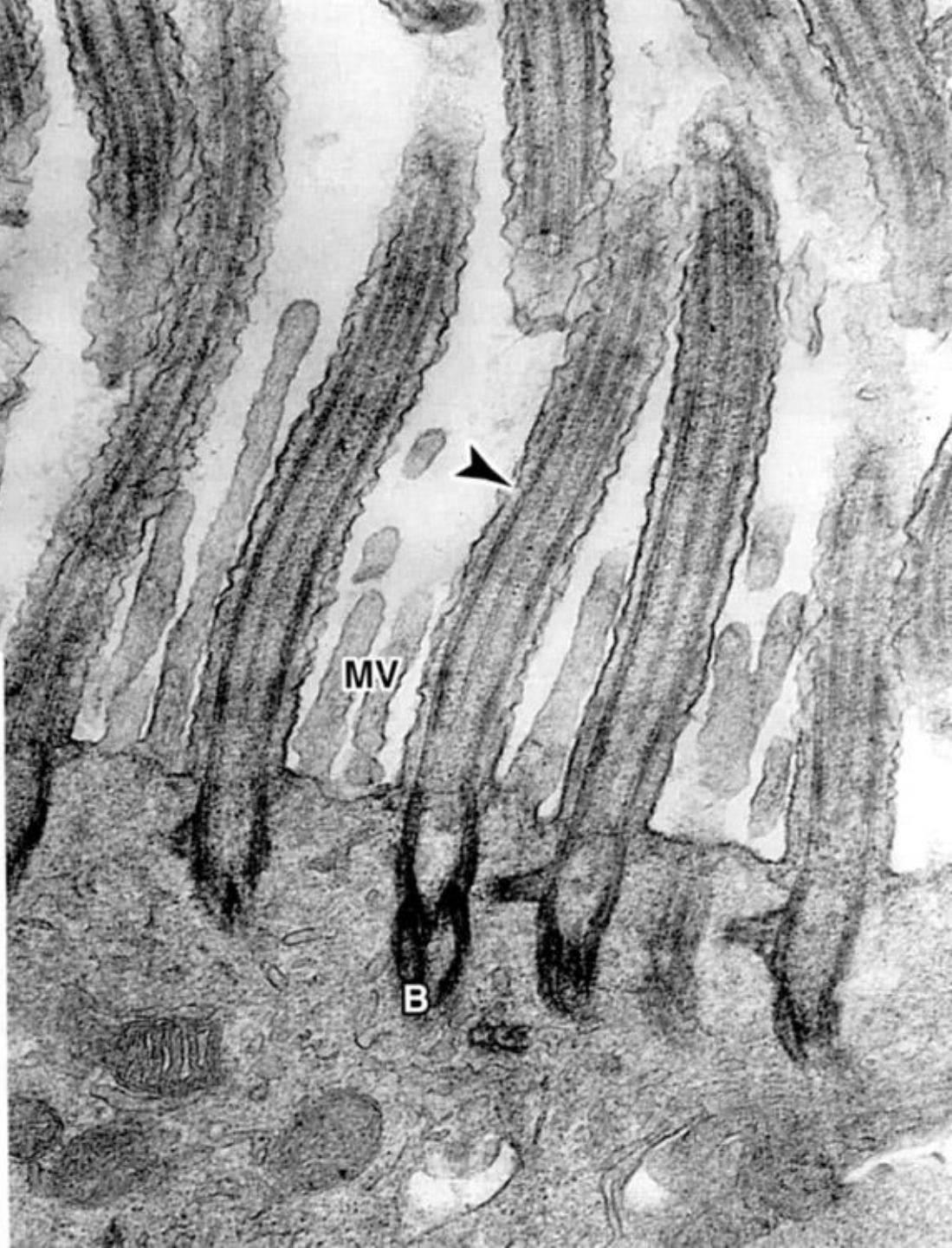

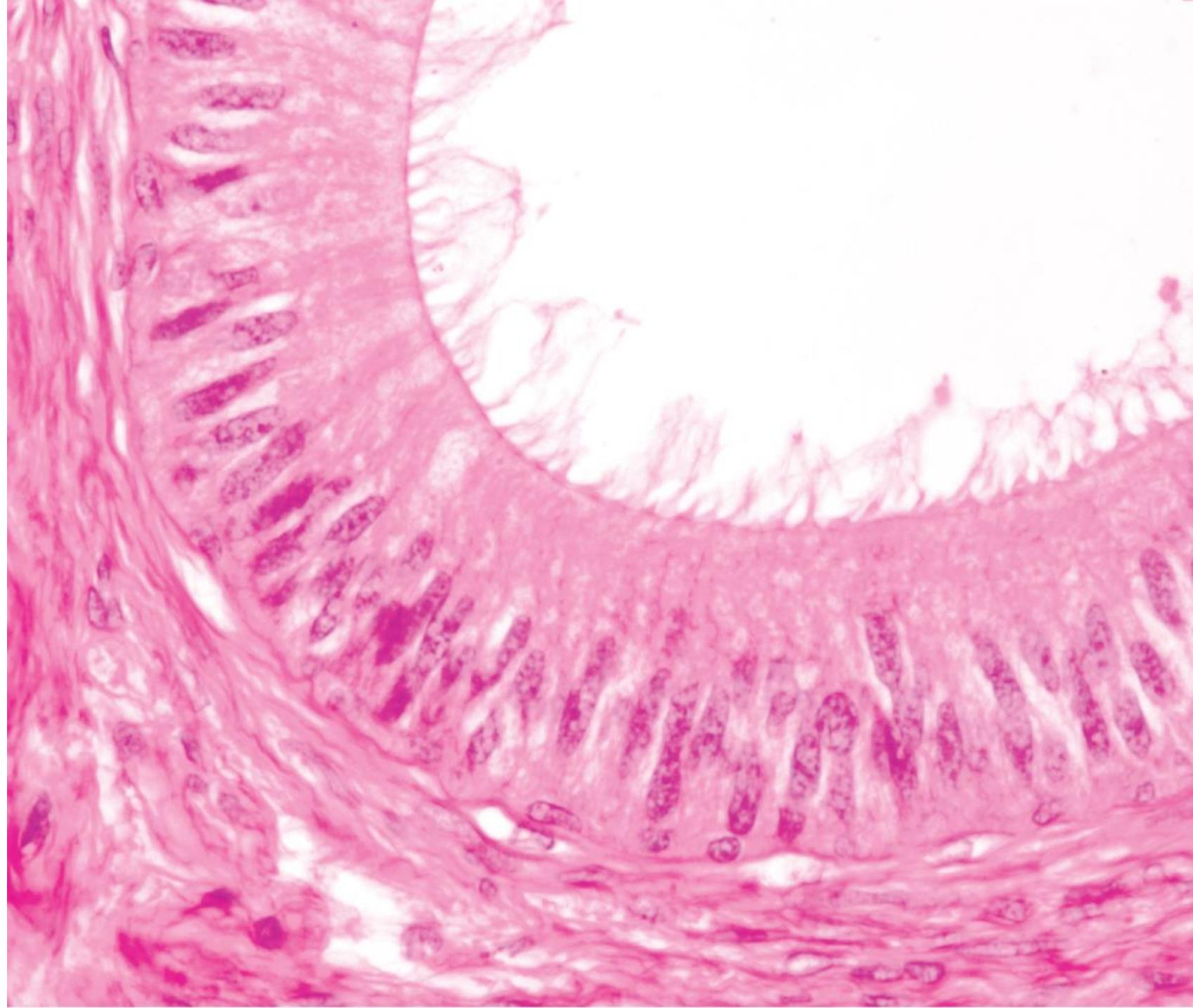

Glands

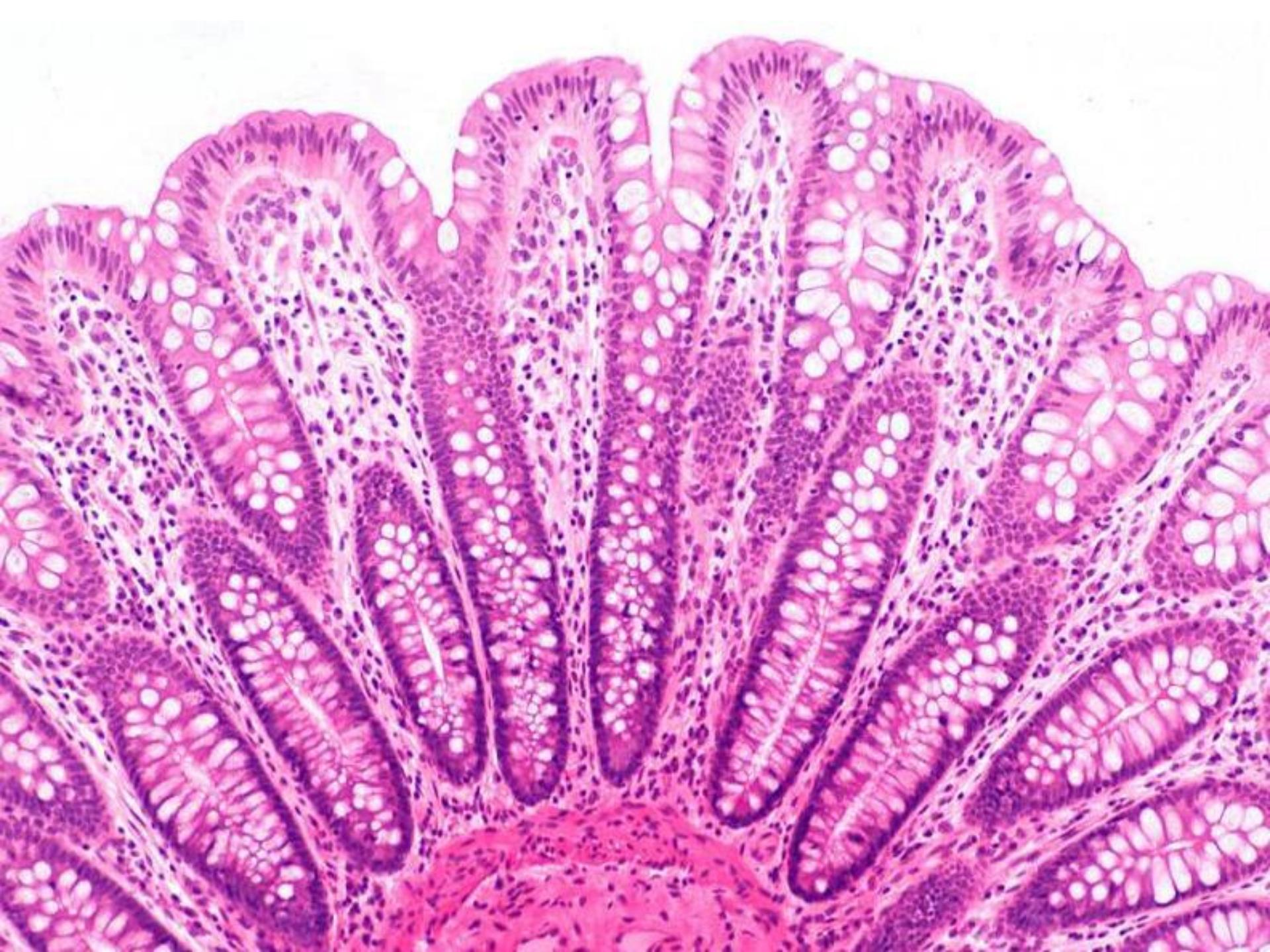

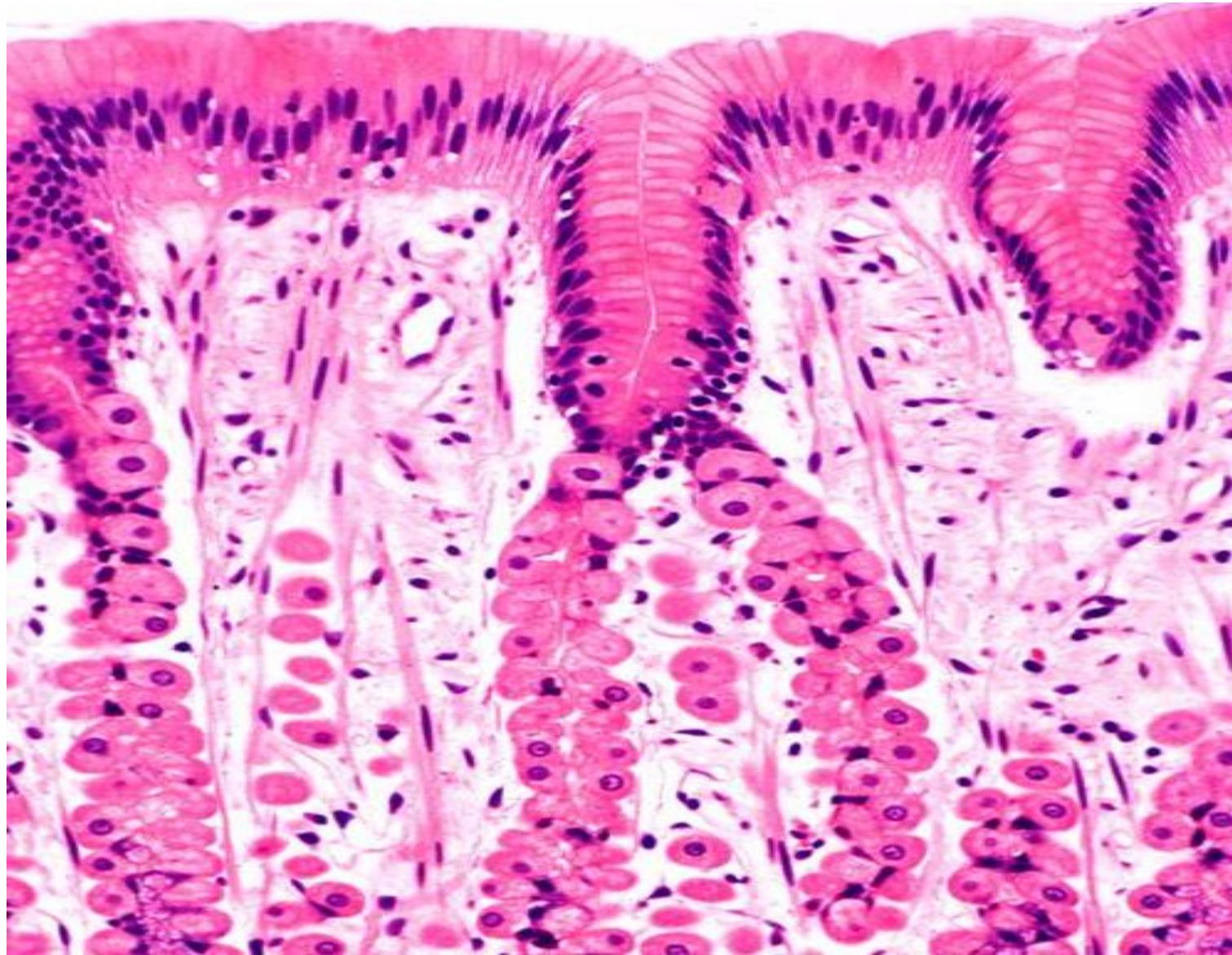

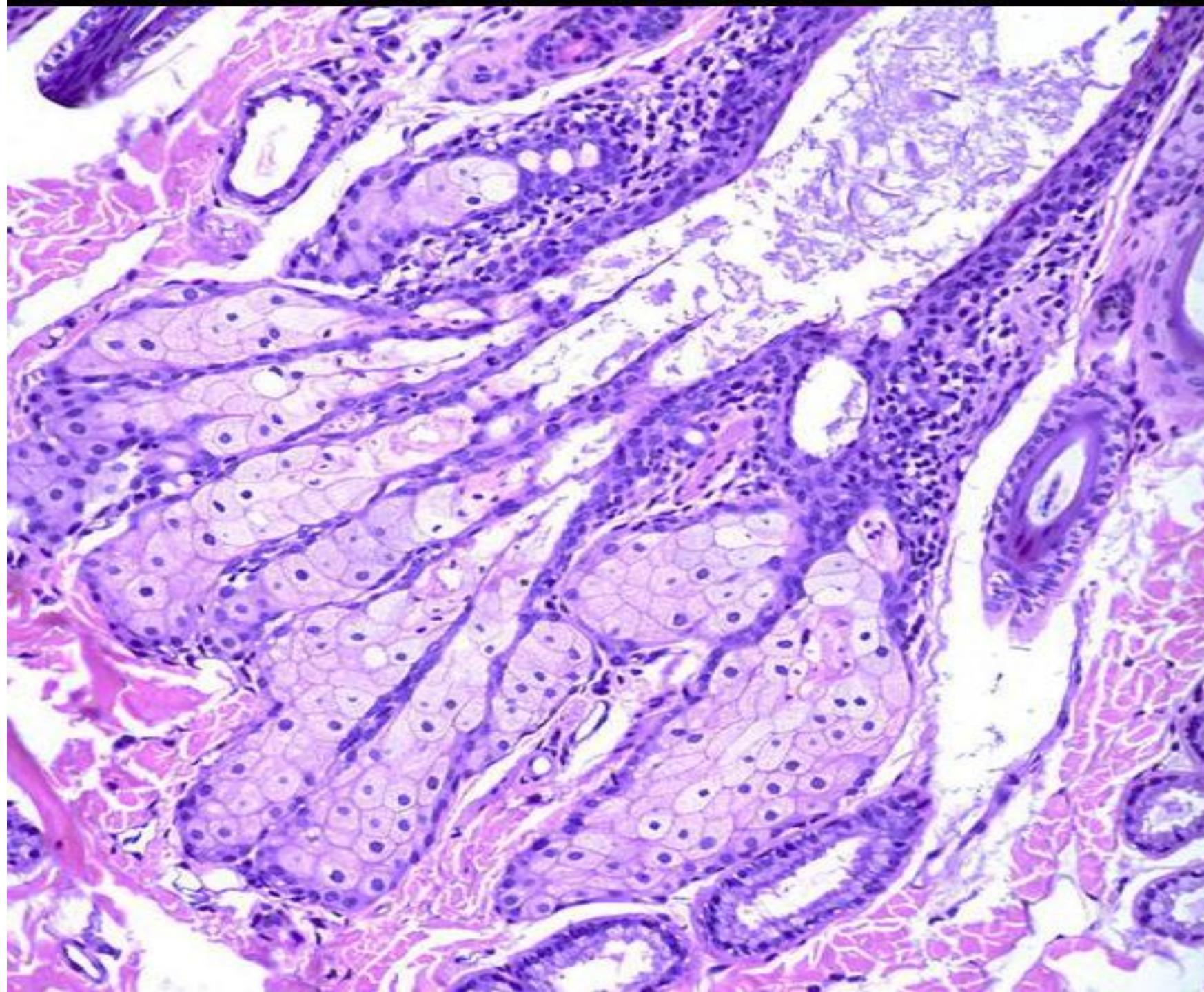

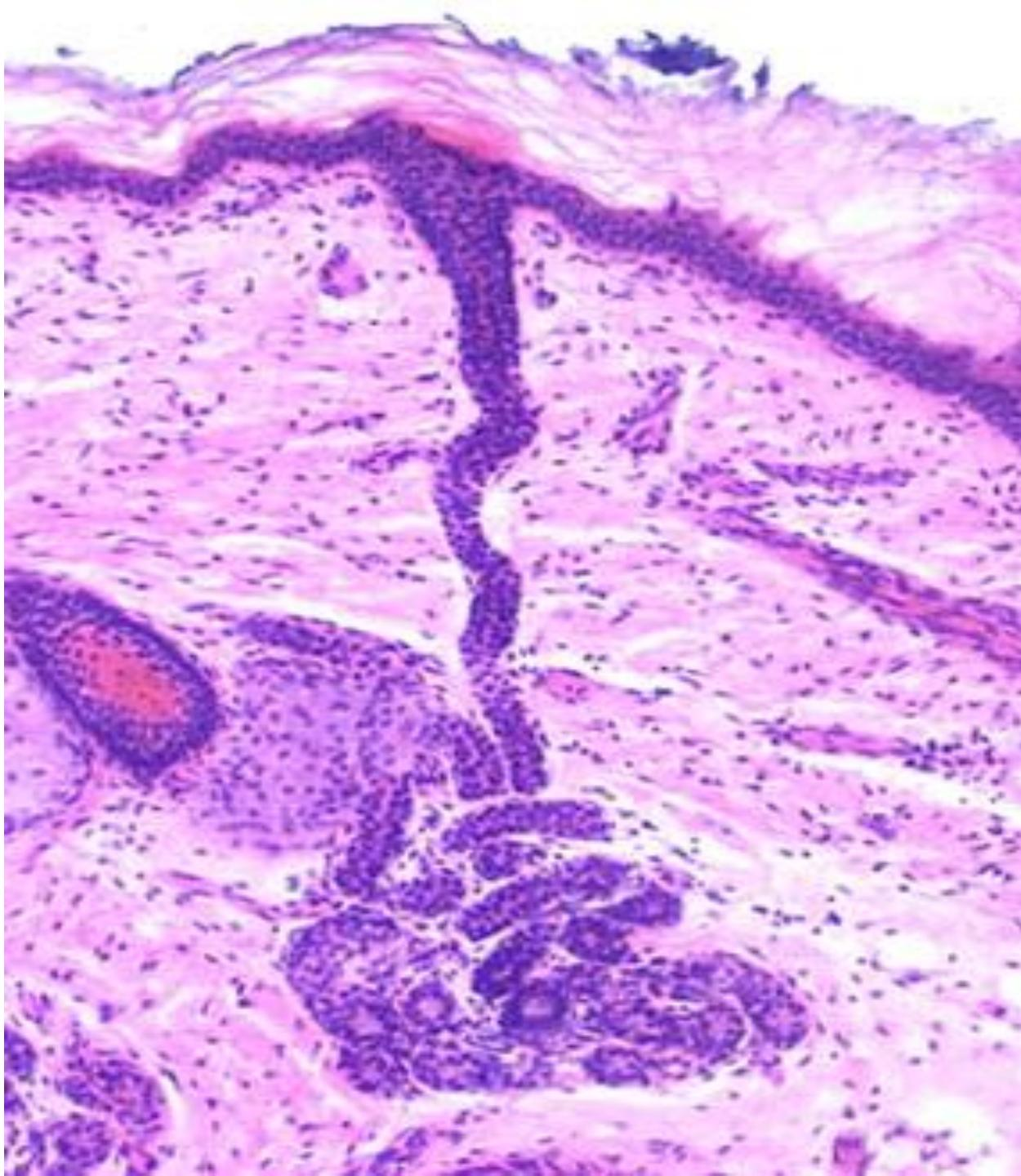

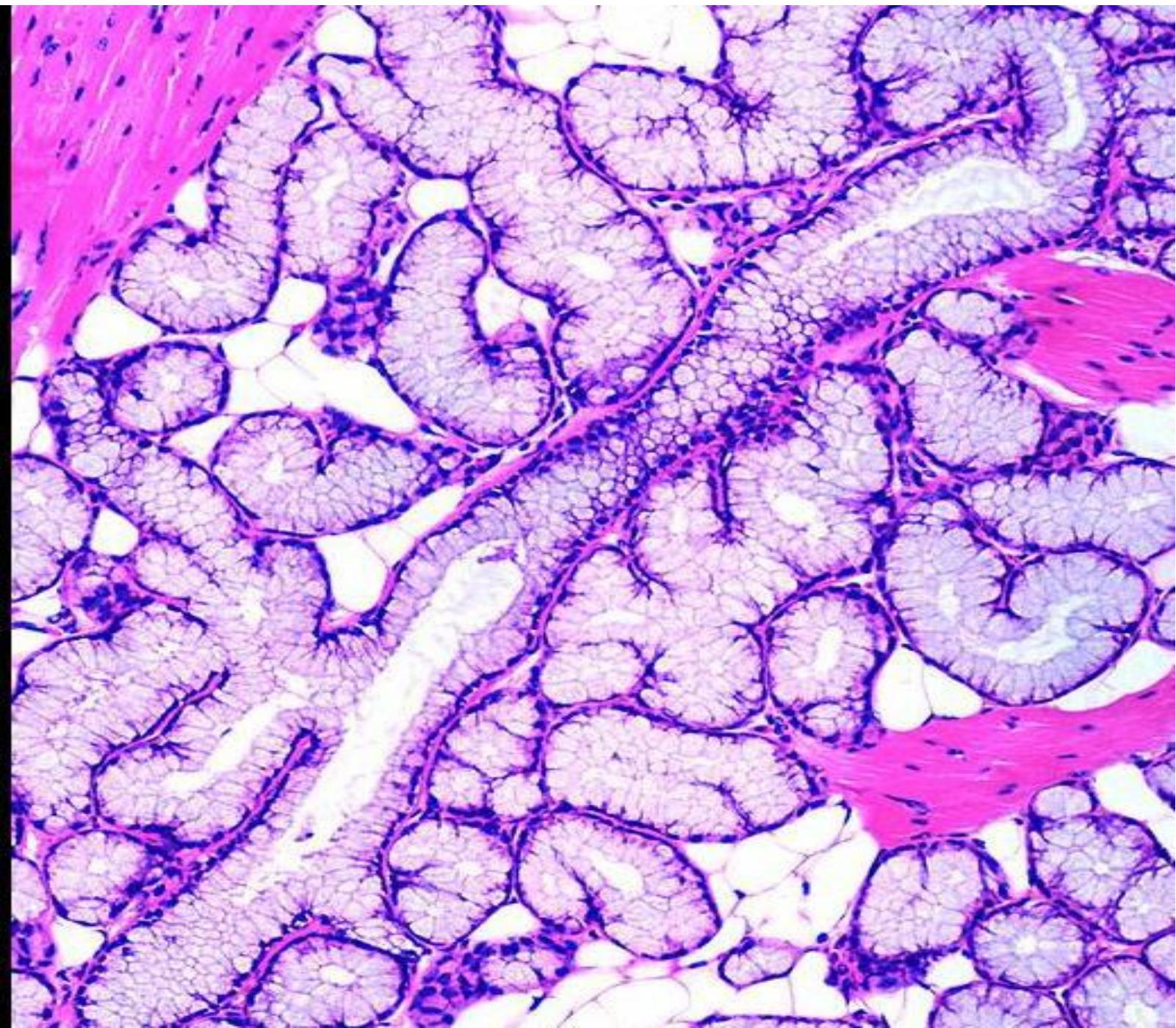

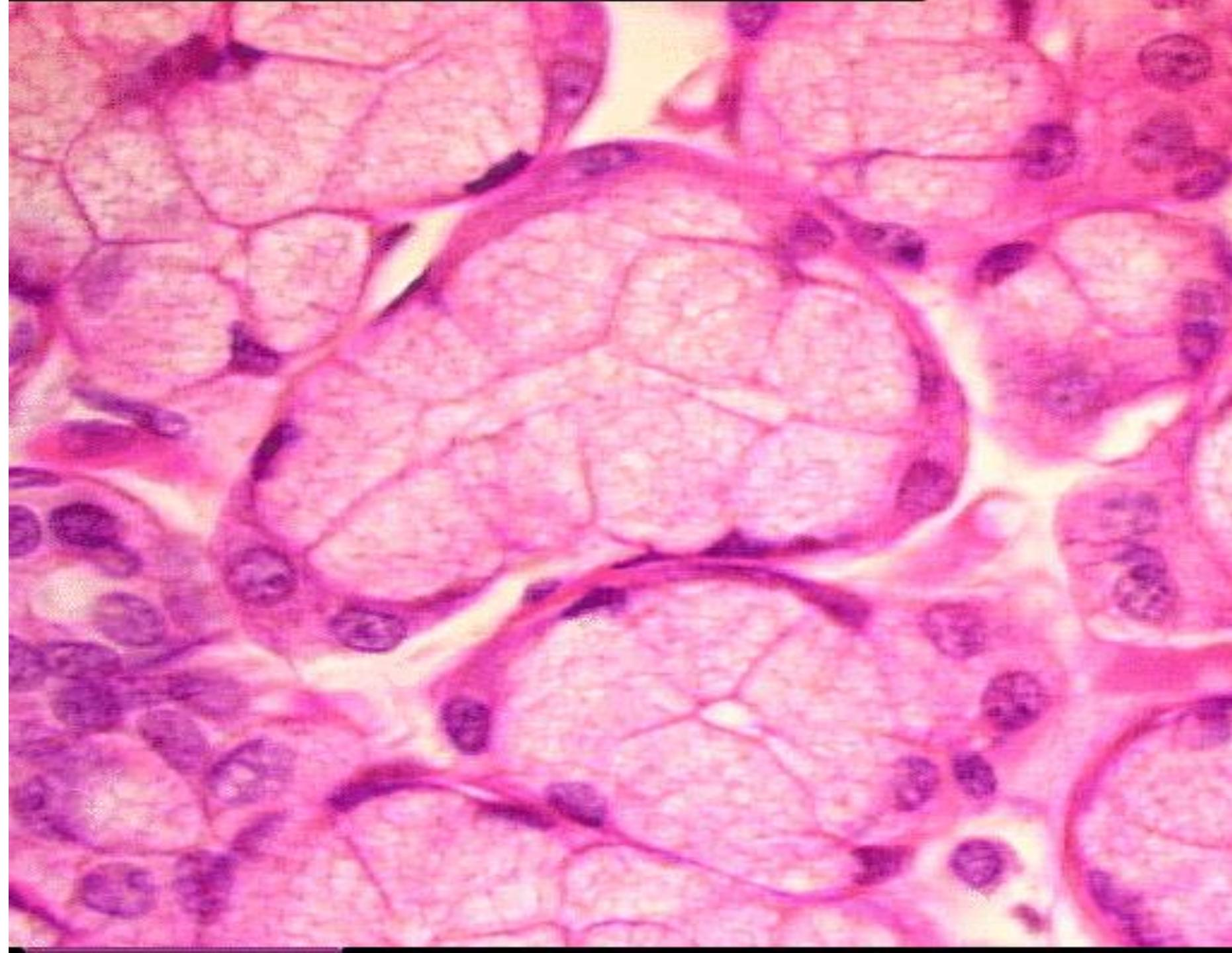

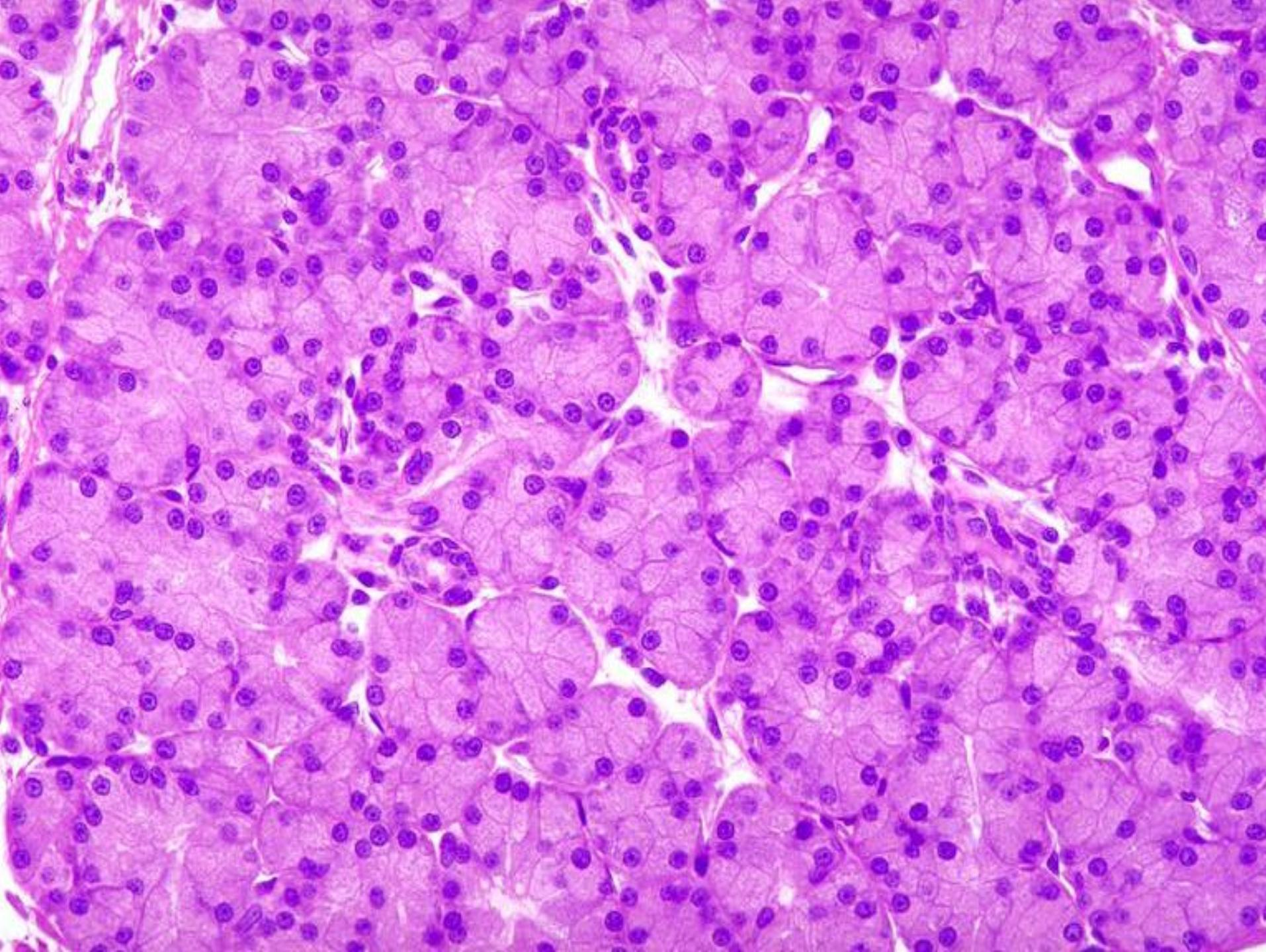

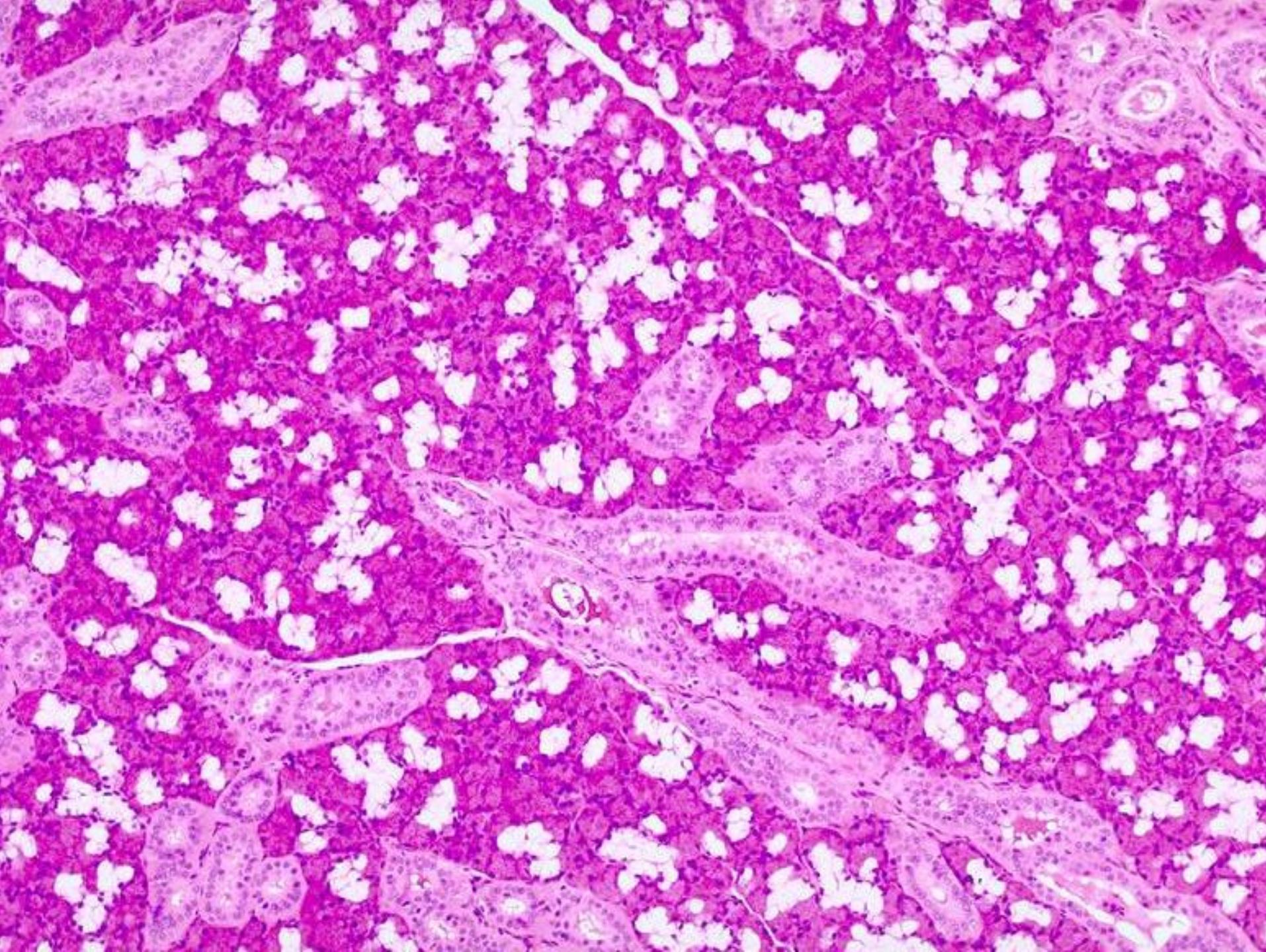

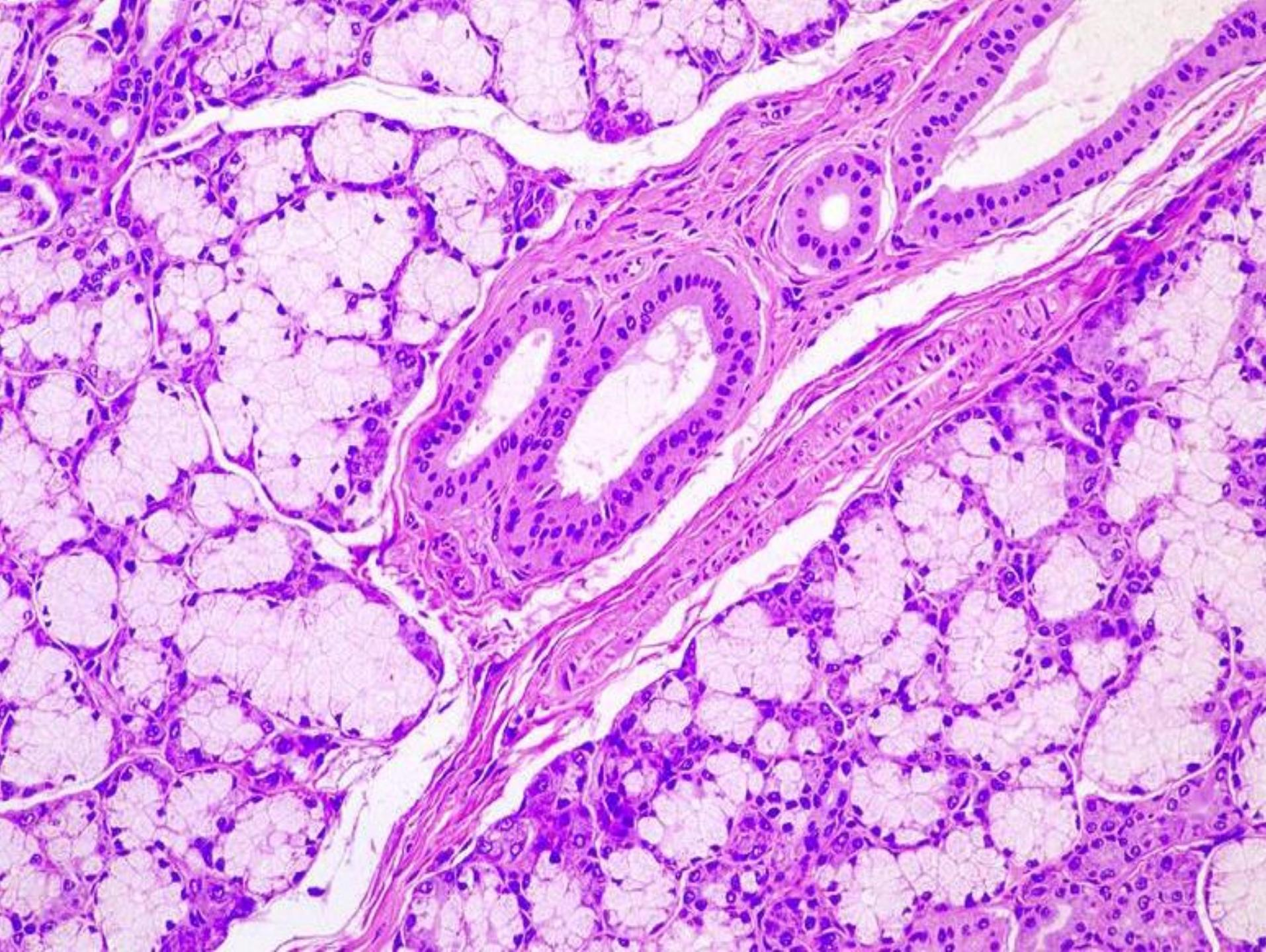

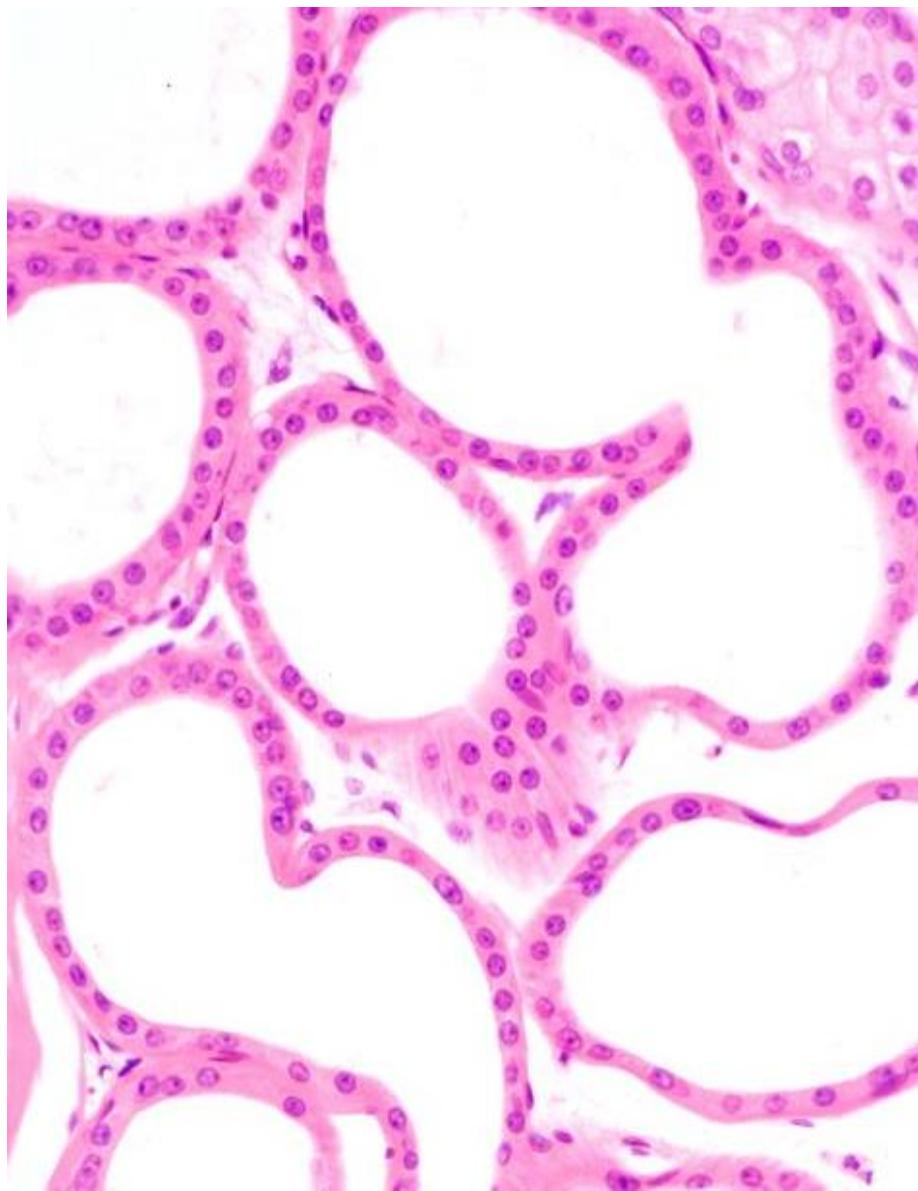

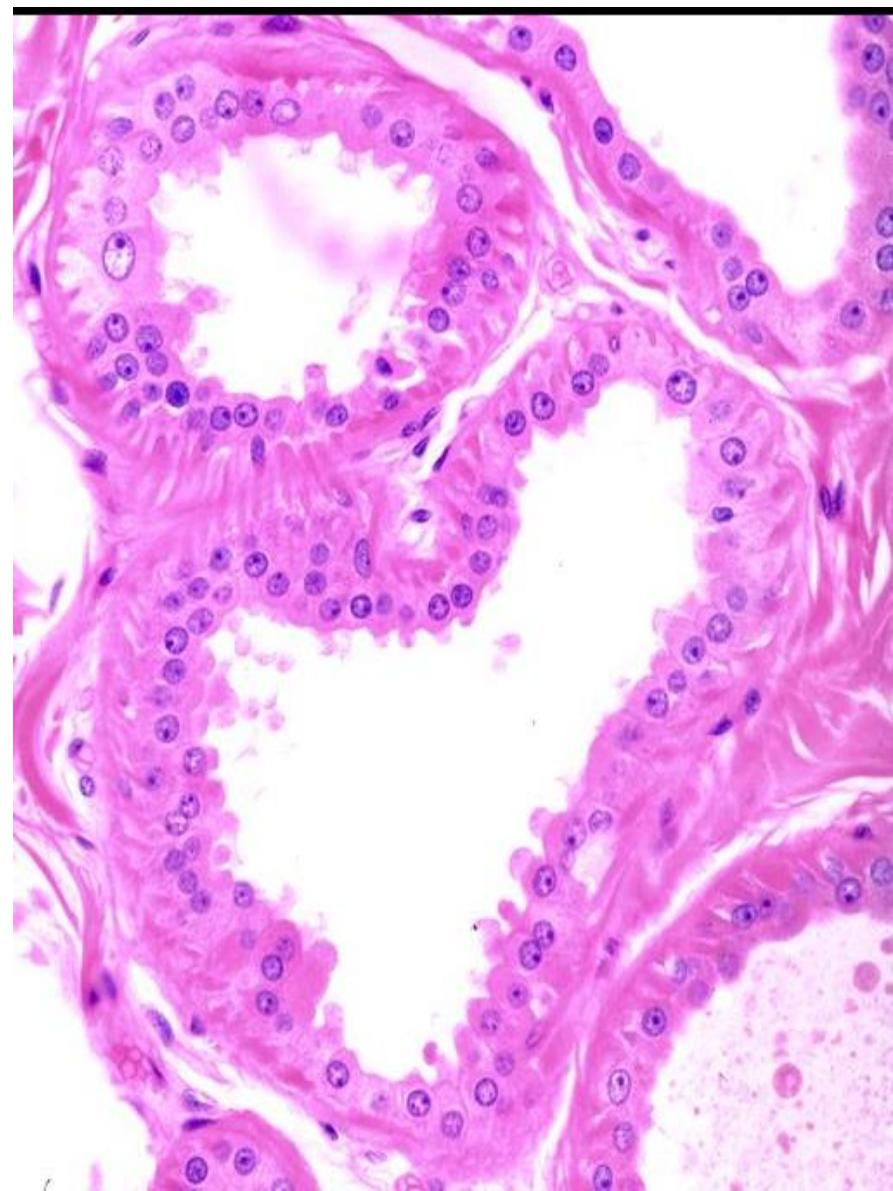

Connective tissue

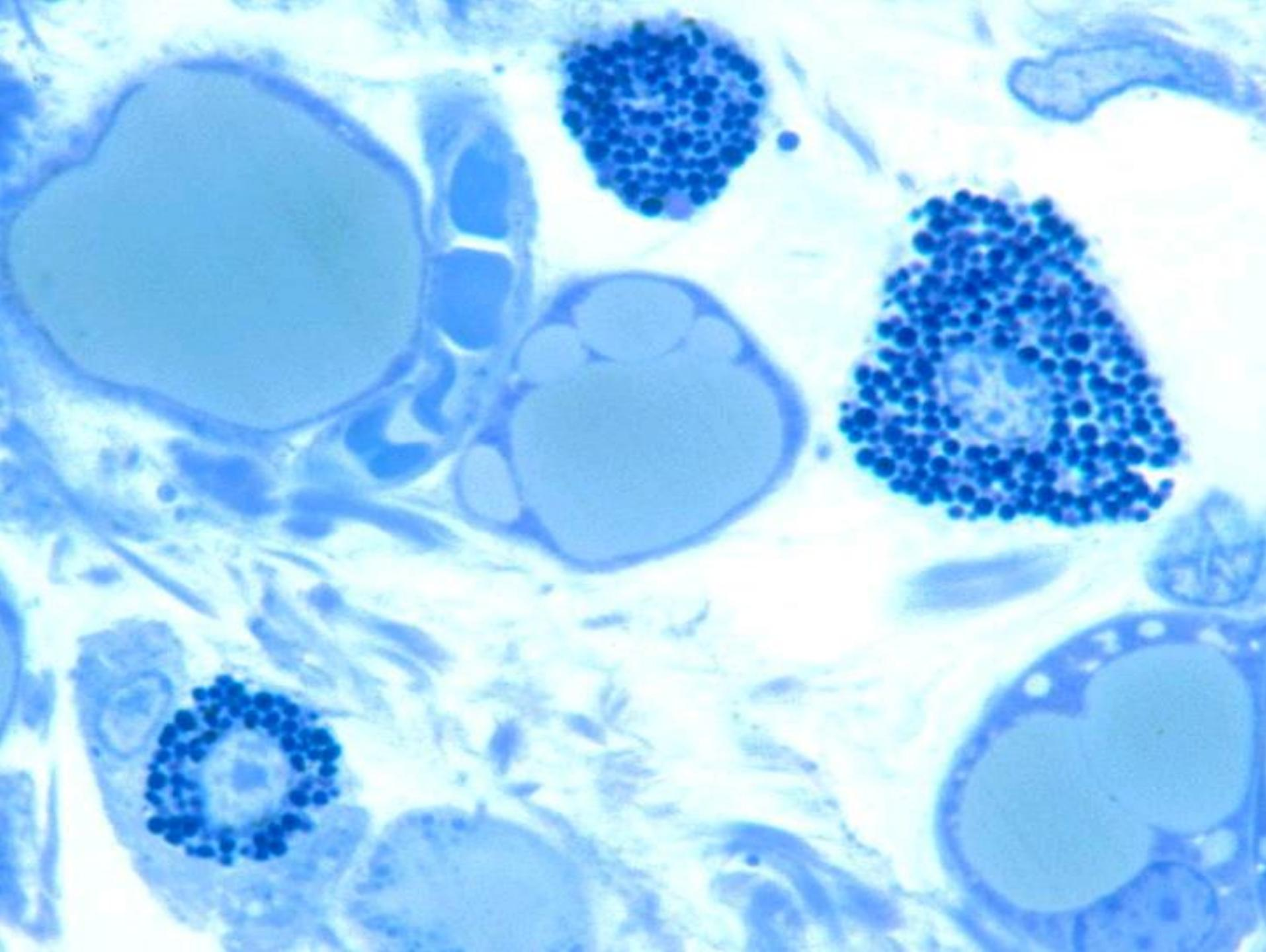

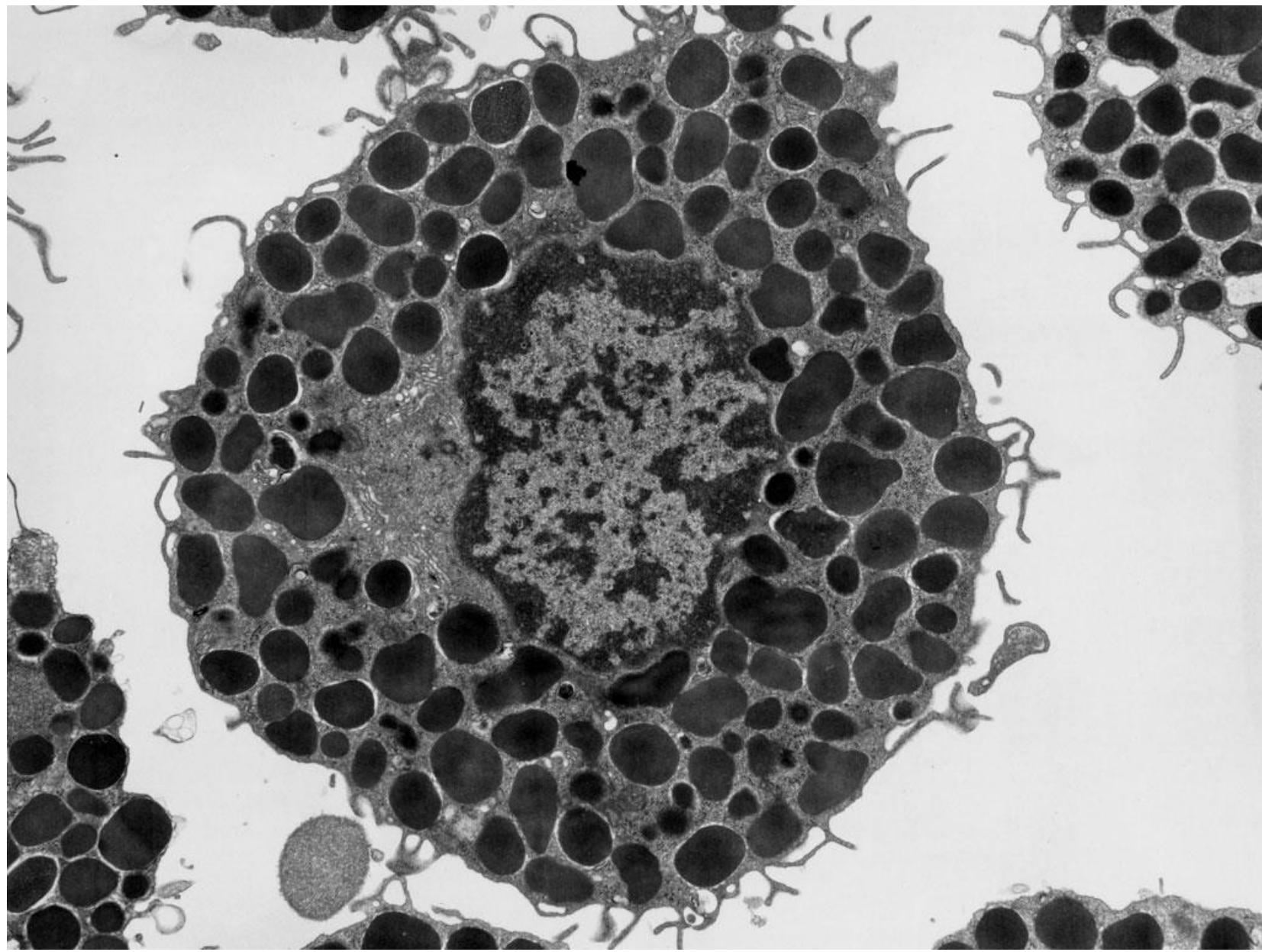

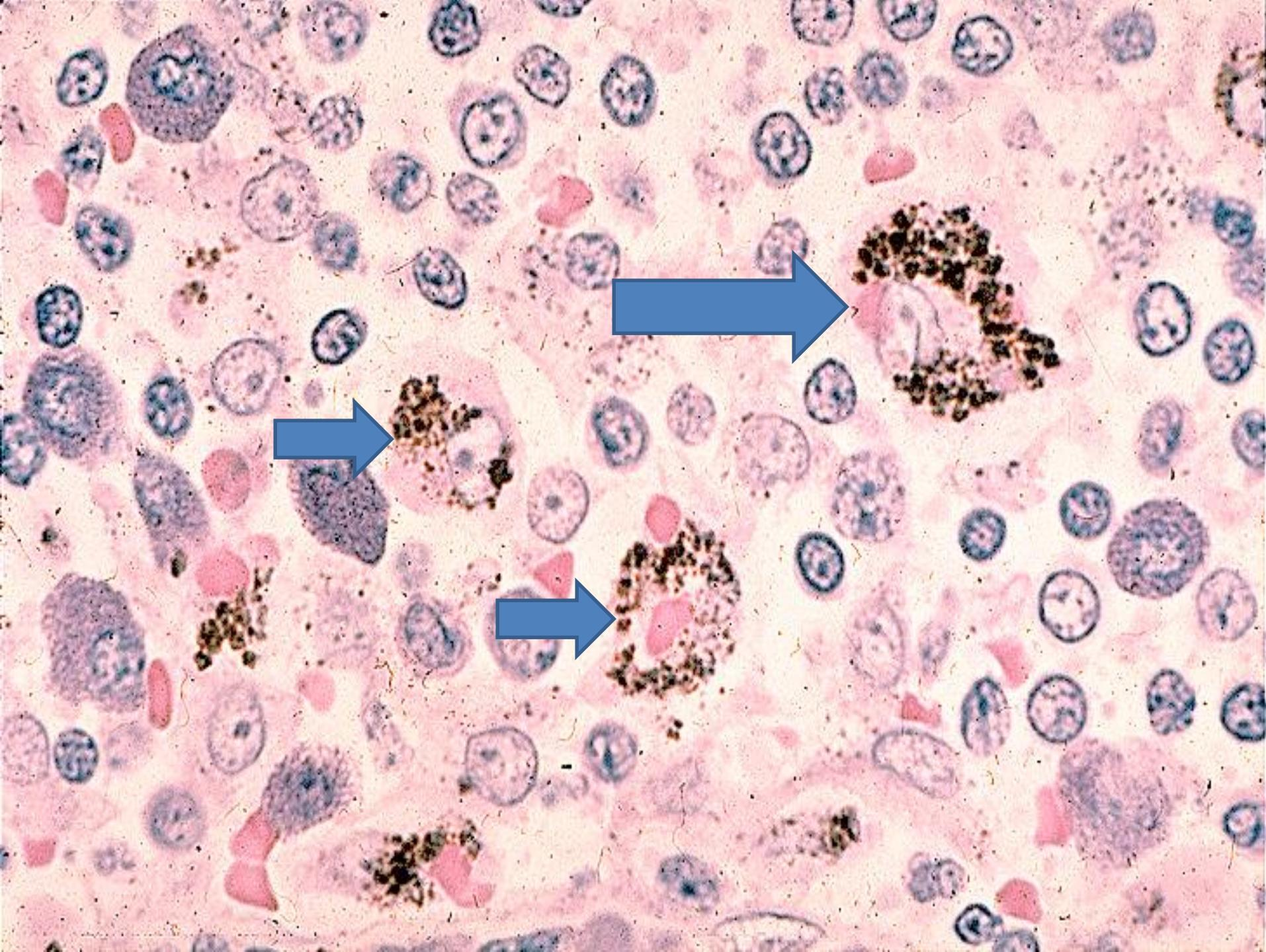

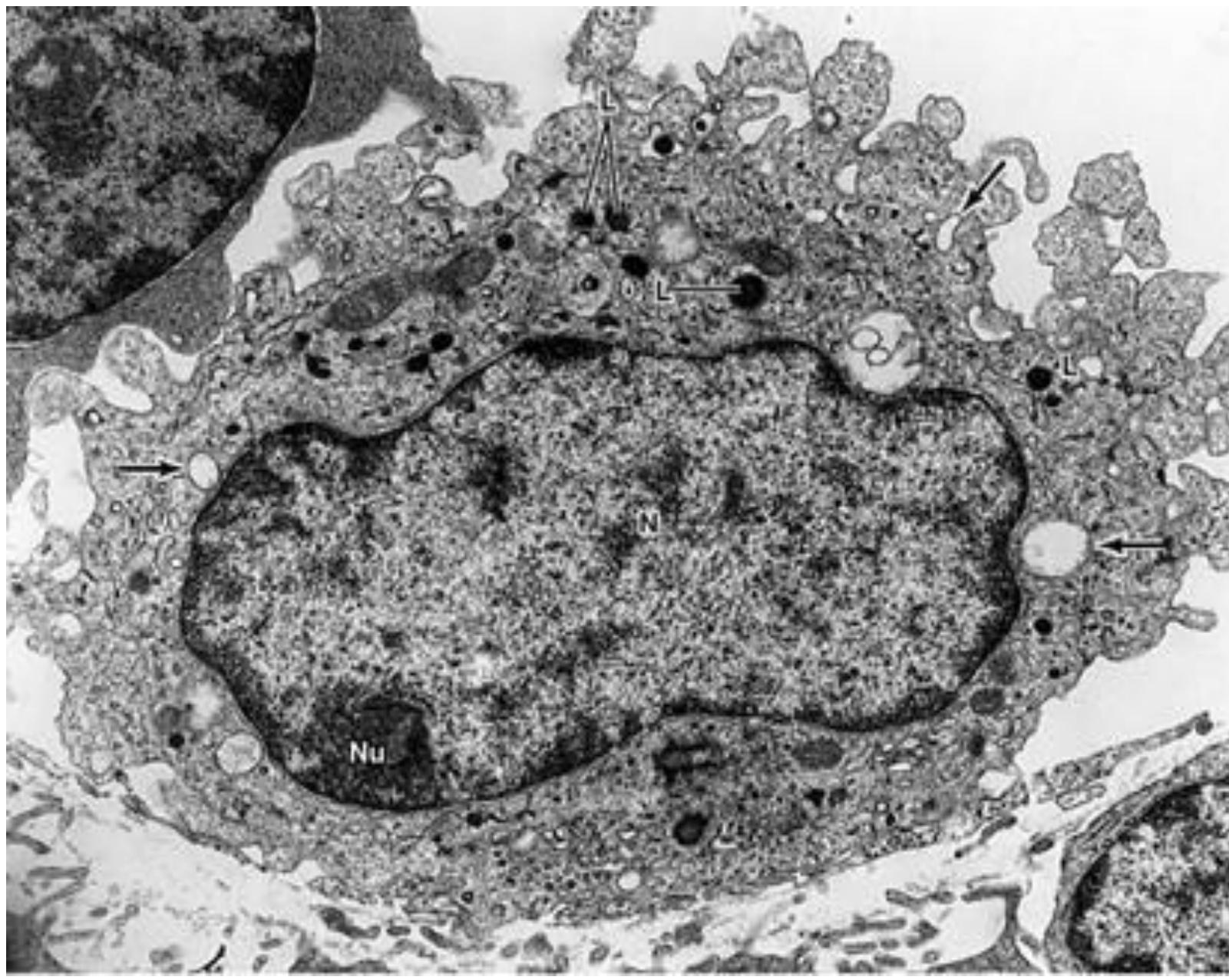

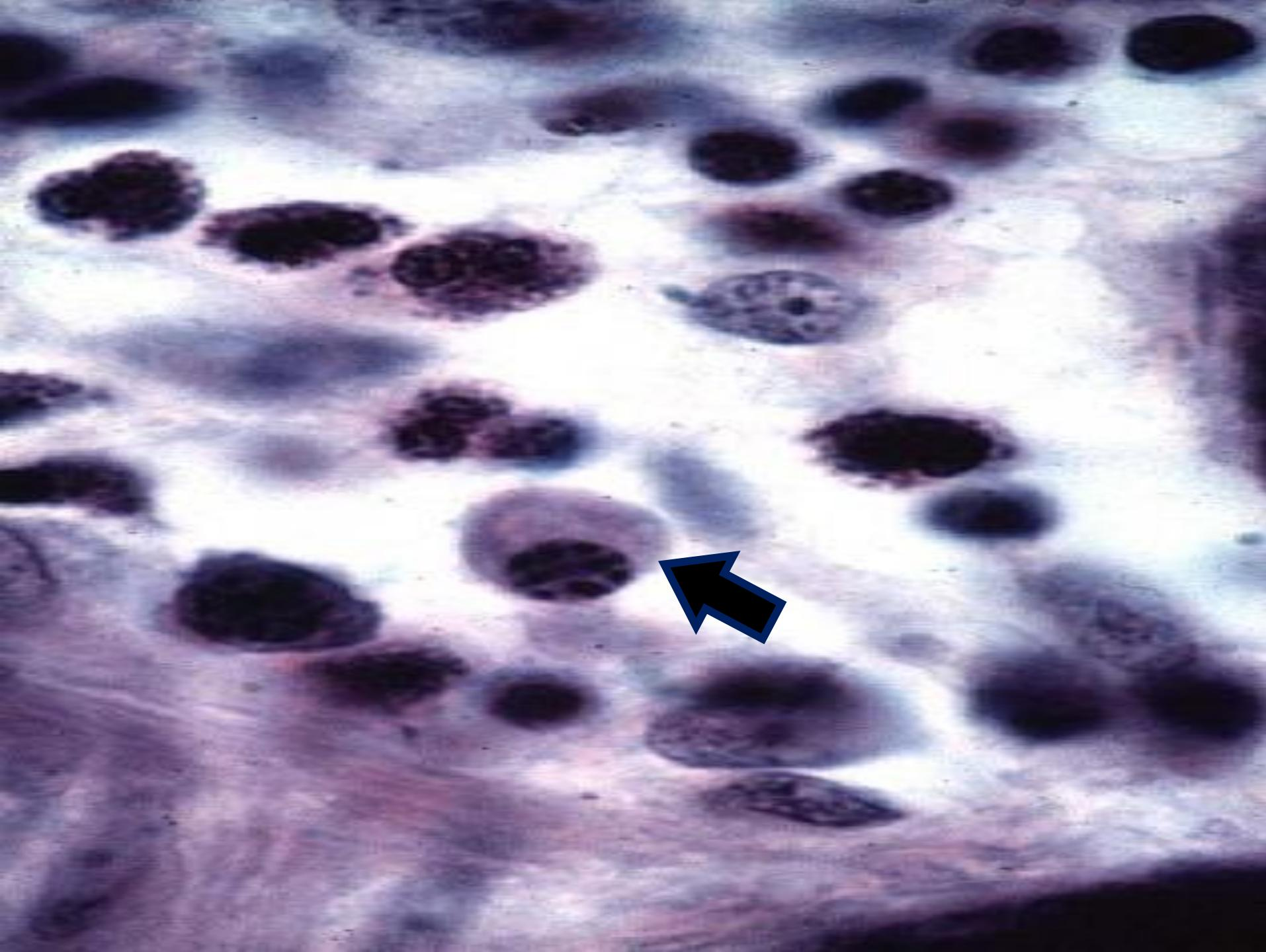

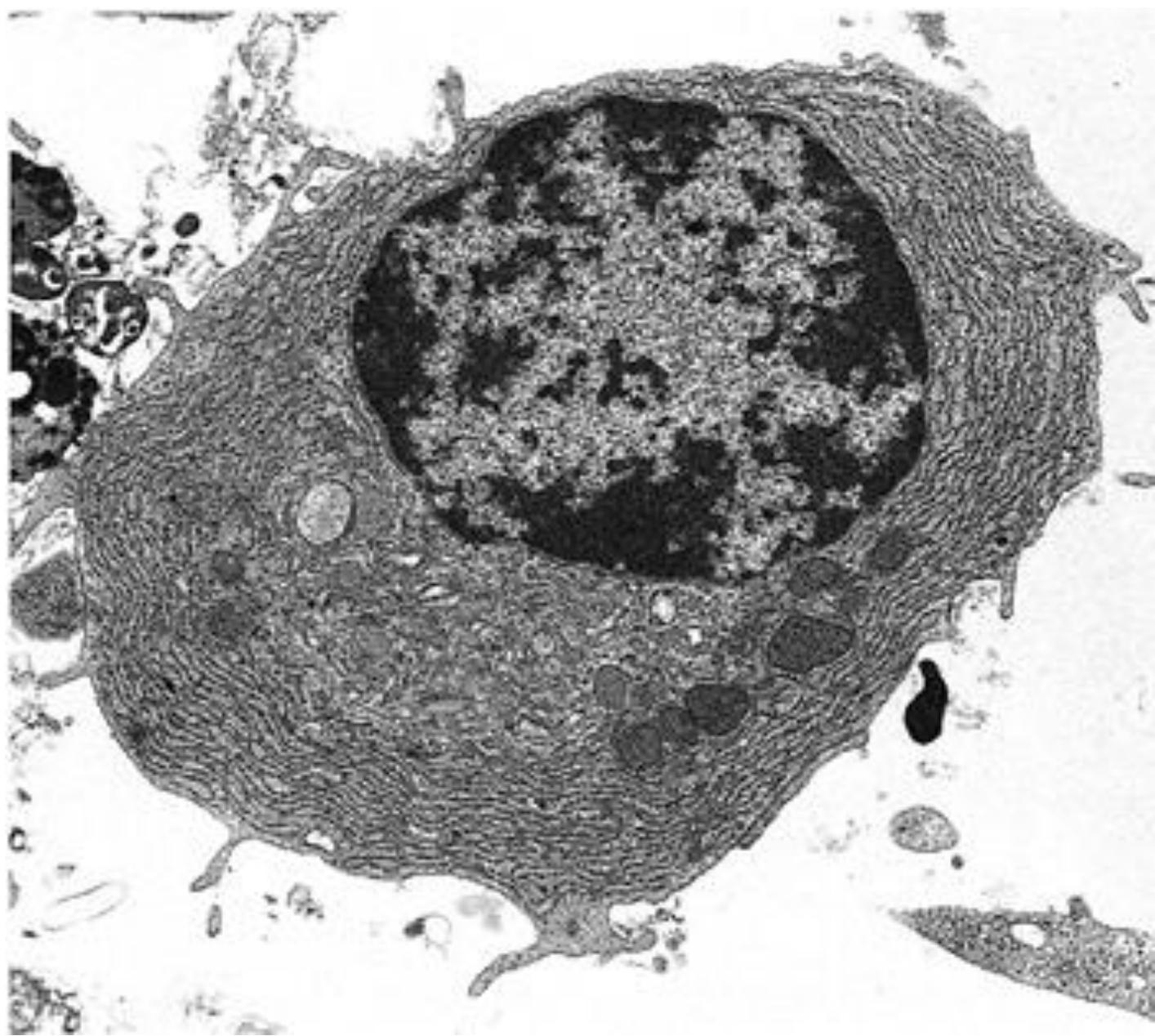

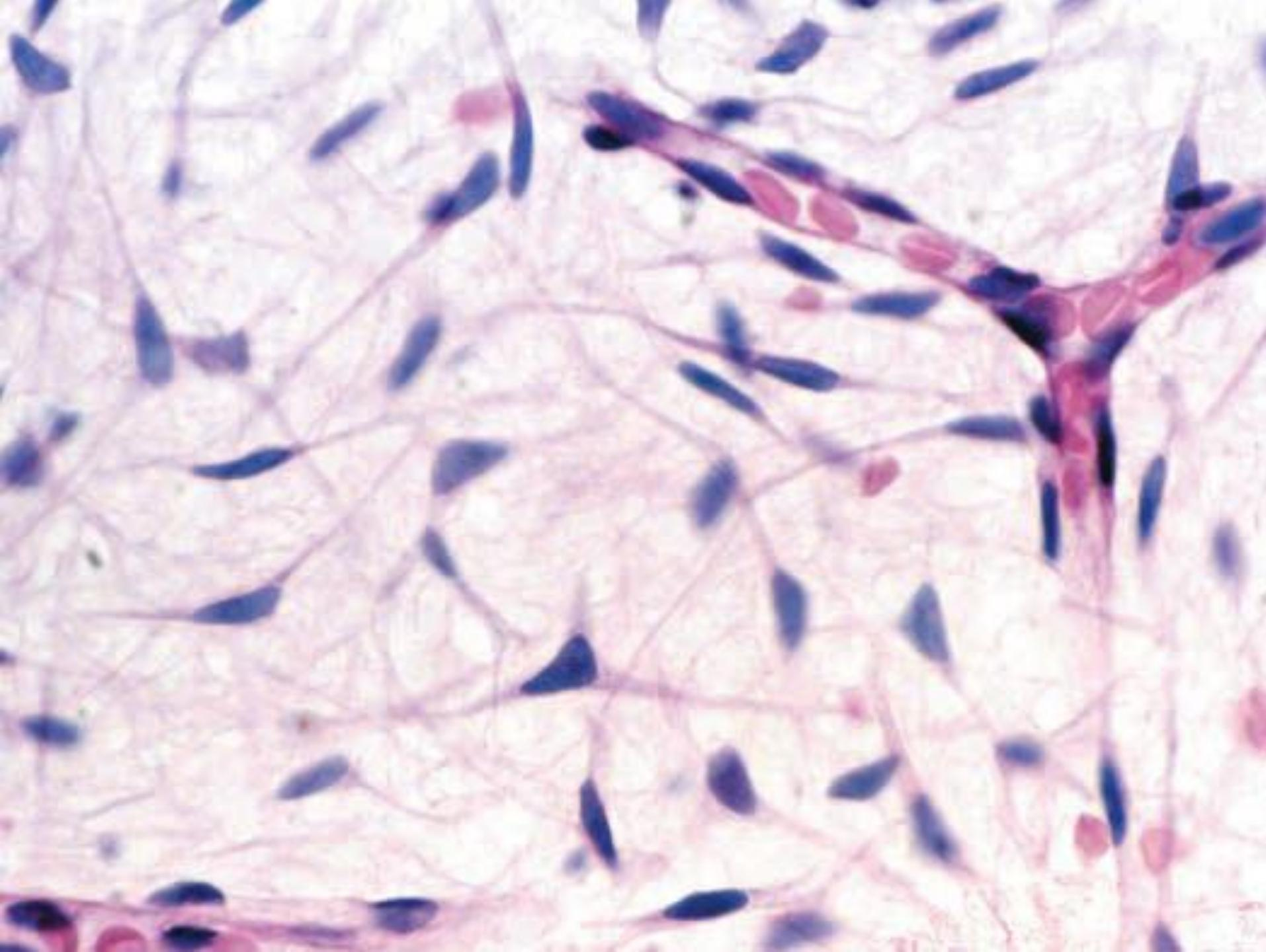

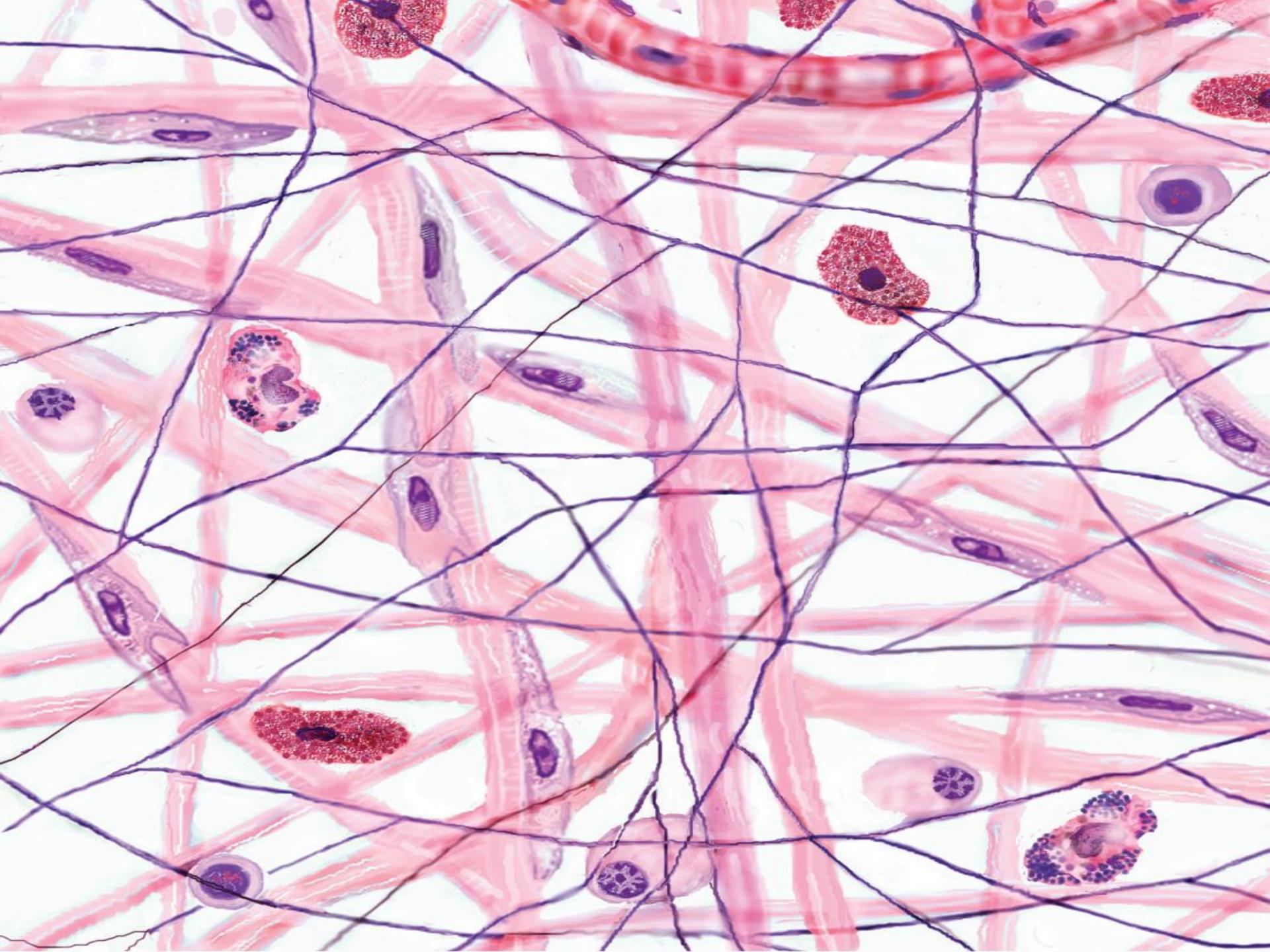

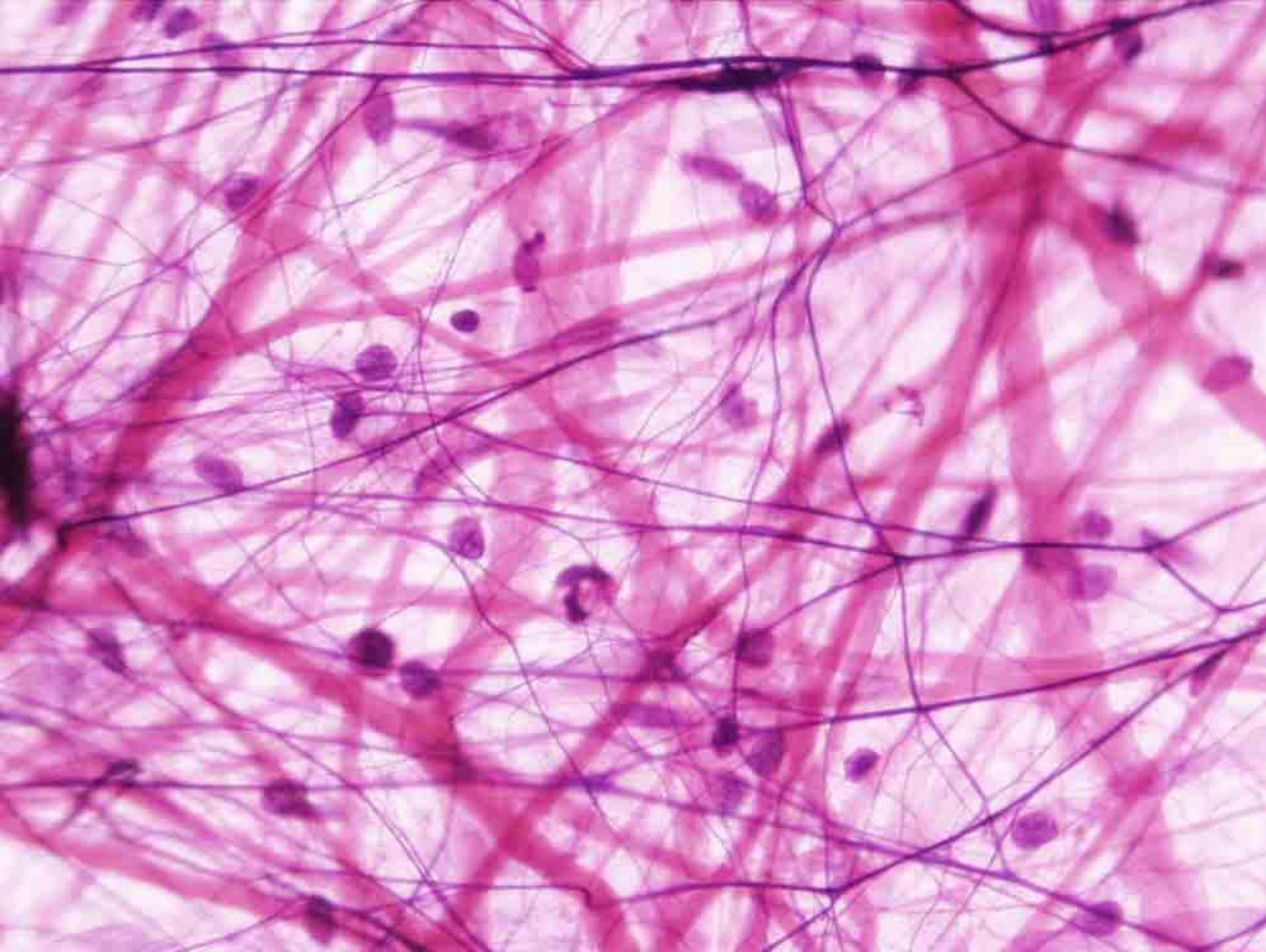

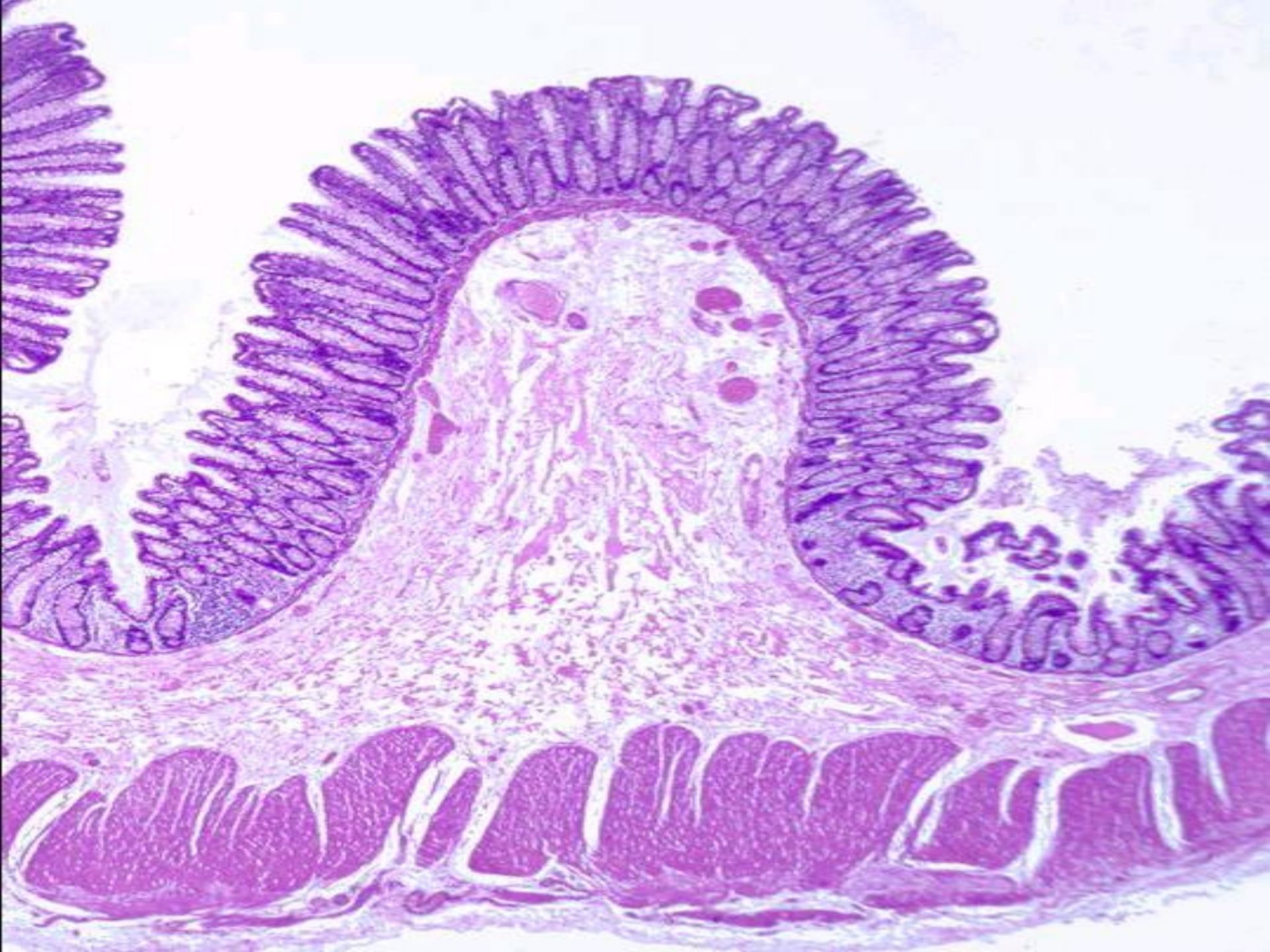

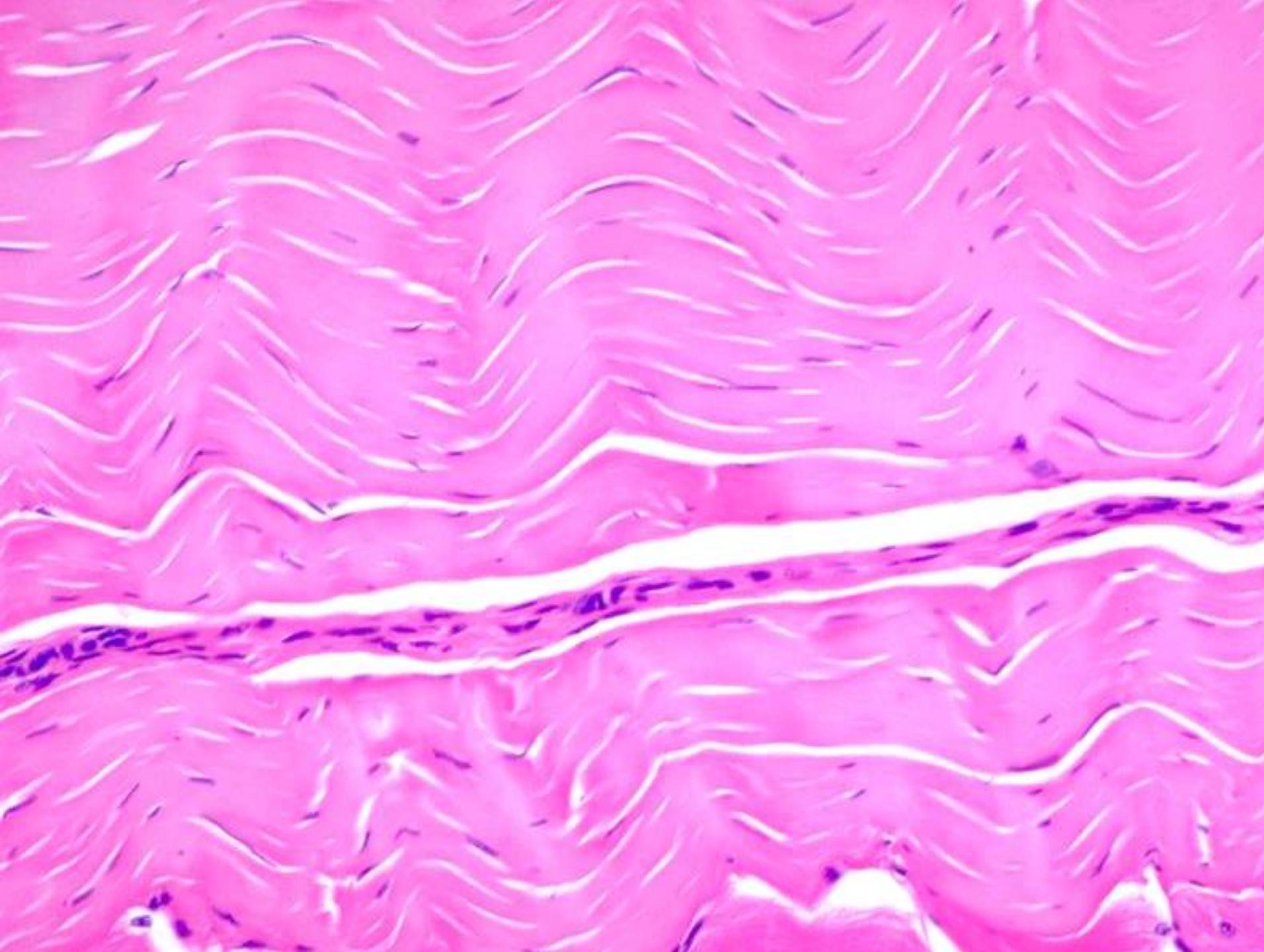

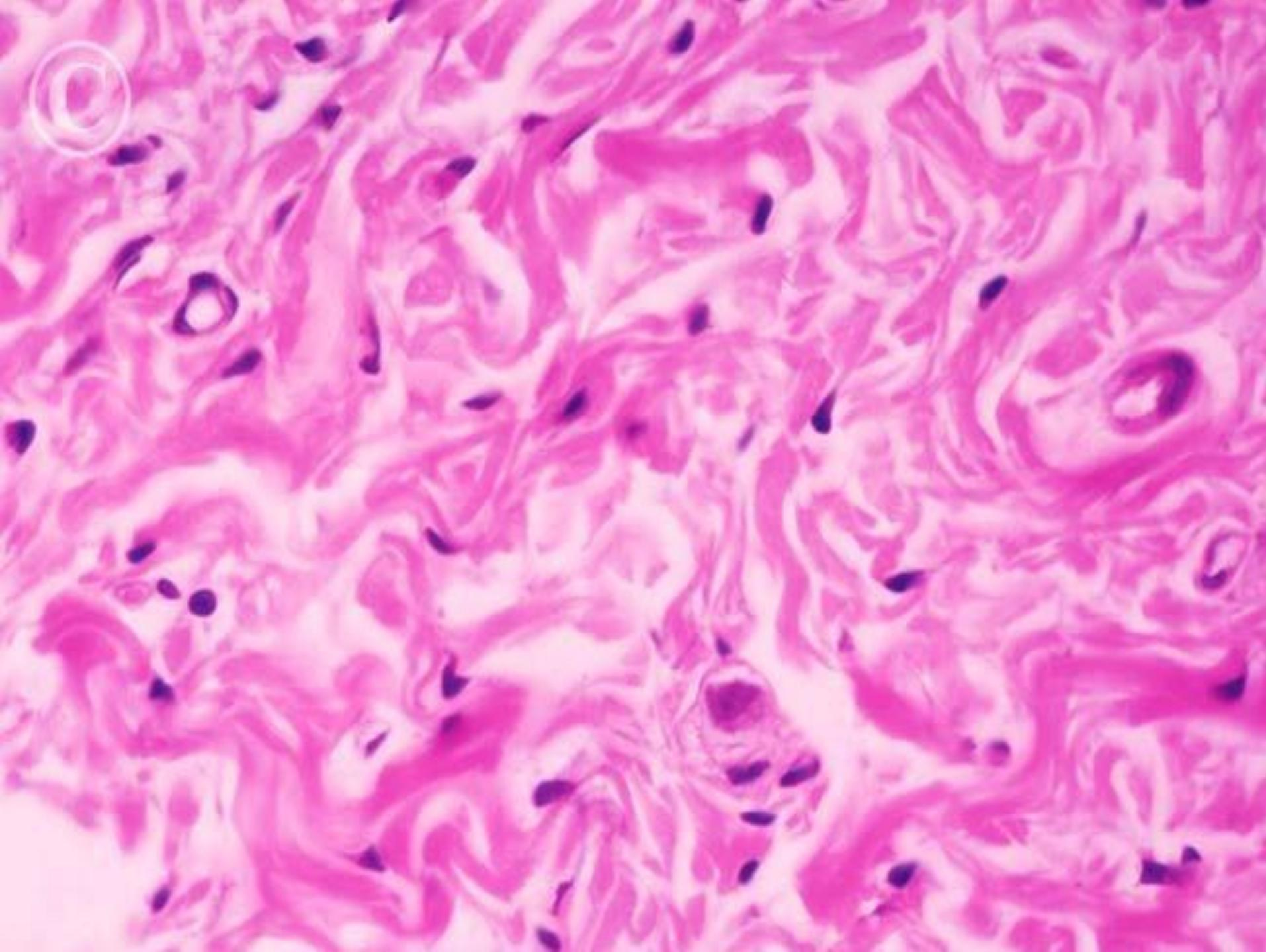

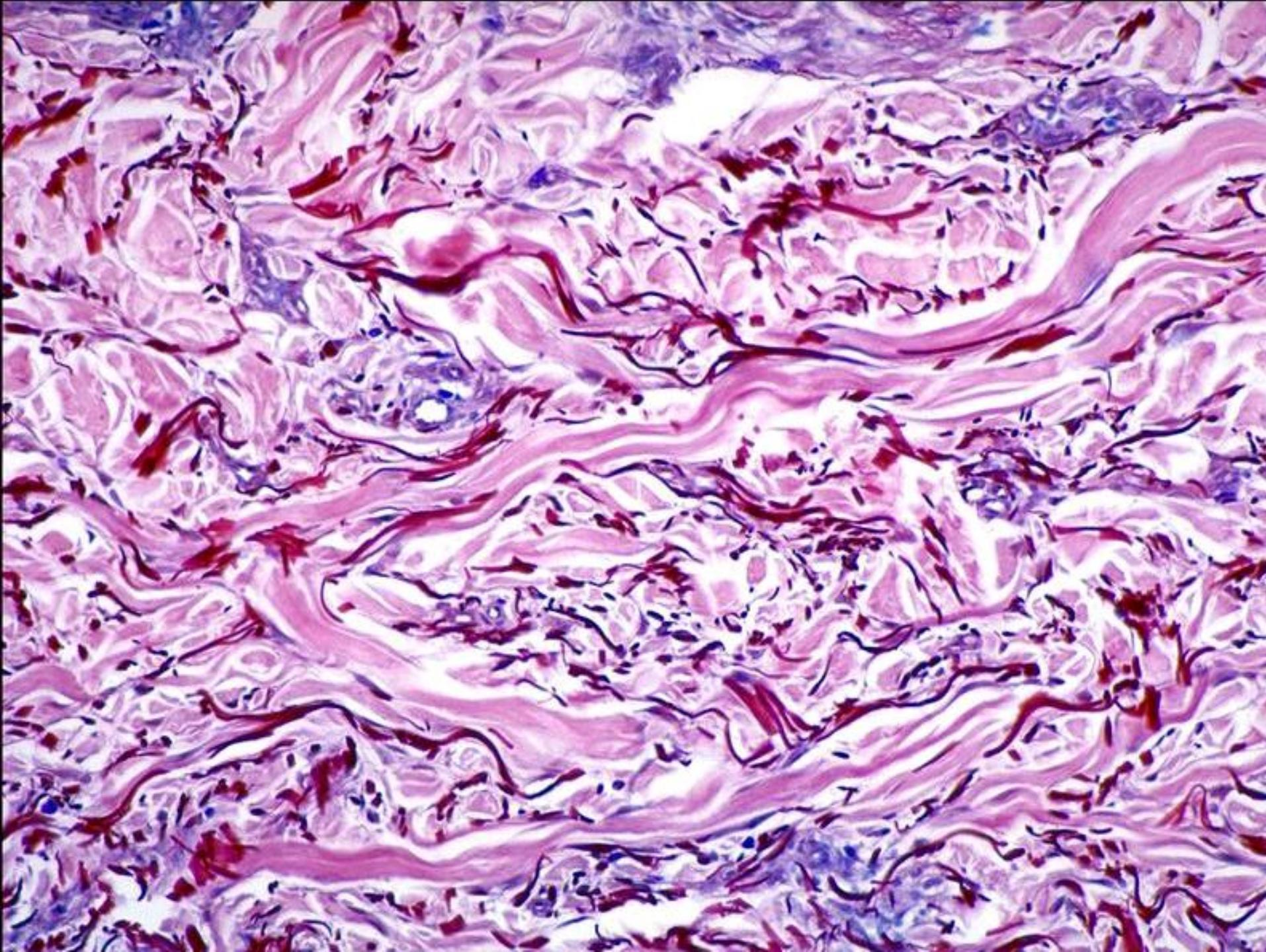

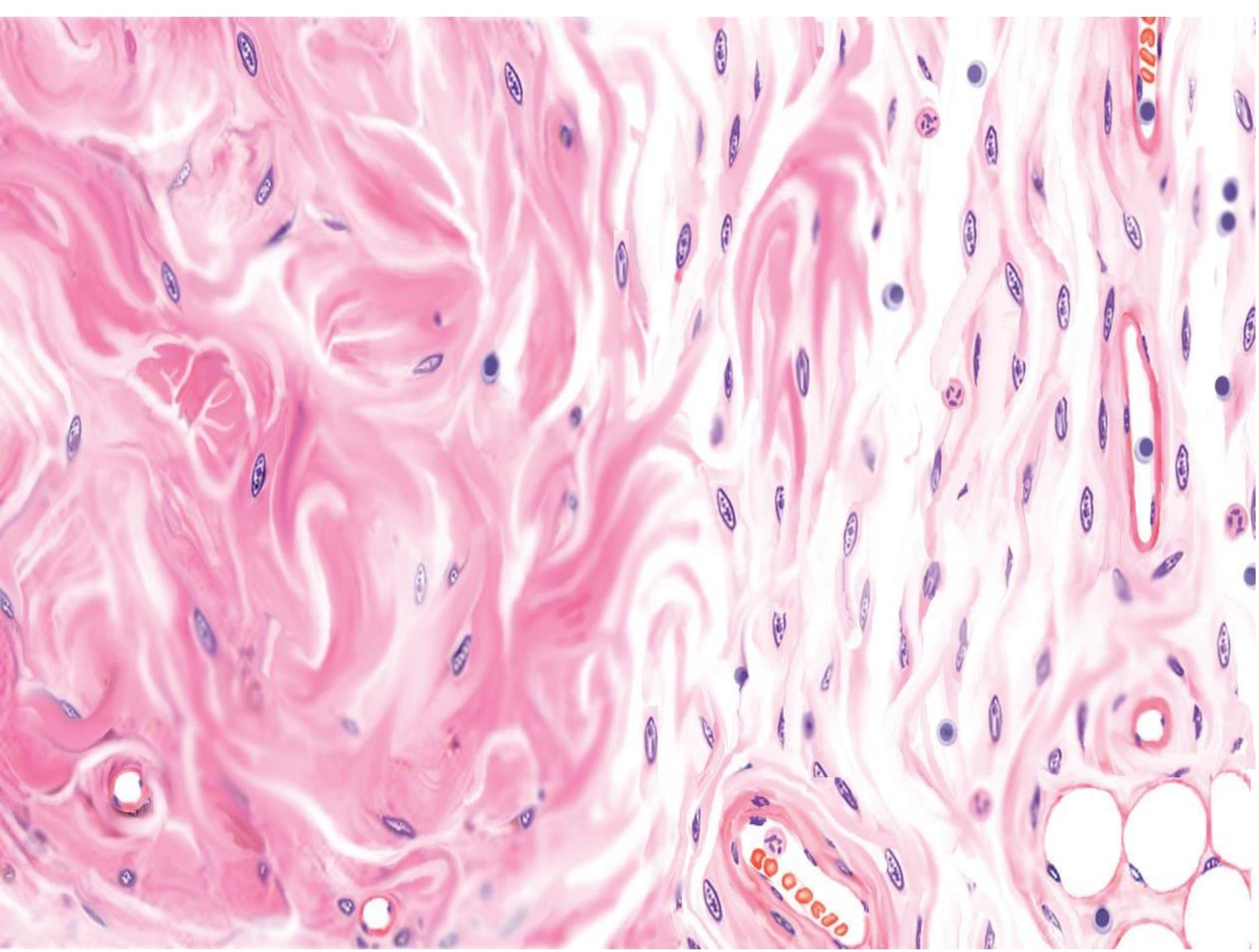

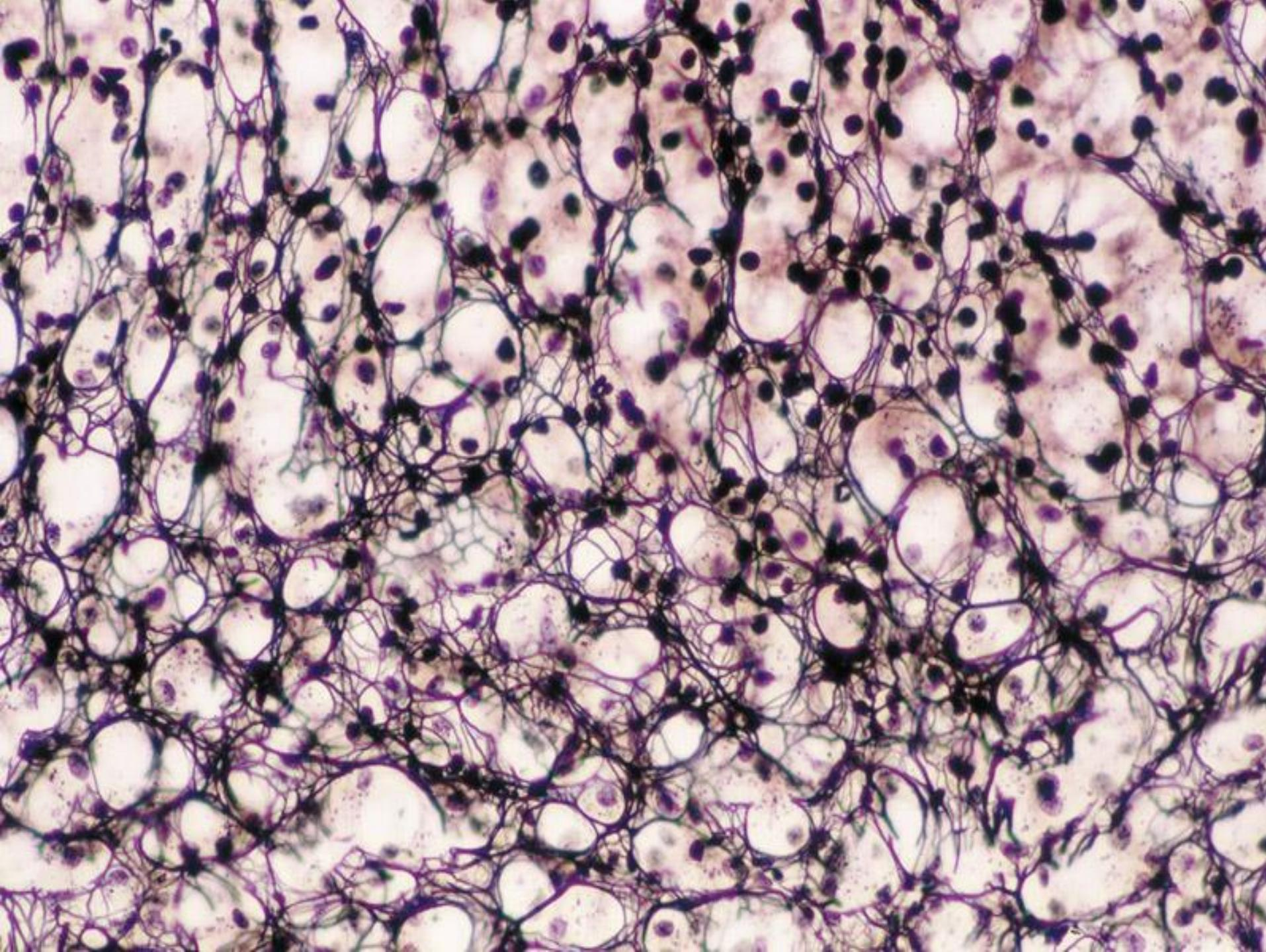

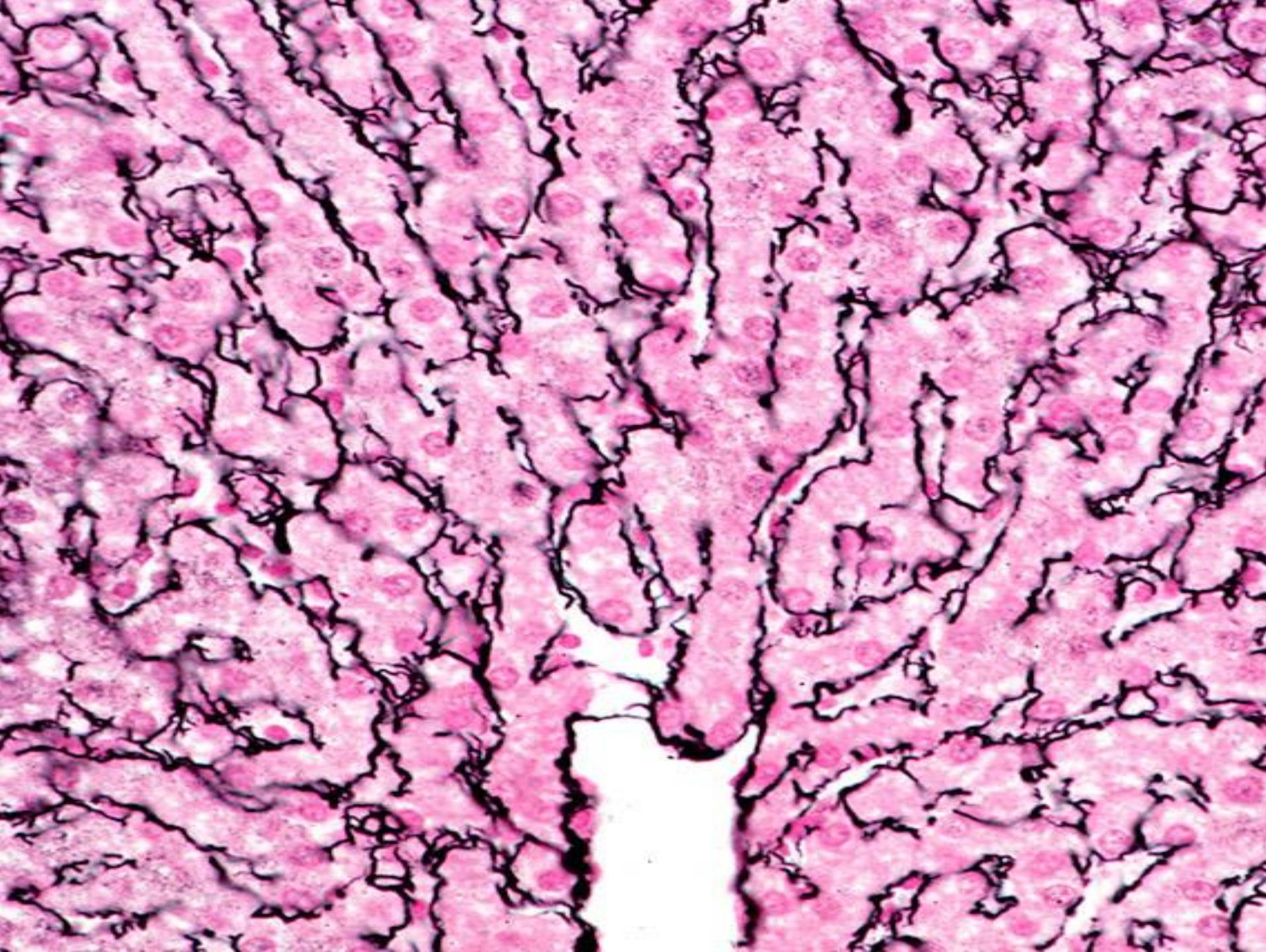

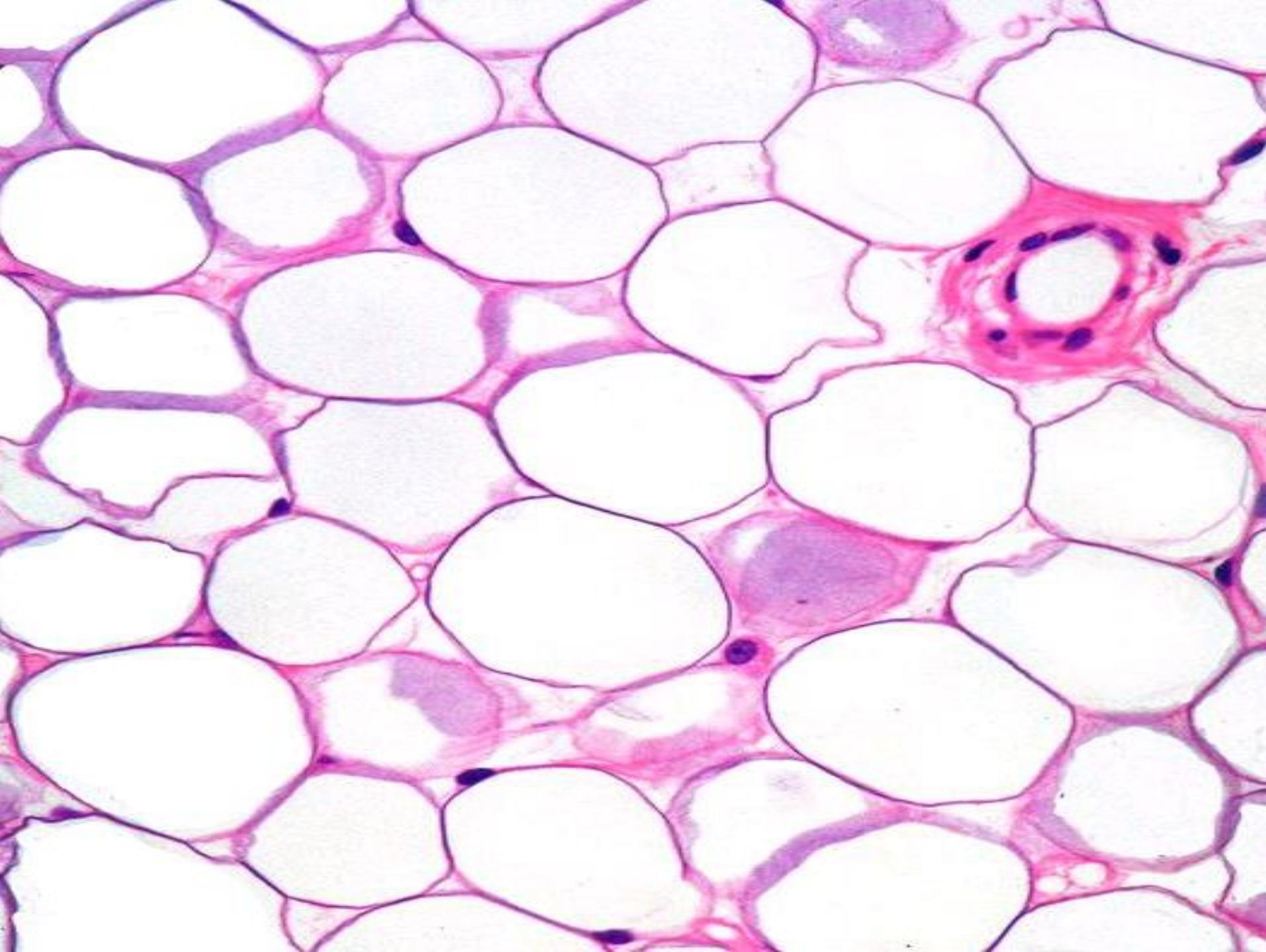

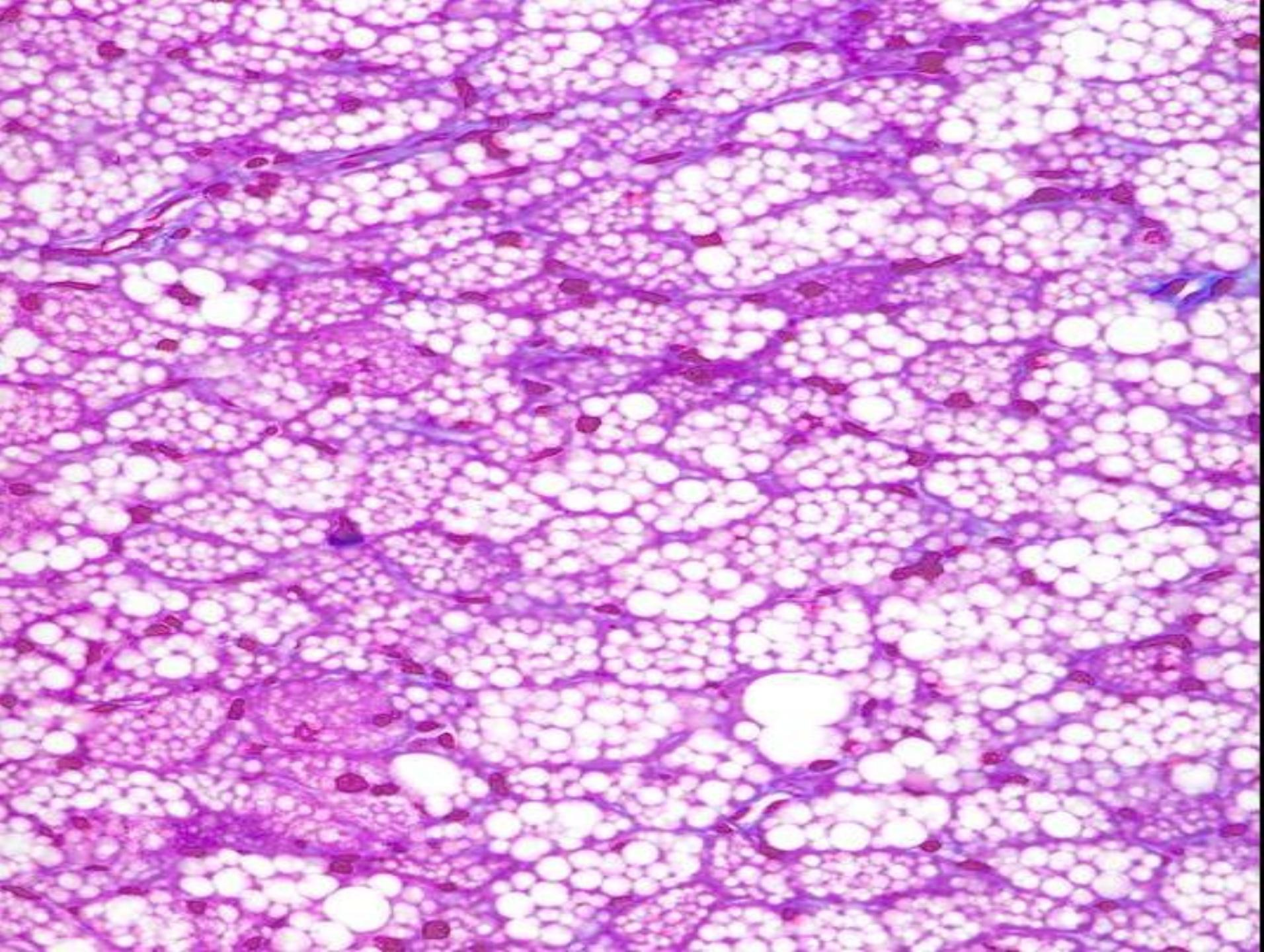

Cartilage

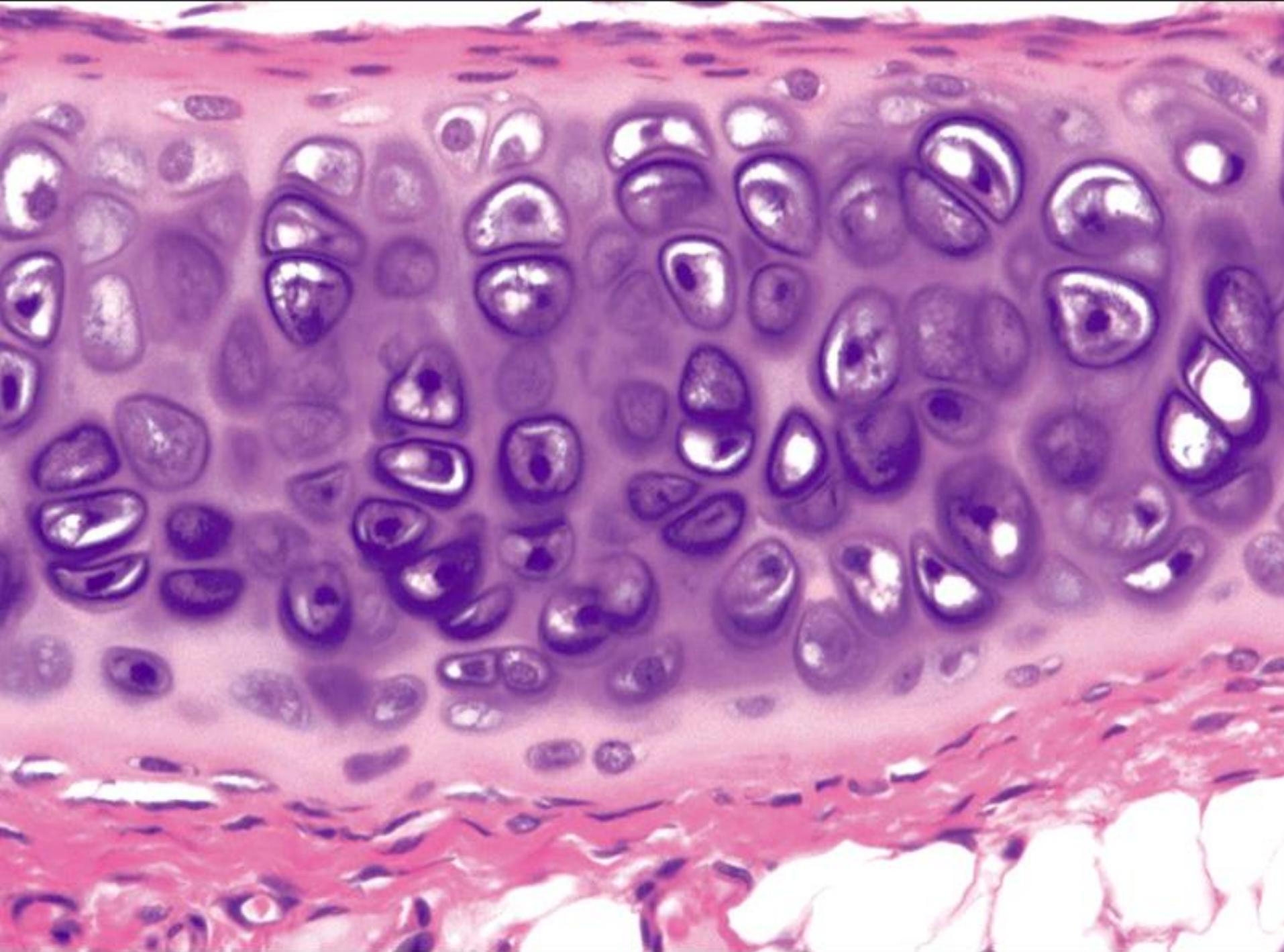

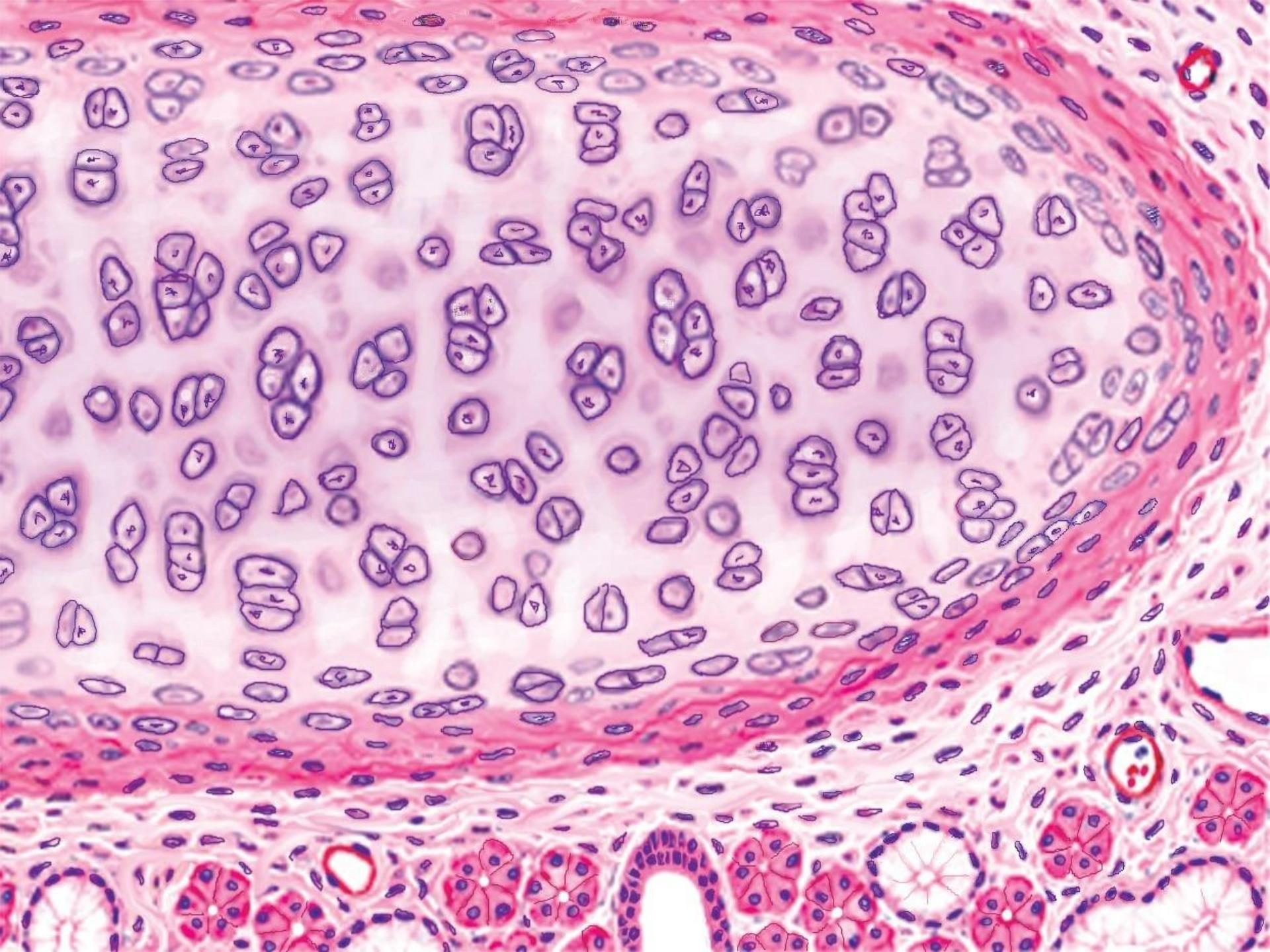

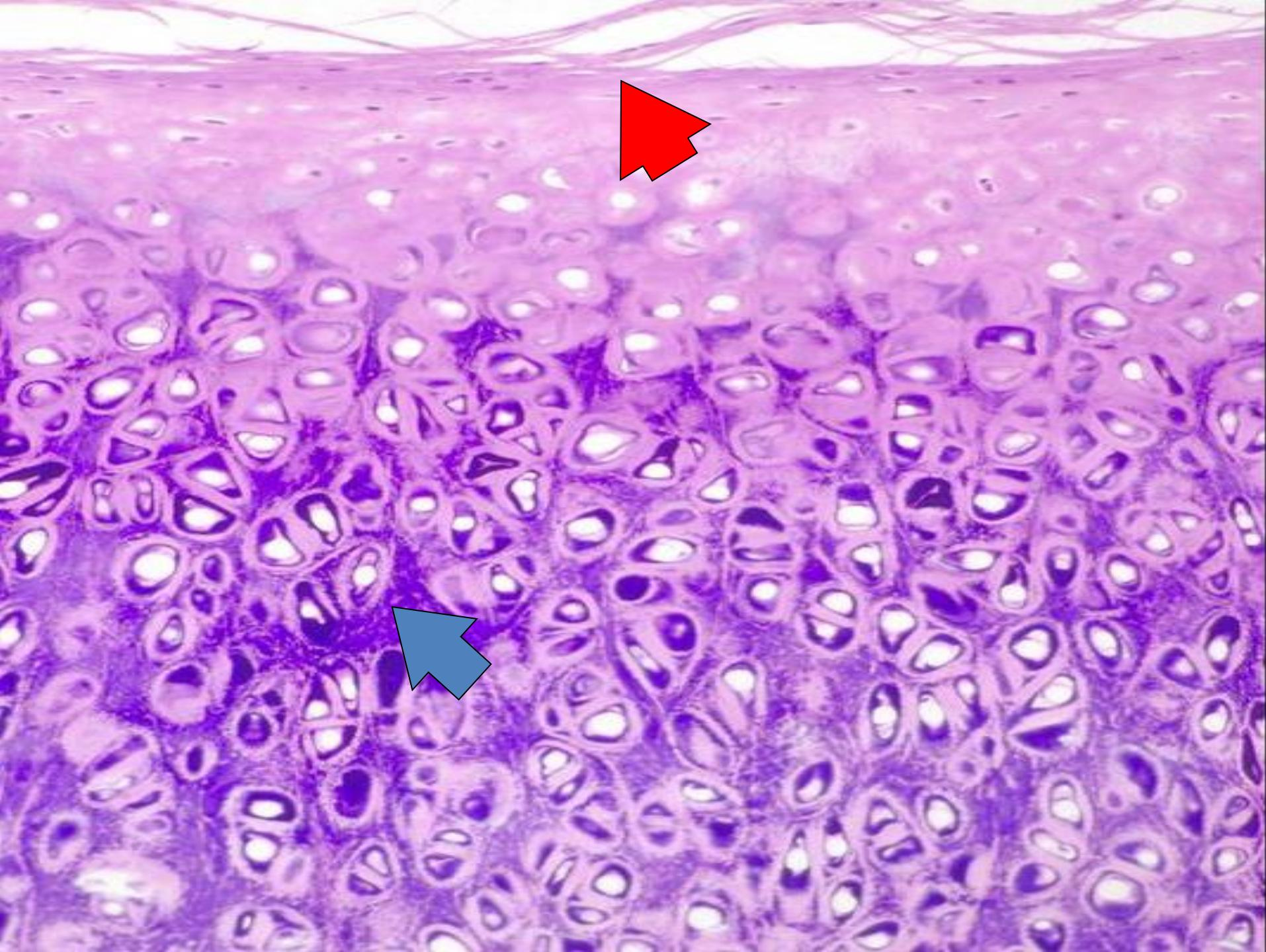

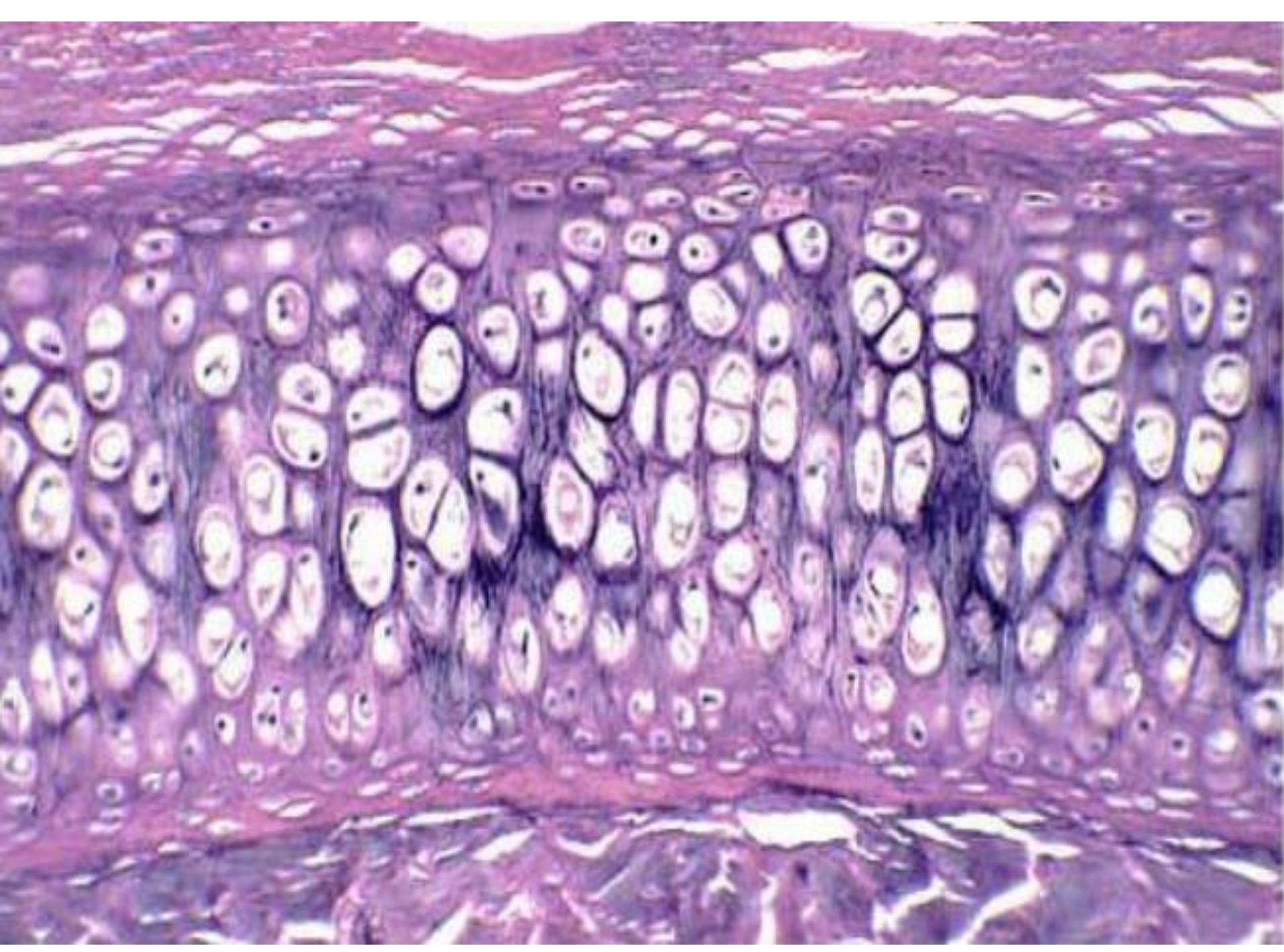

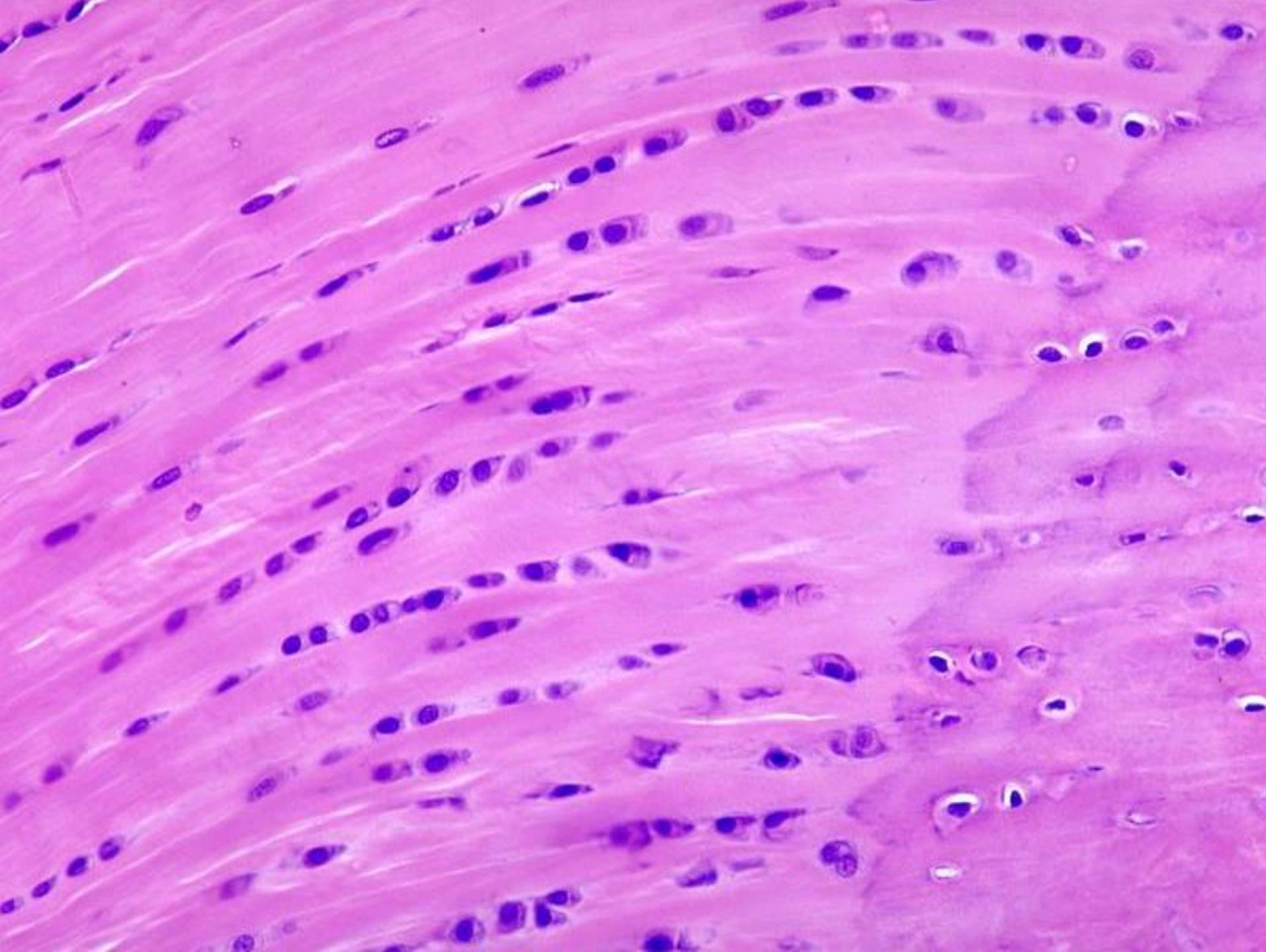

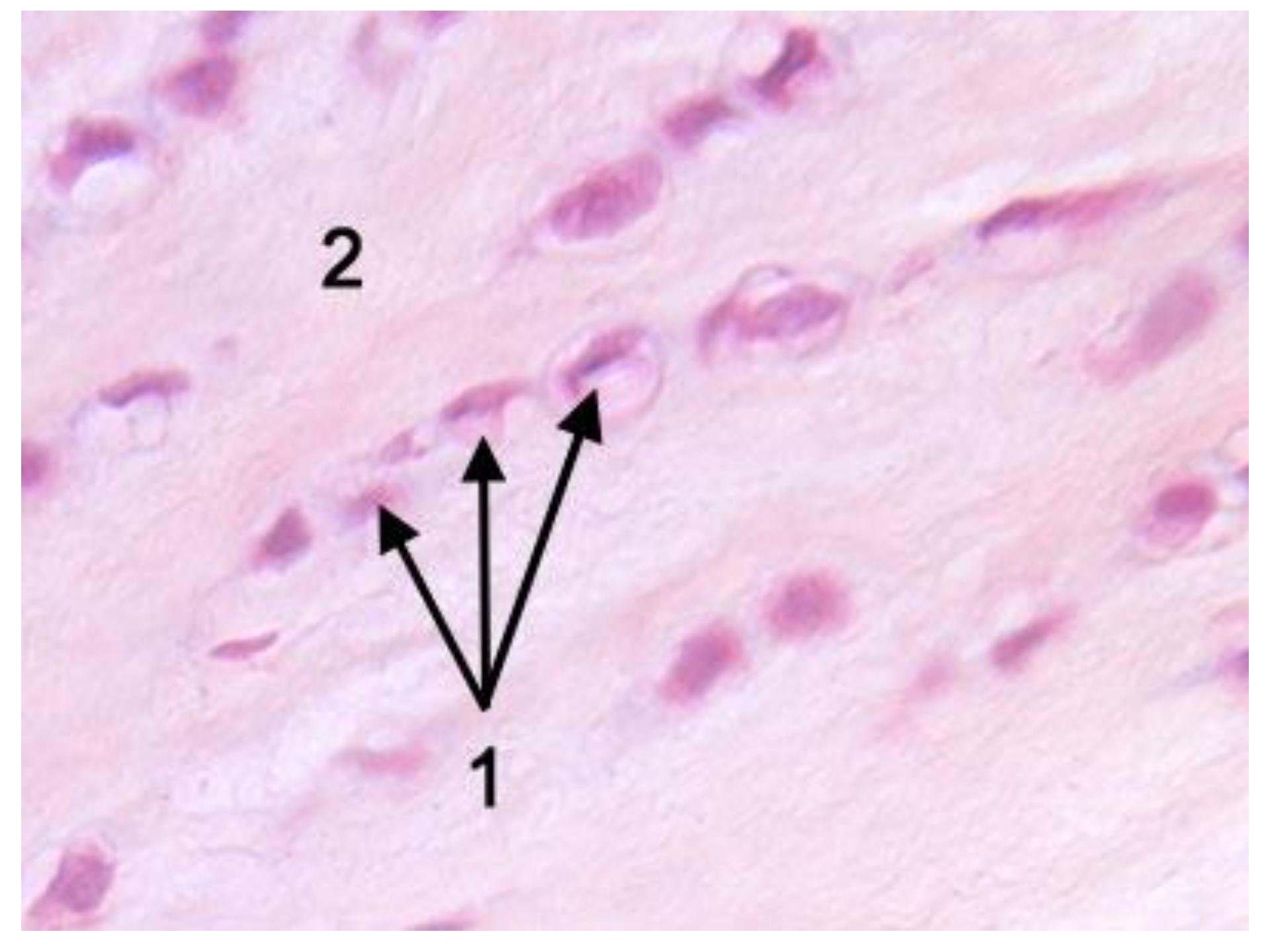

2

1



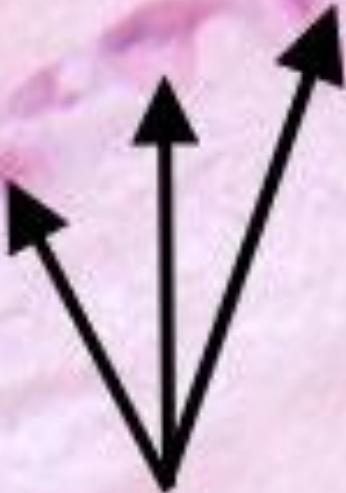

Bone

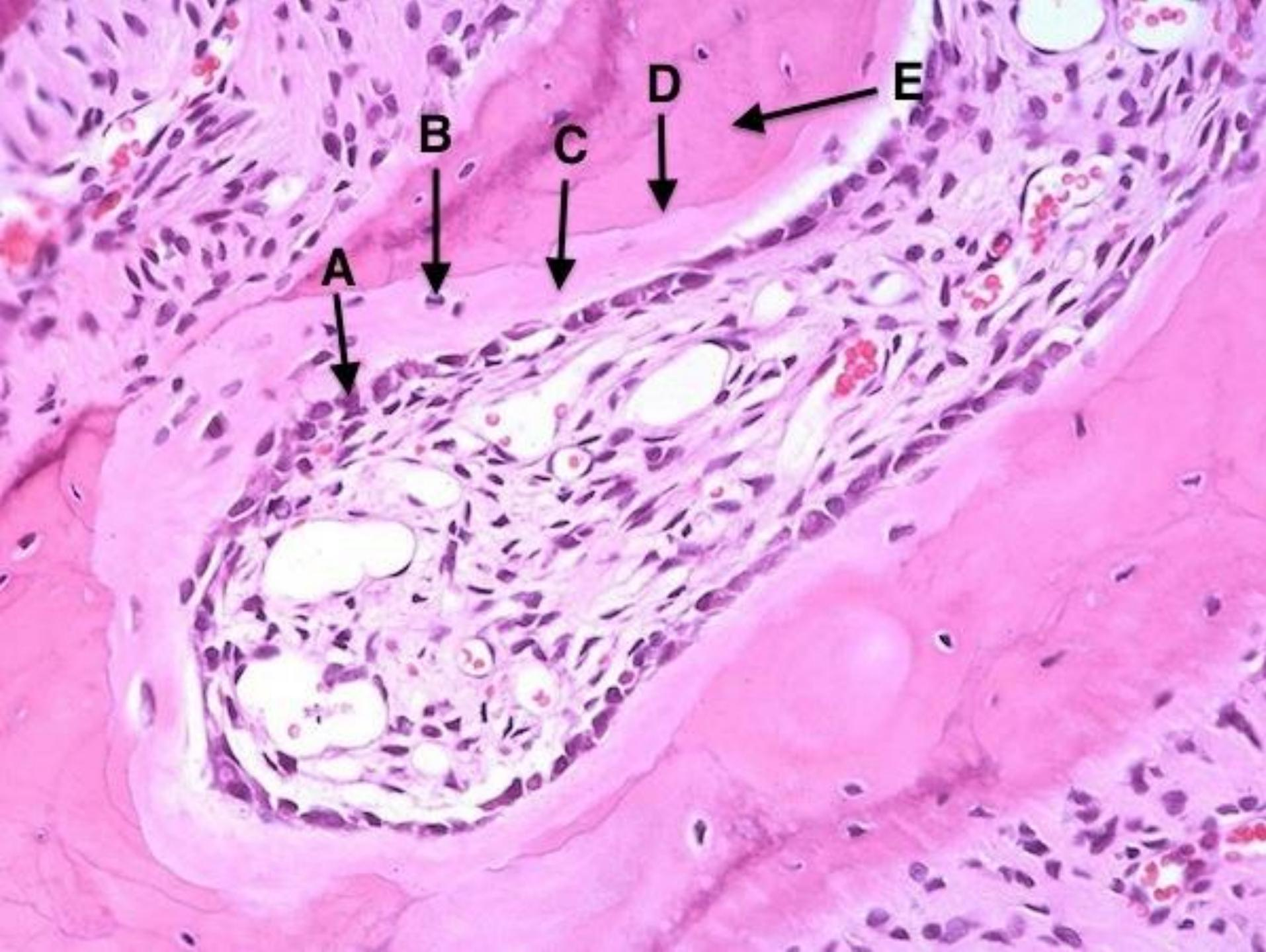

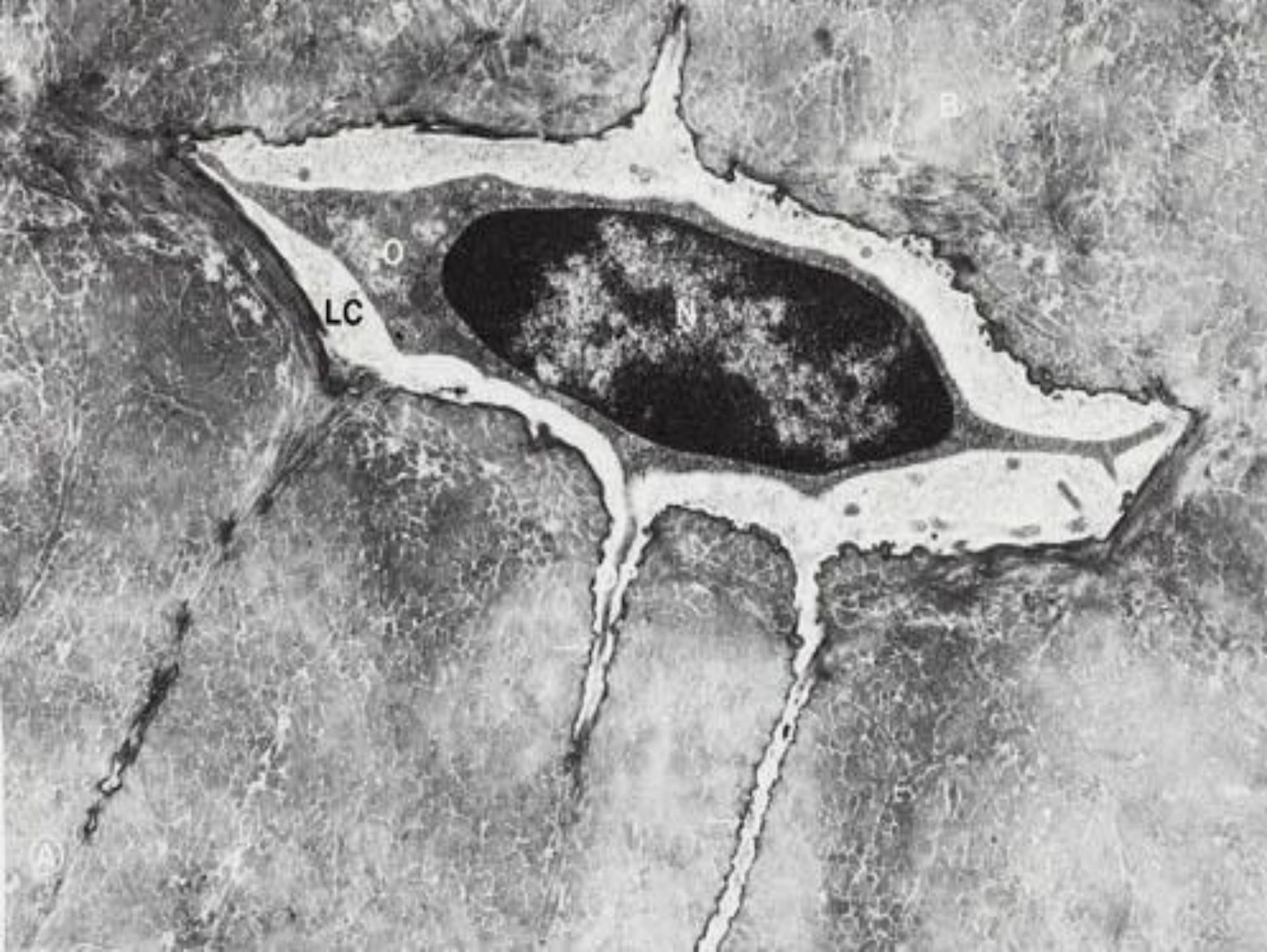

O

LC

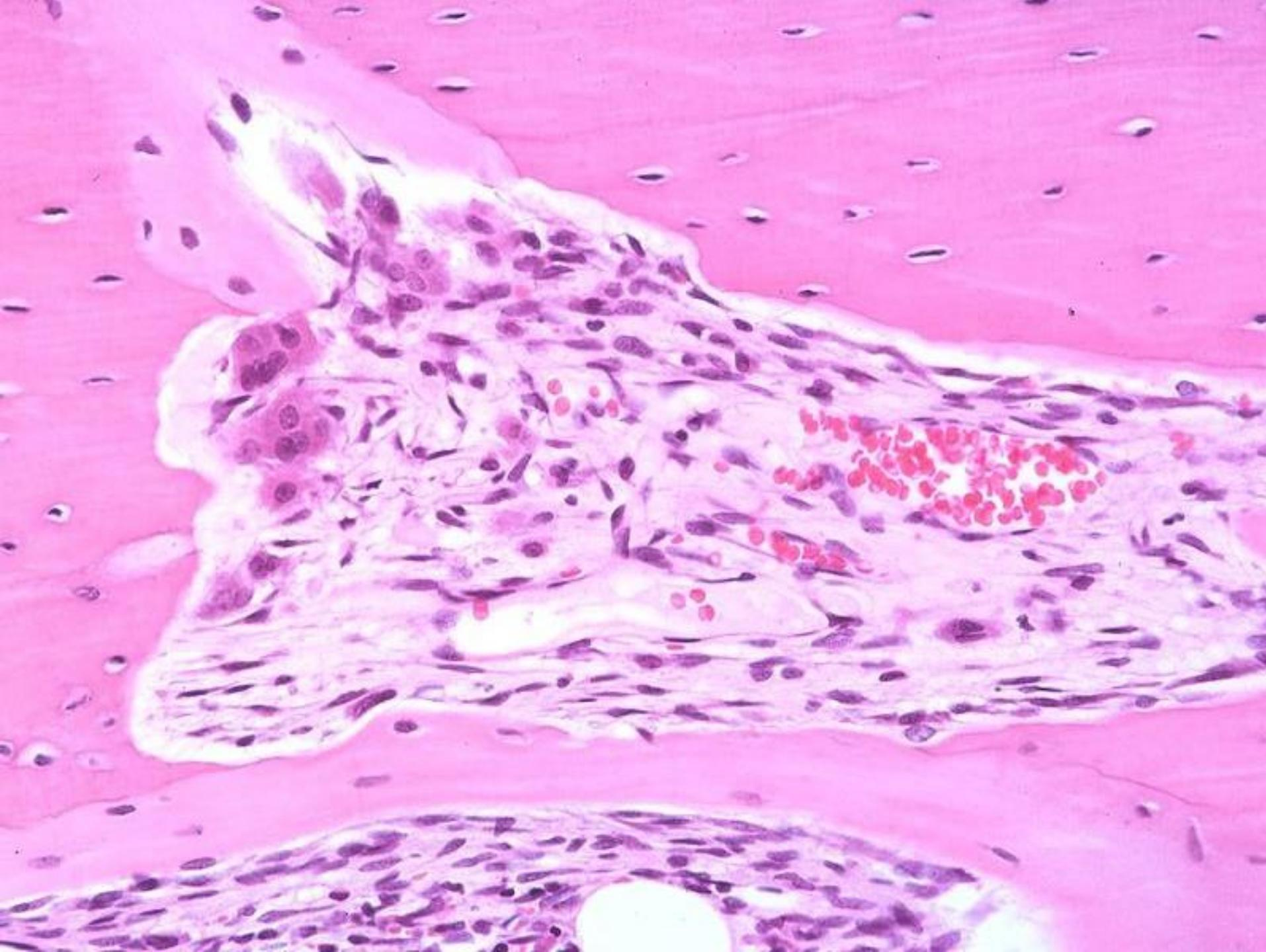

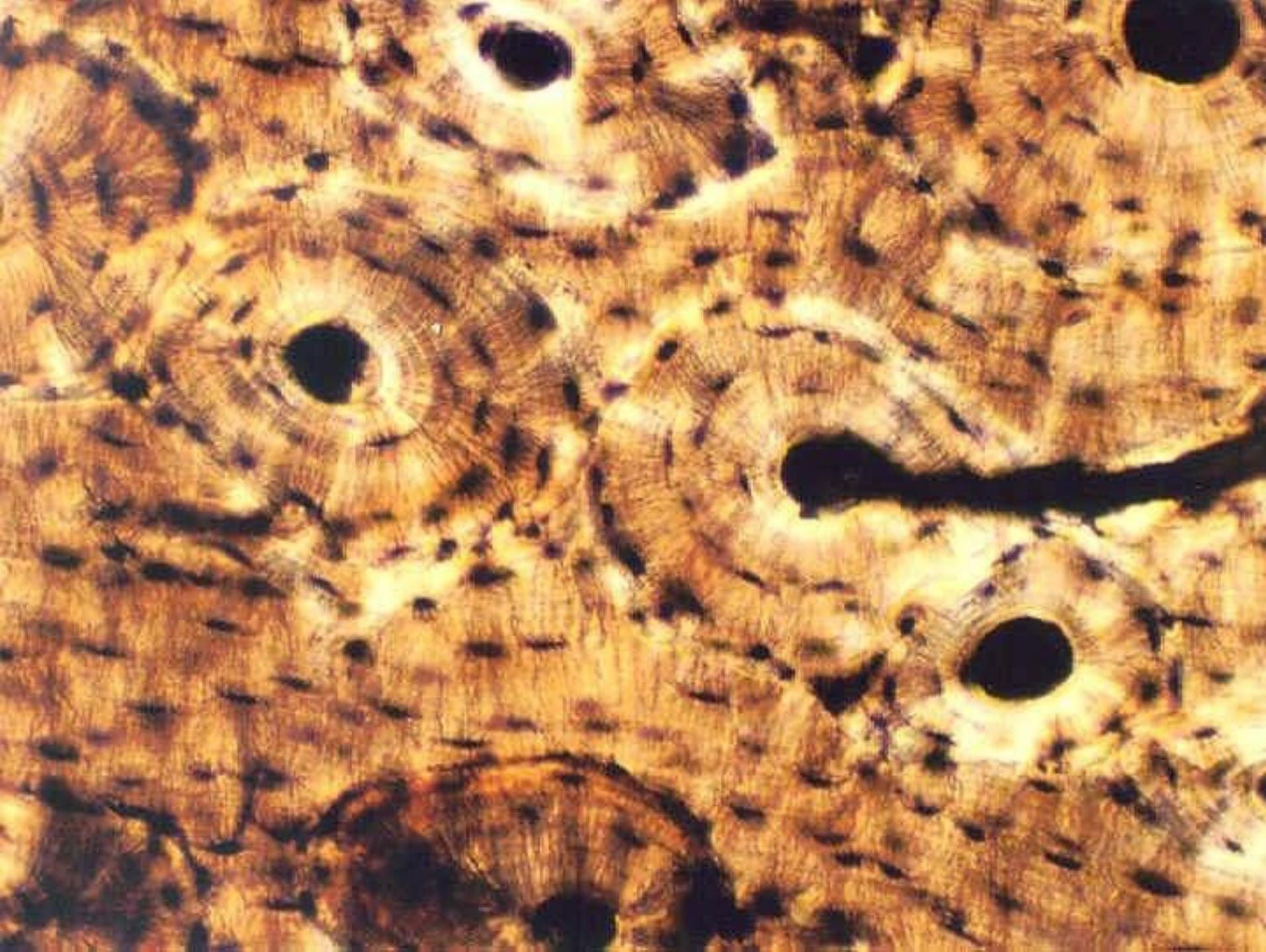

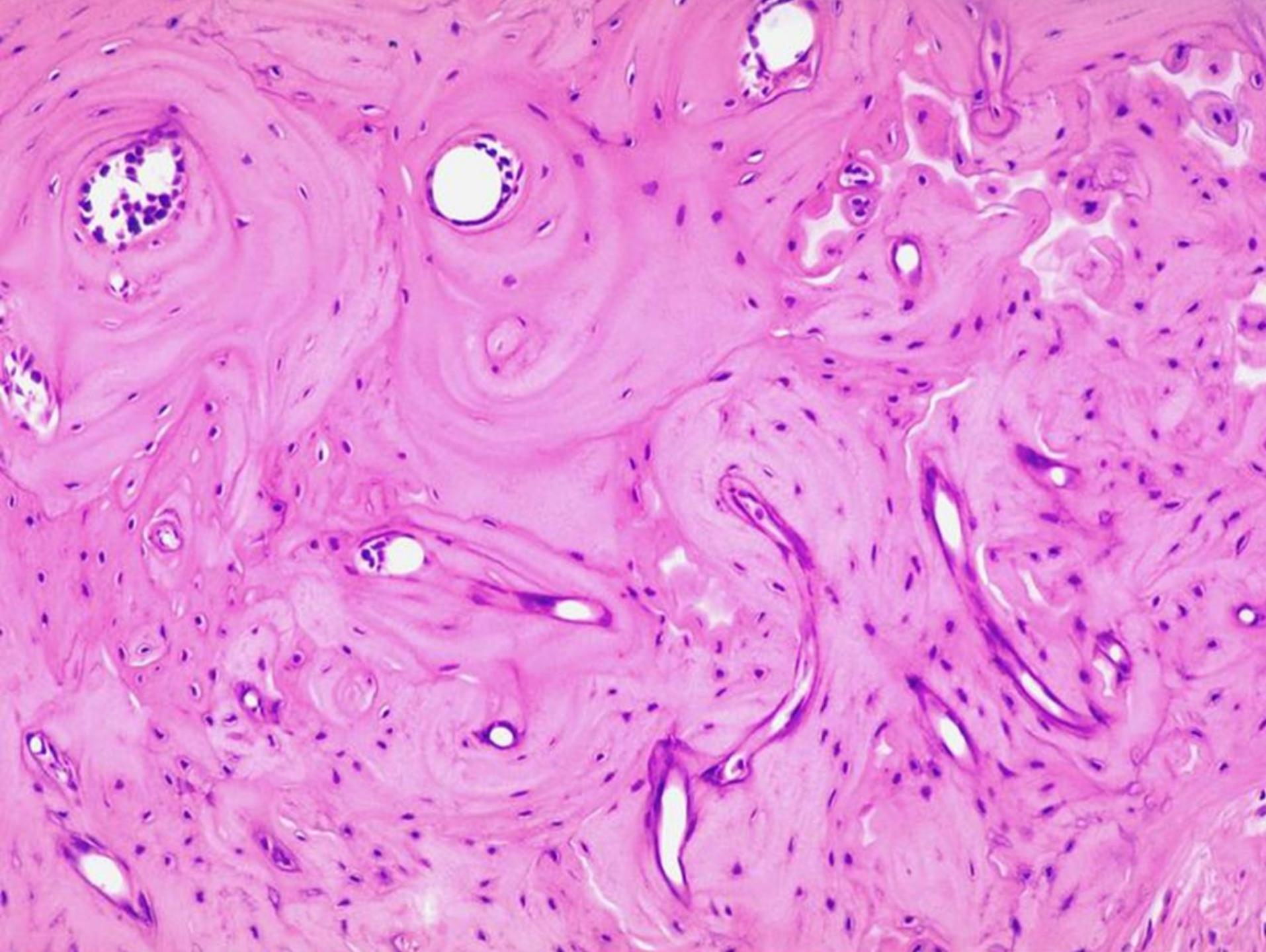

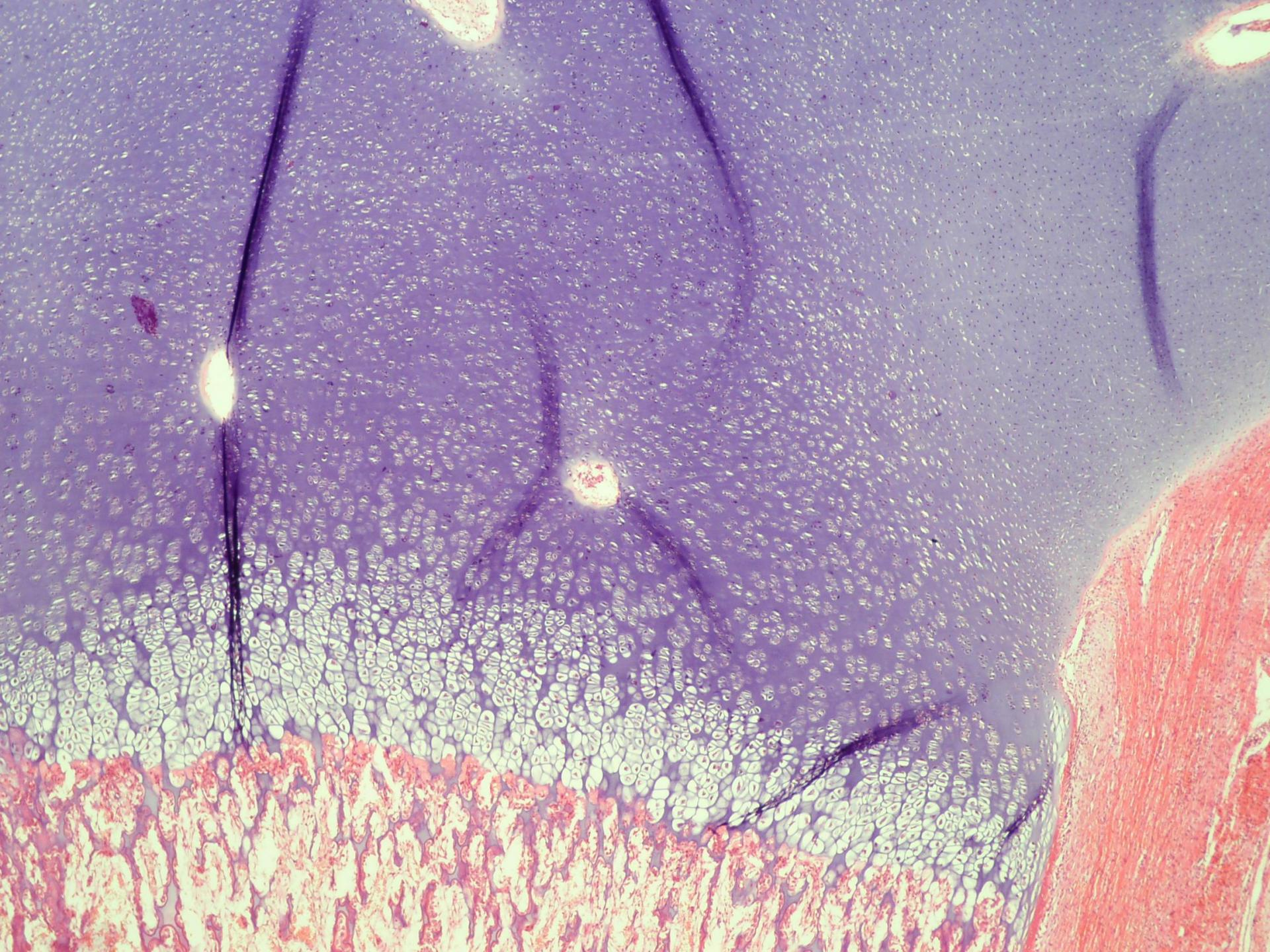

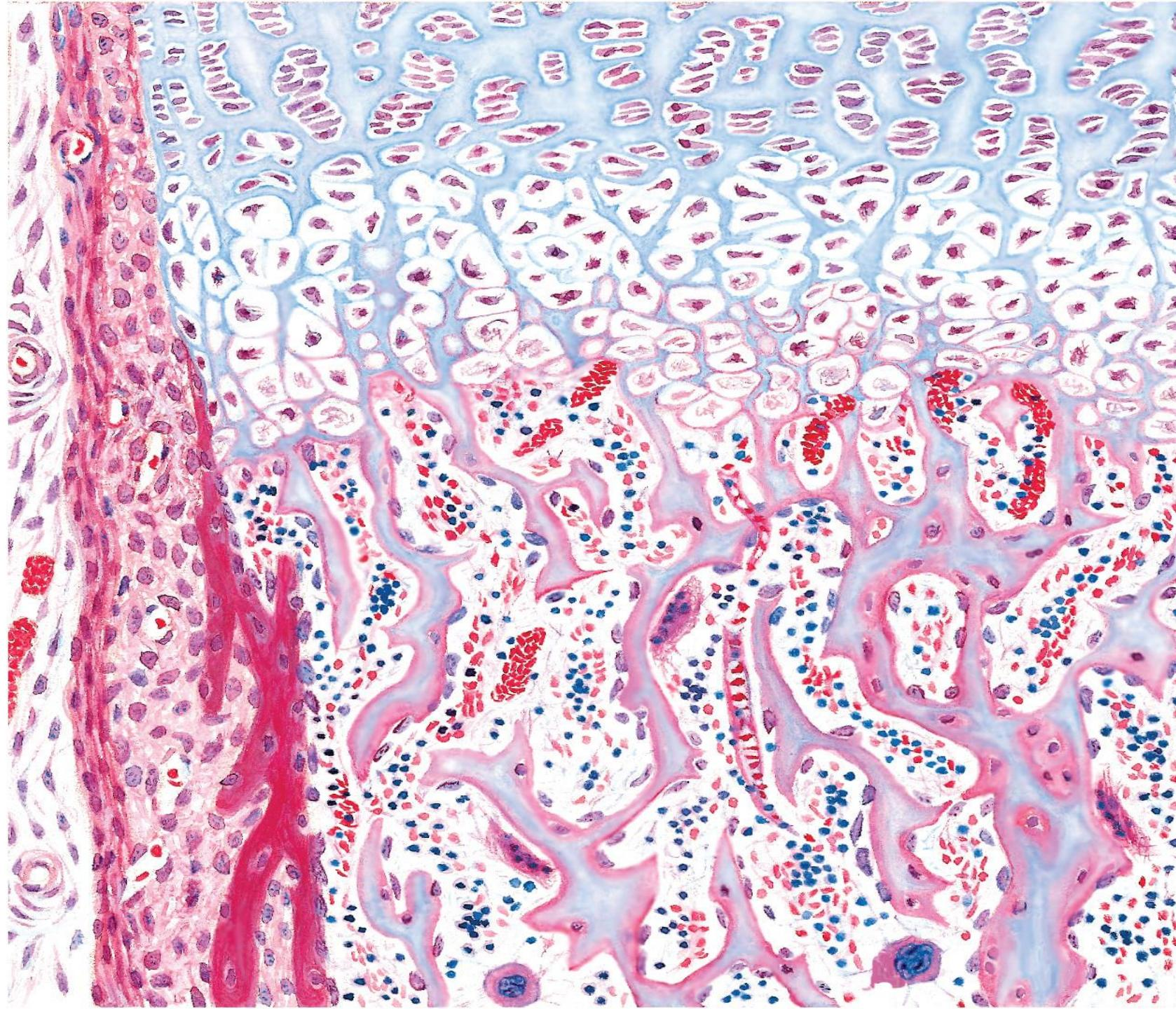

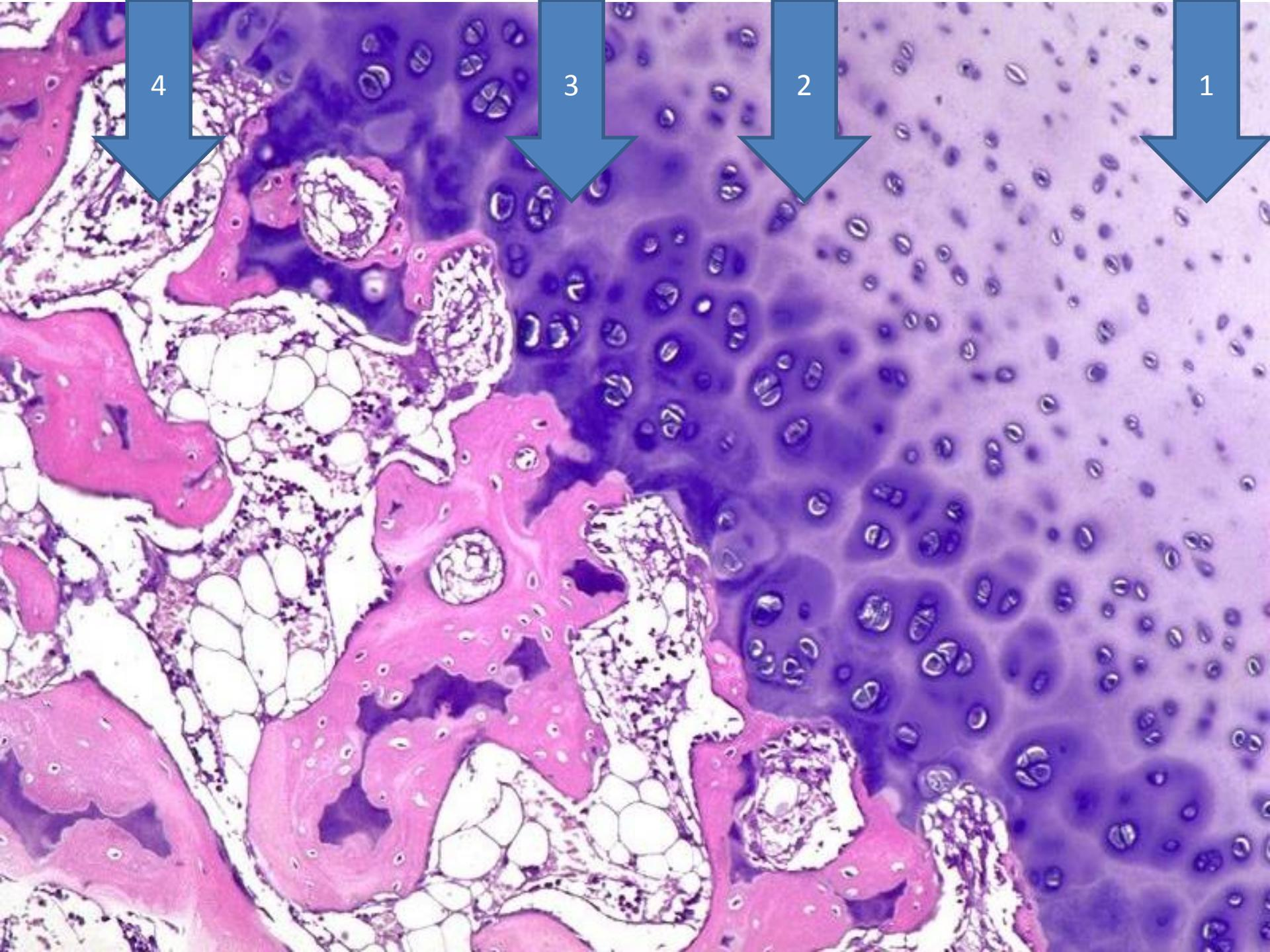

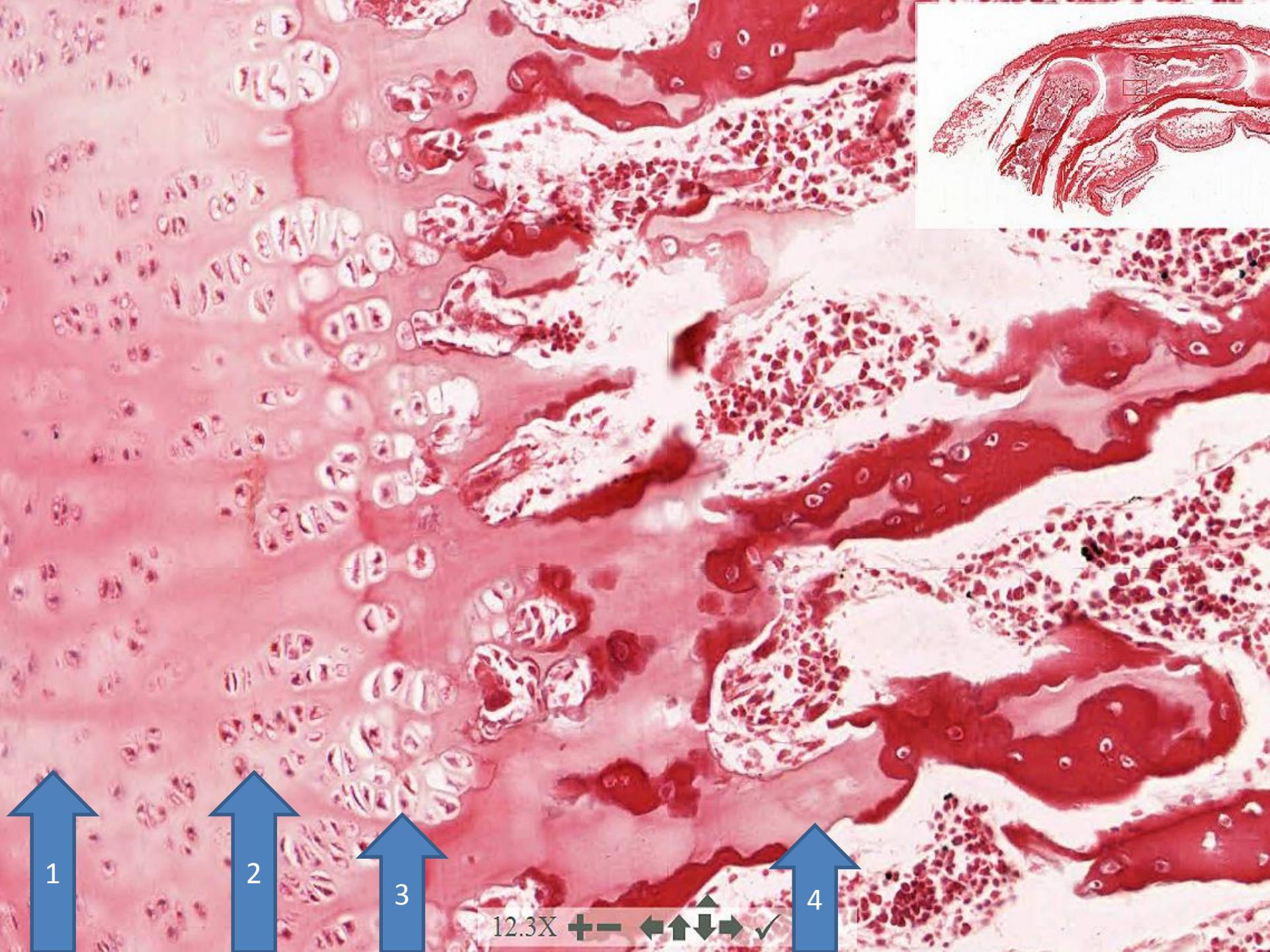

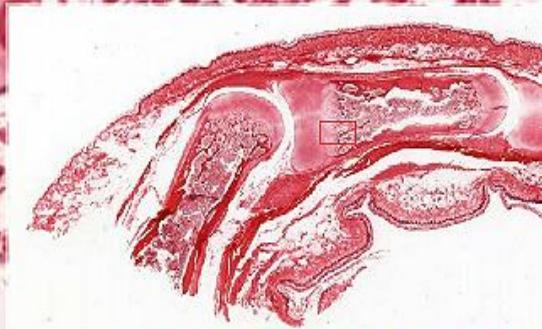

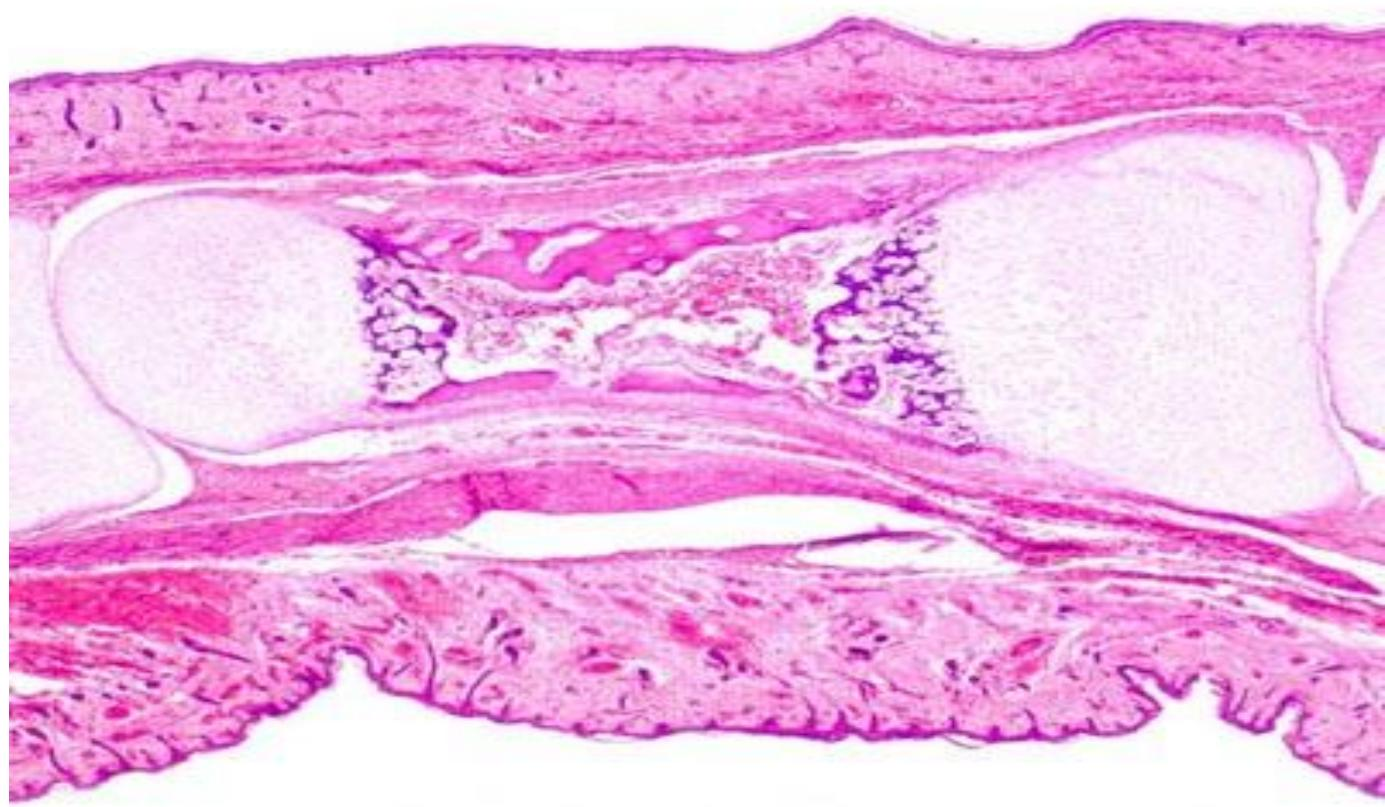

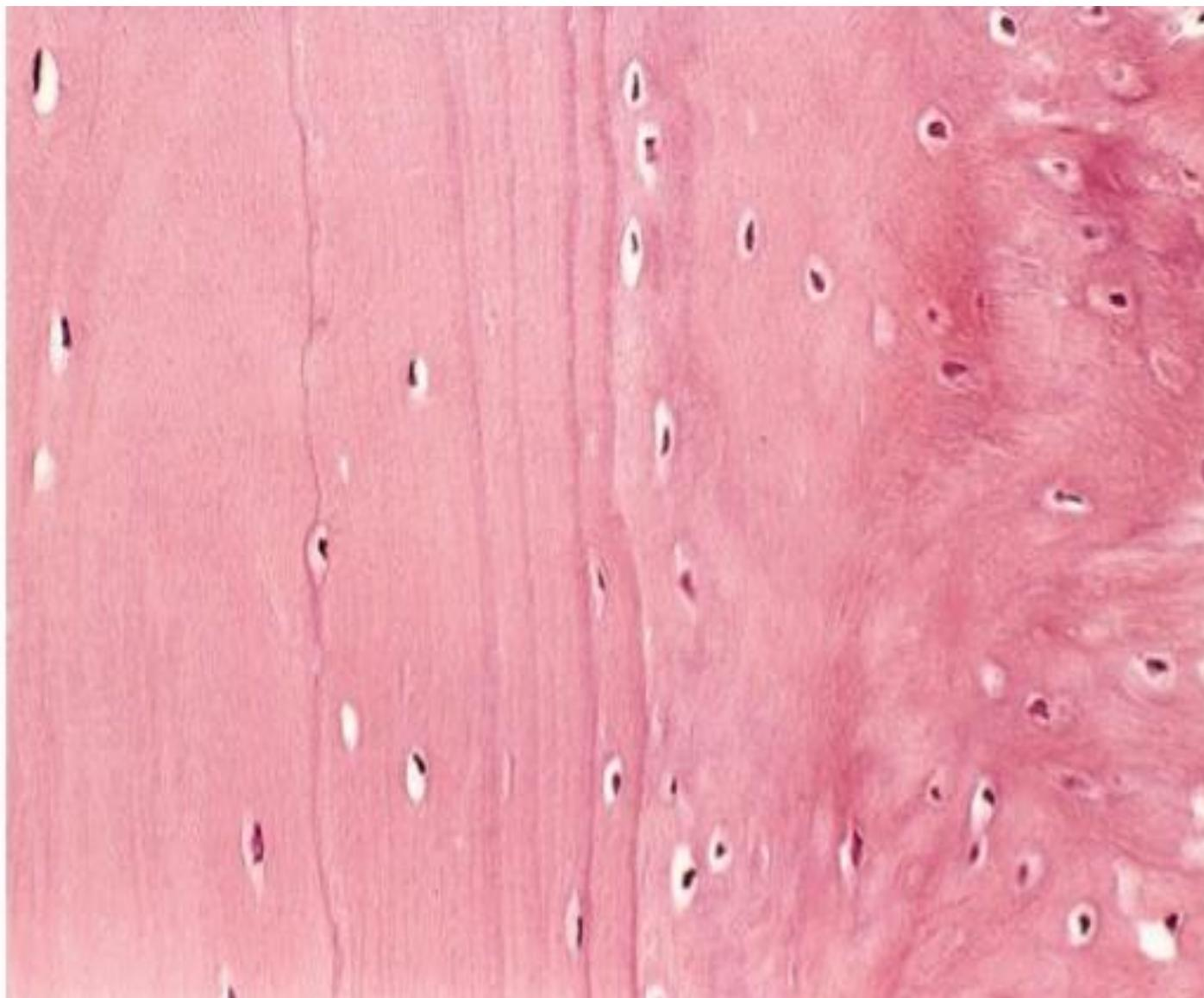

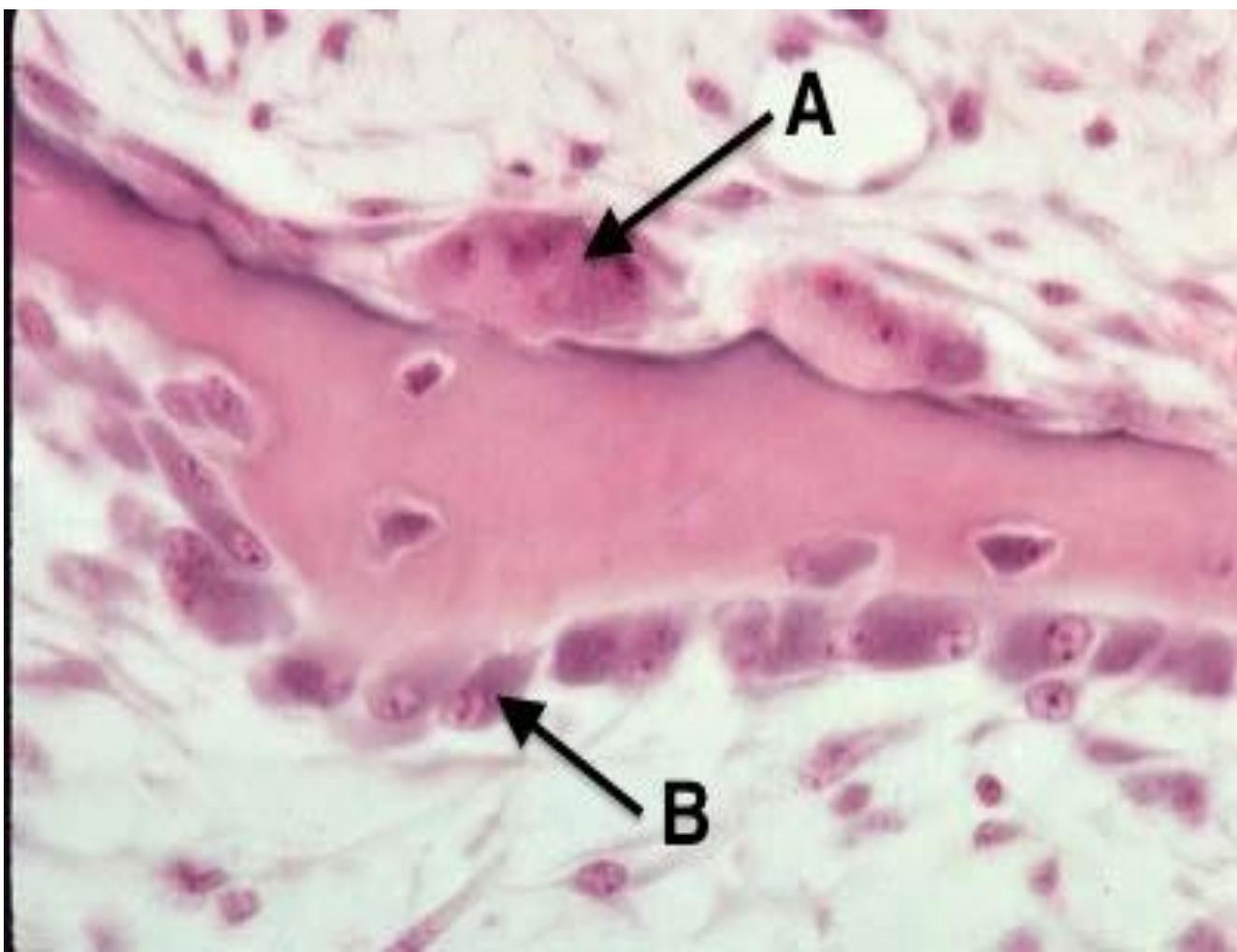

Muscle

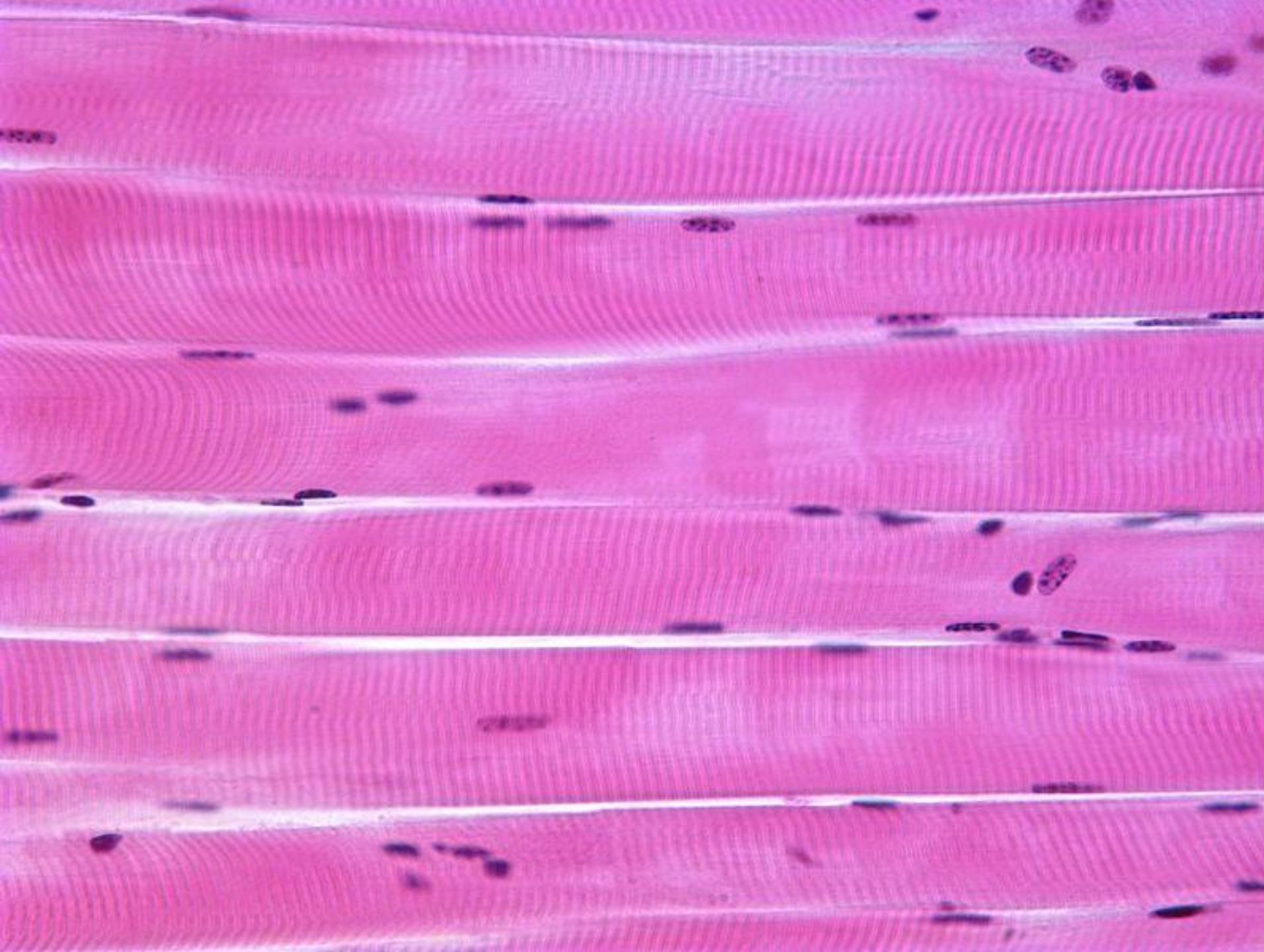

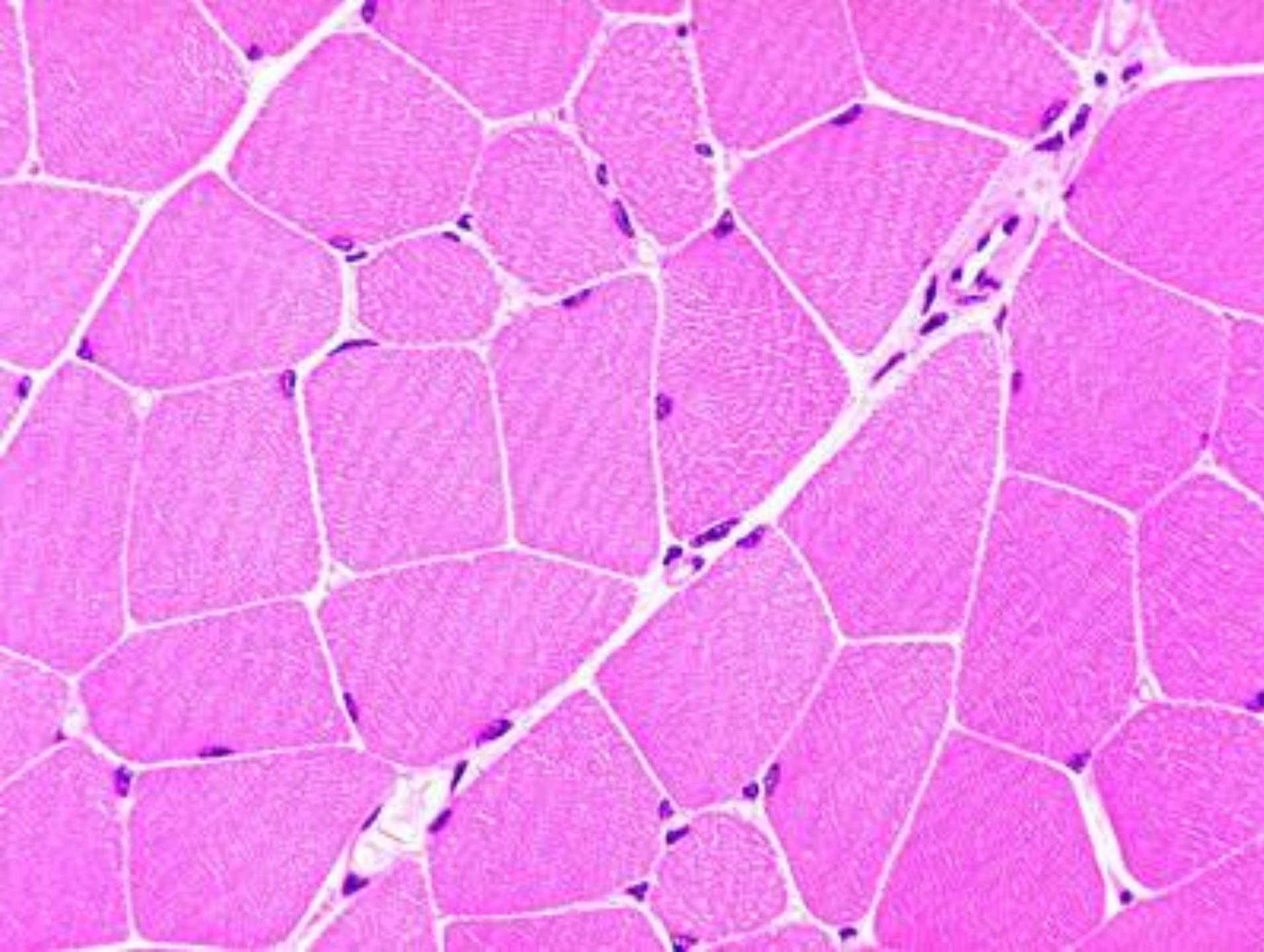

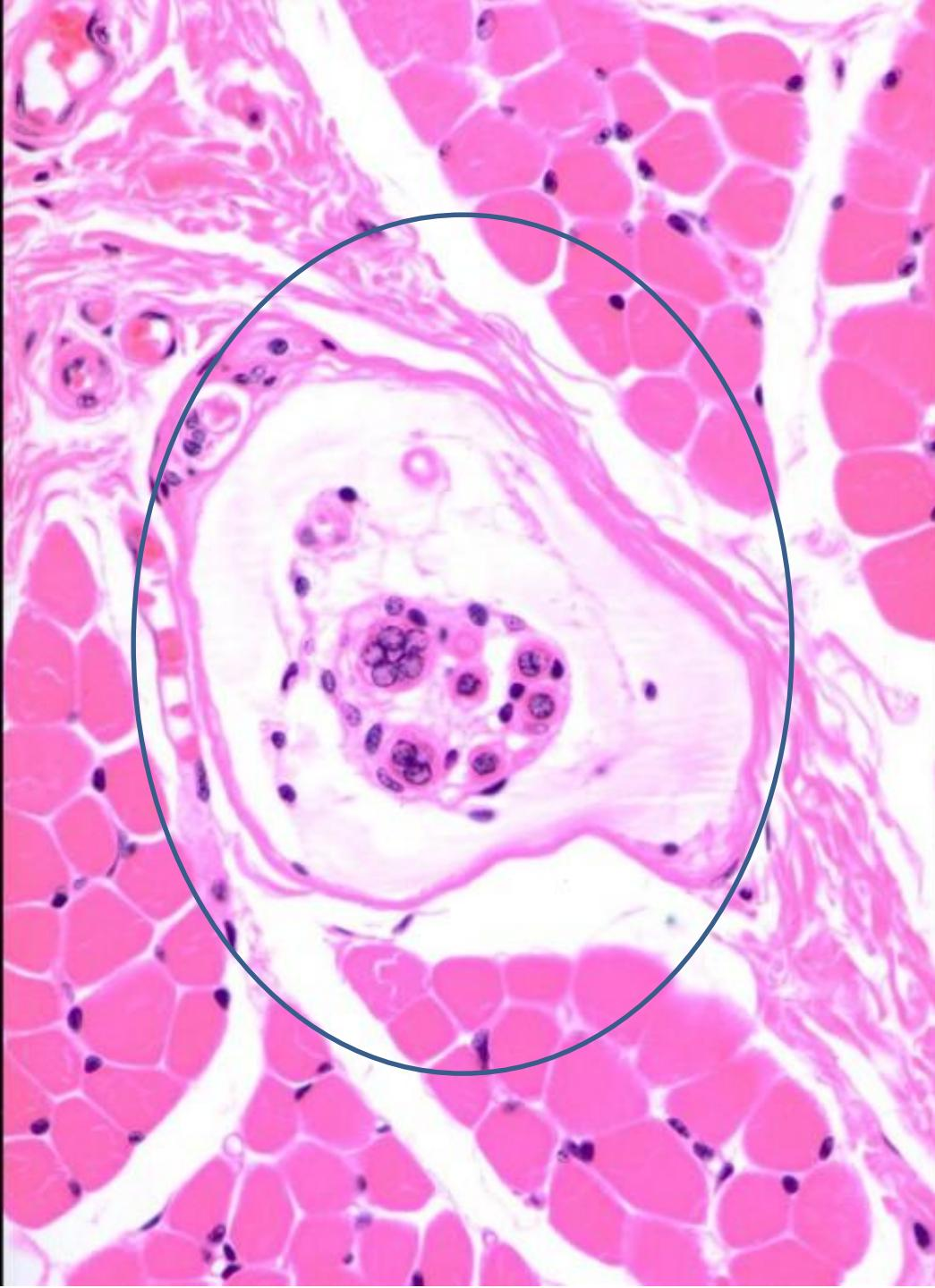

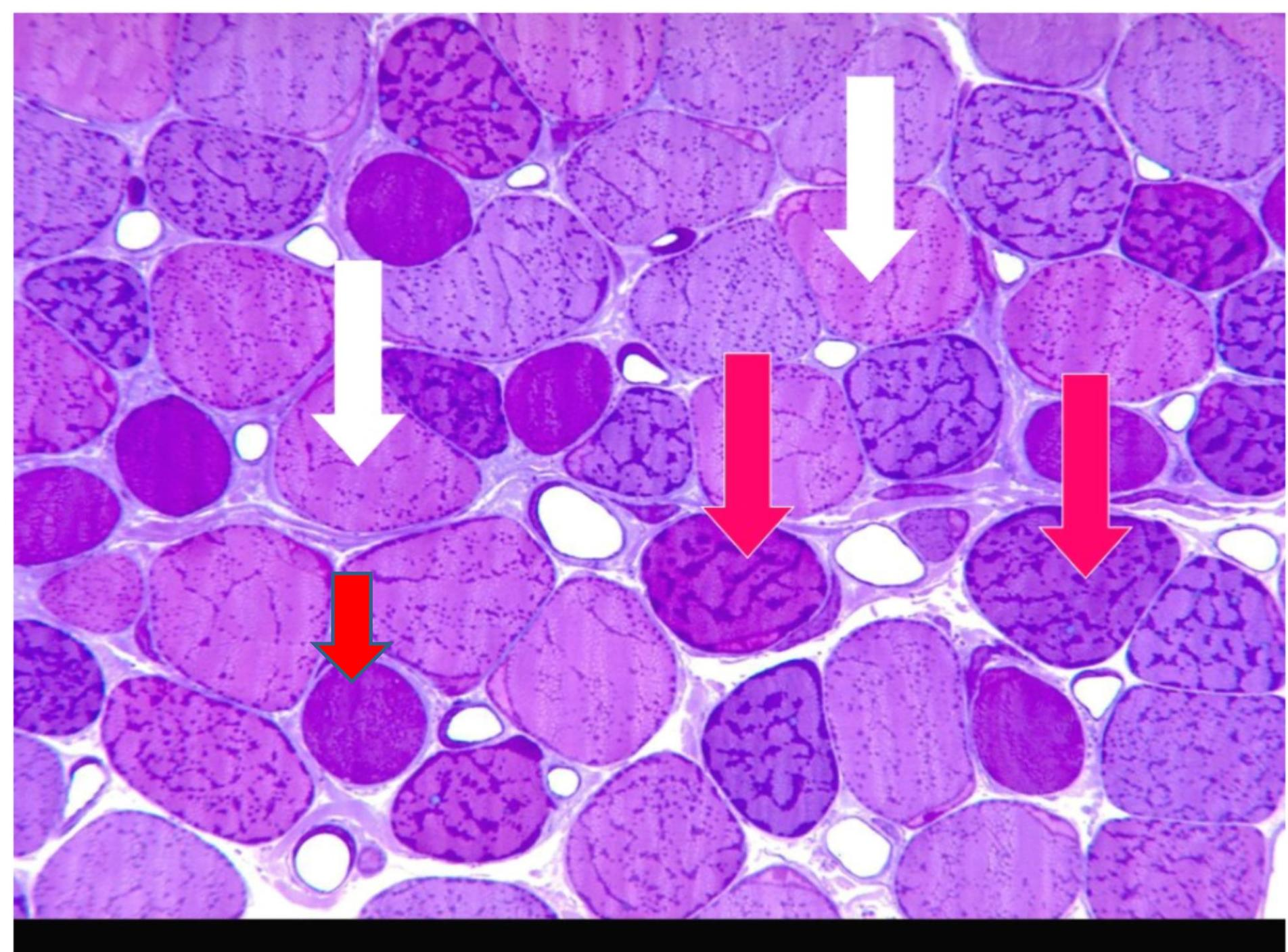

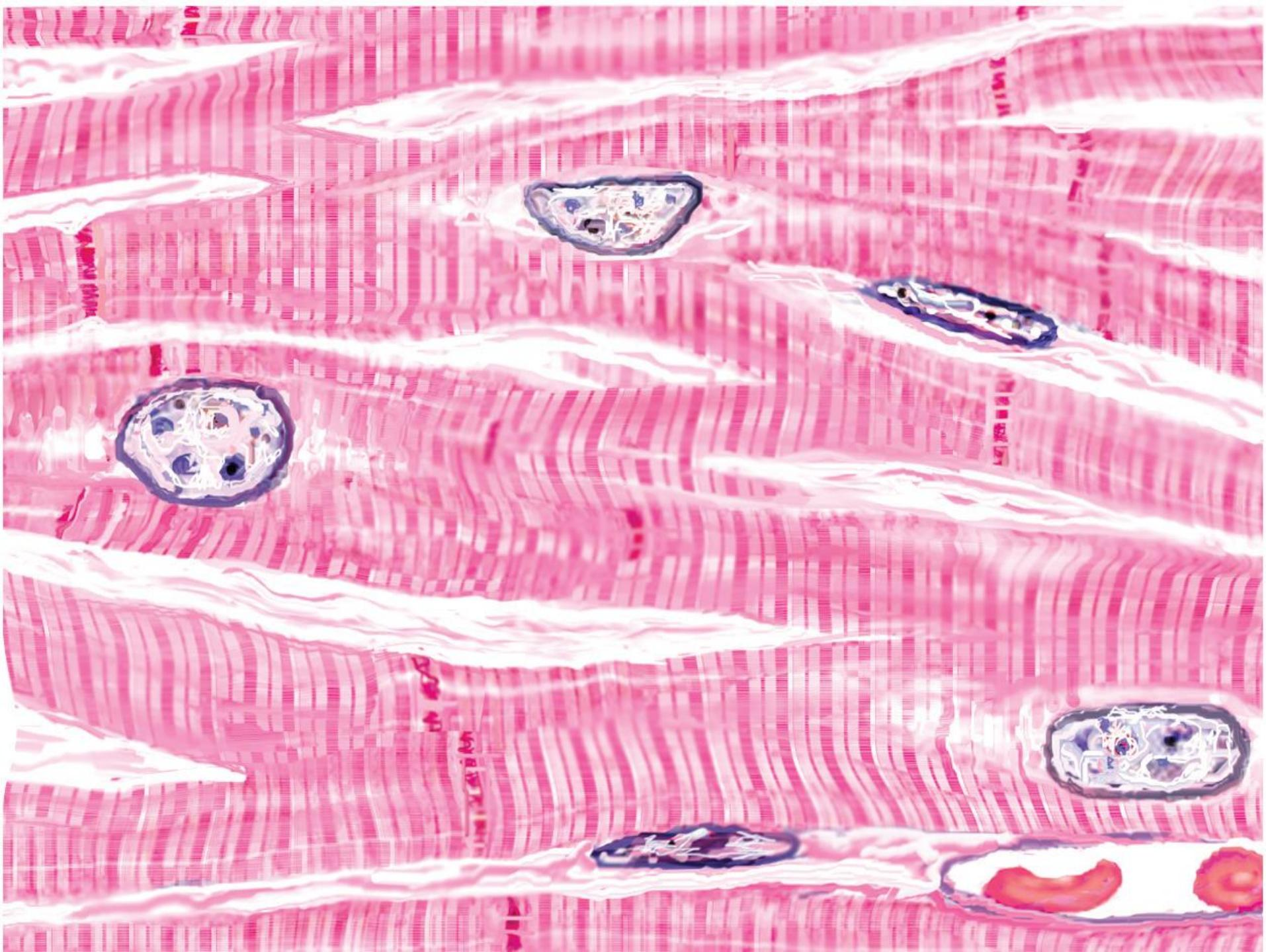

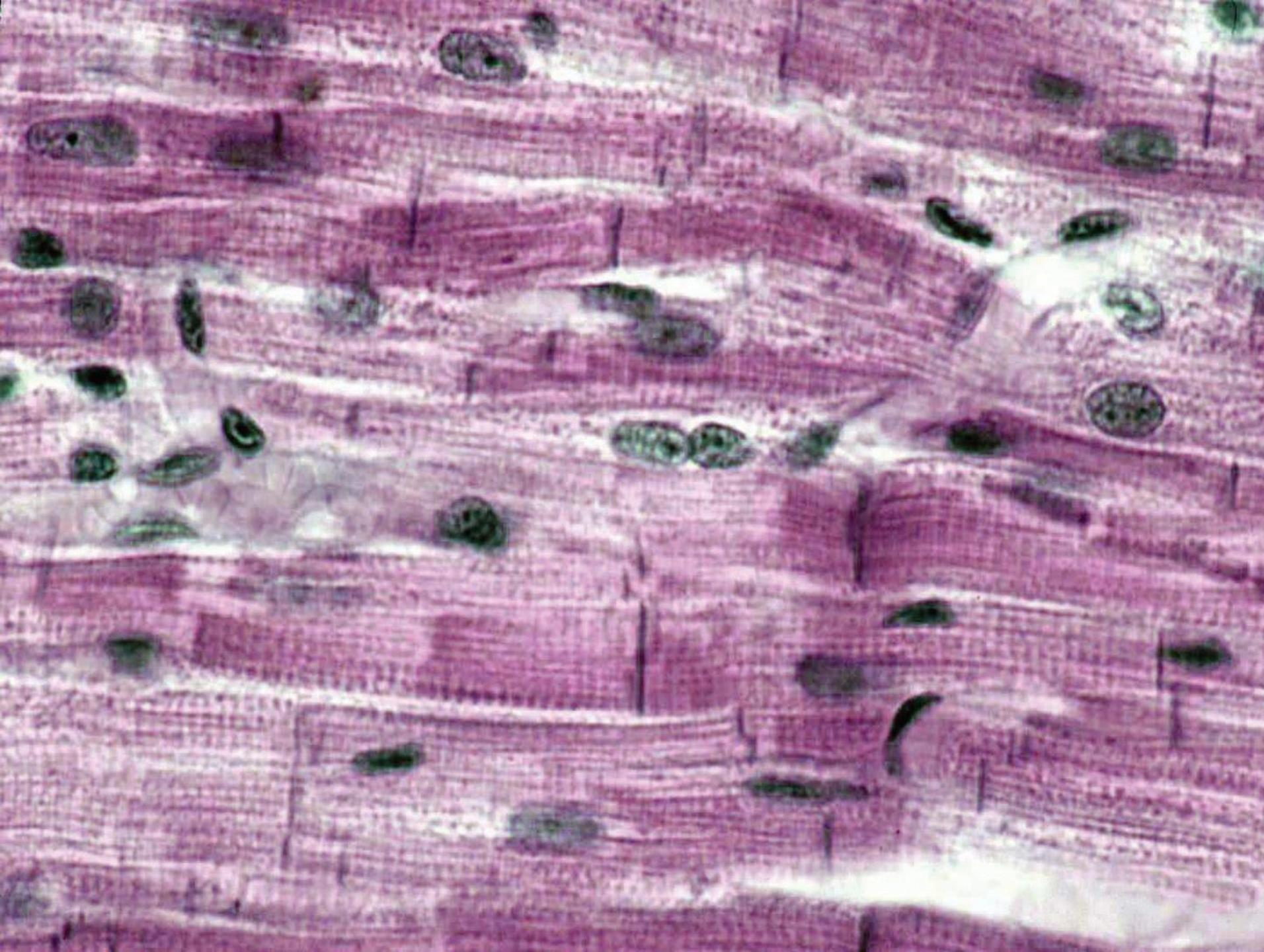

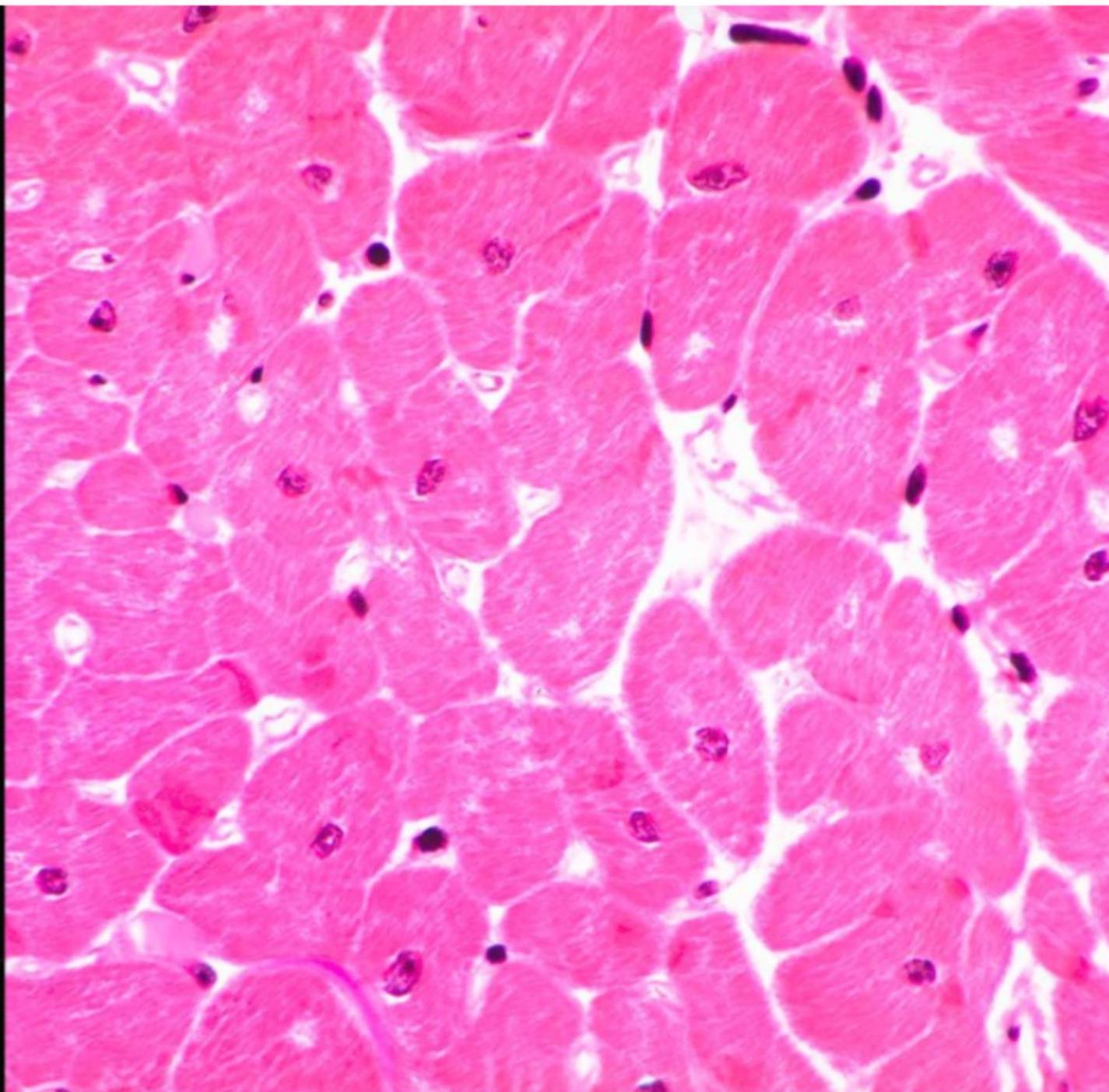

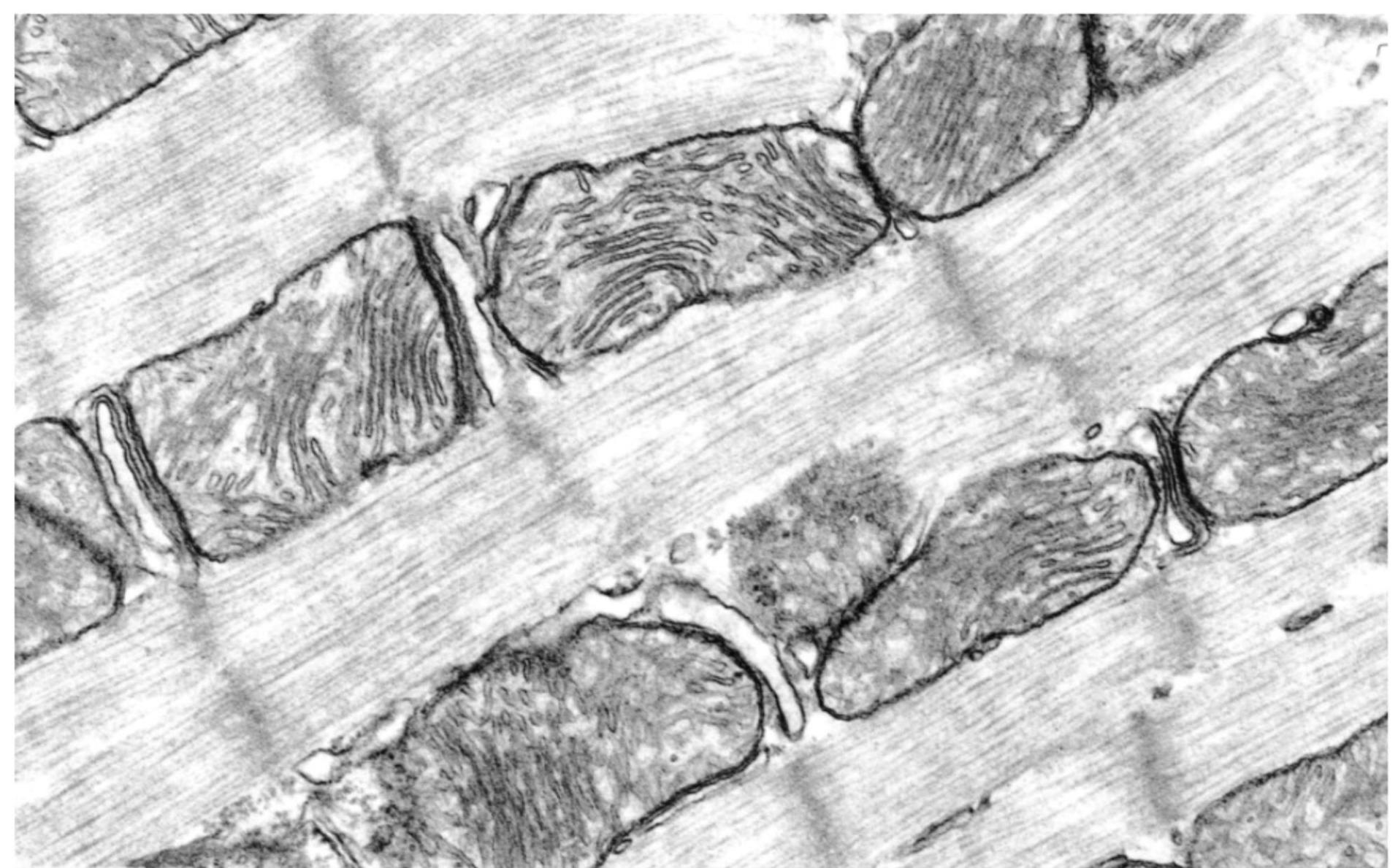

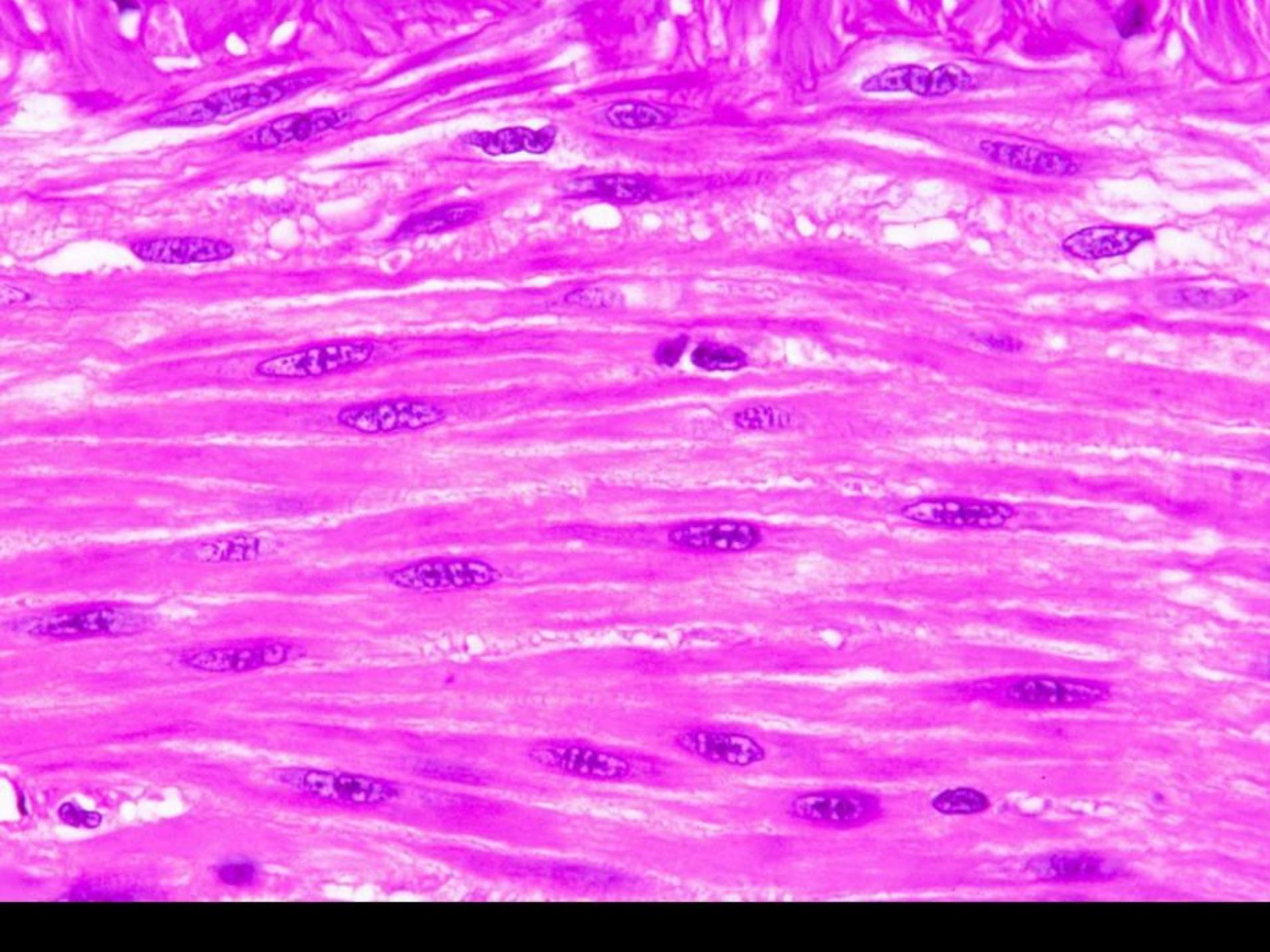

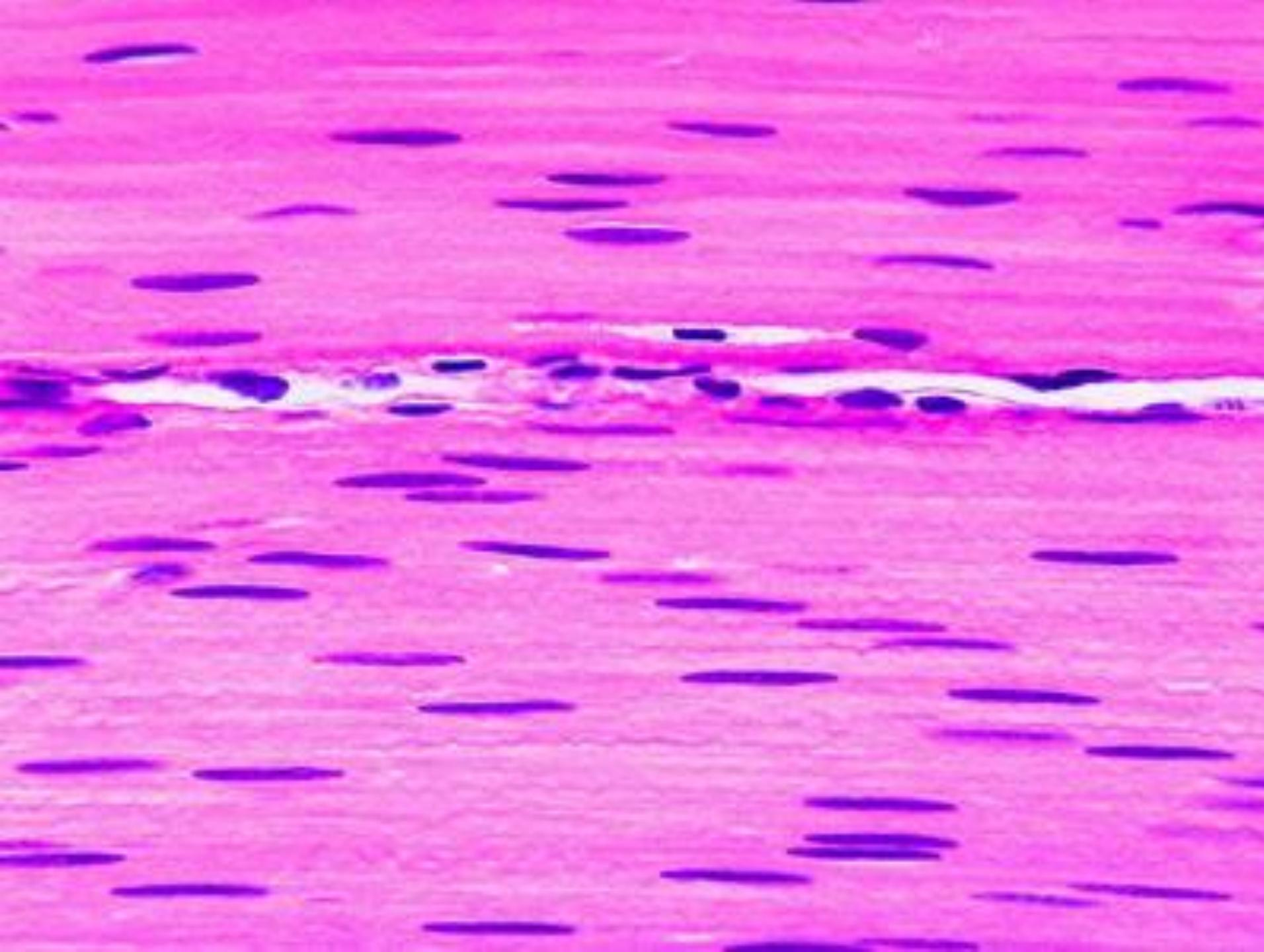

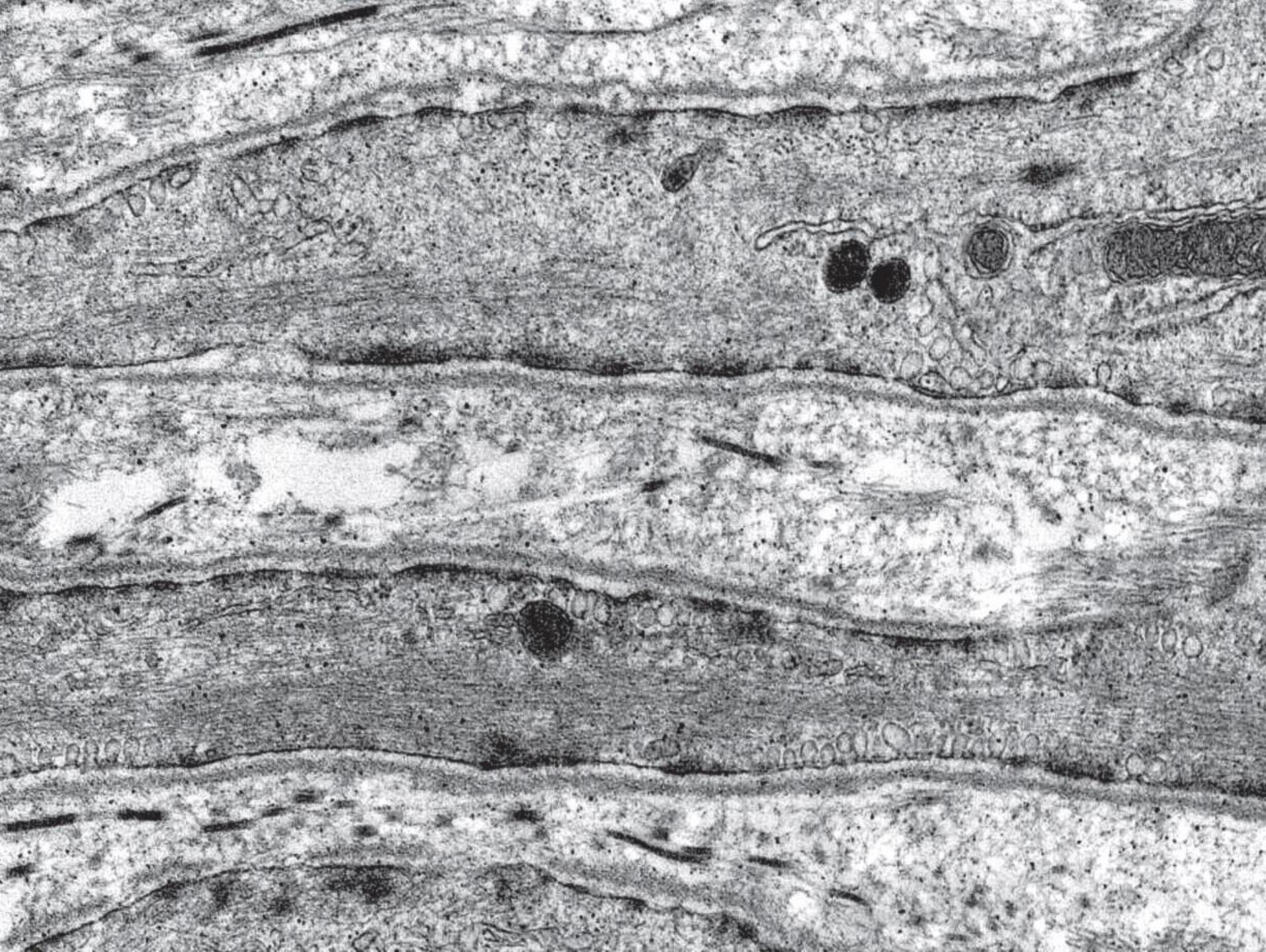

Skin





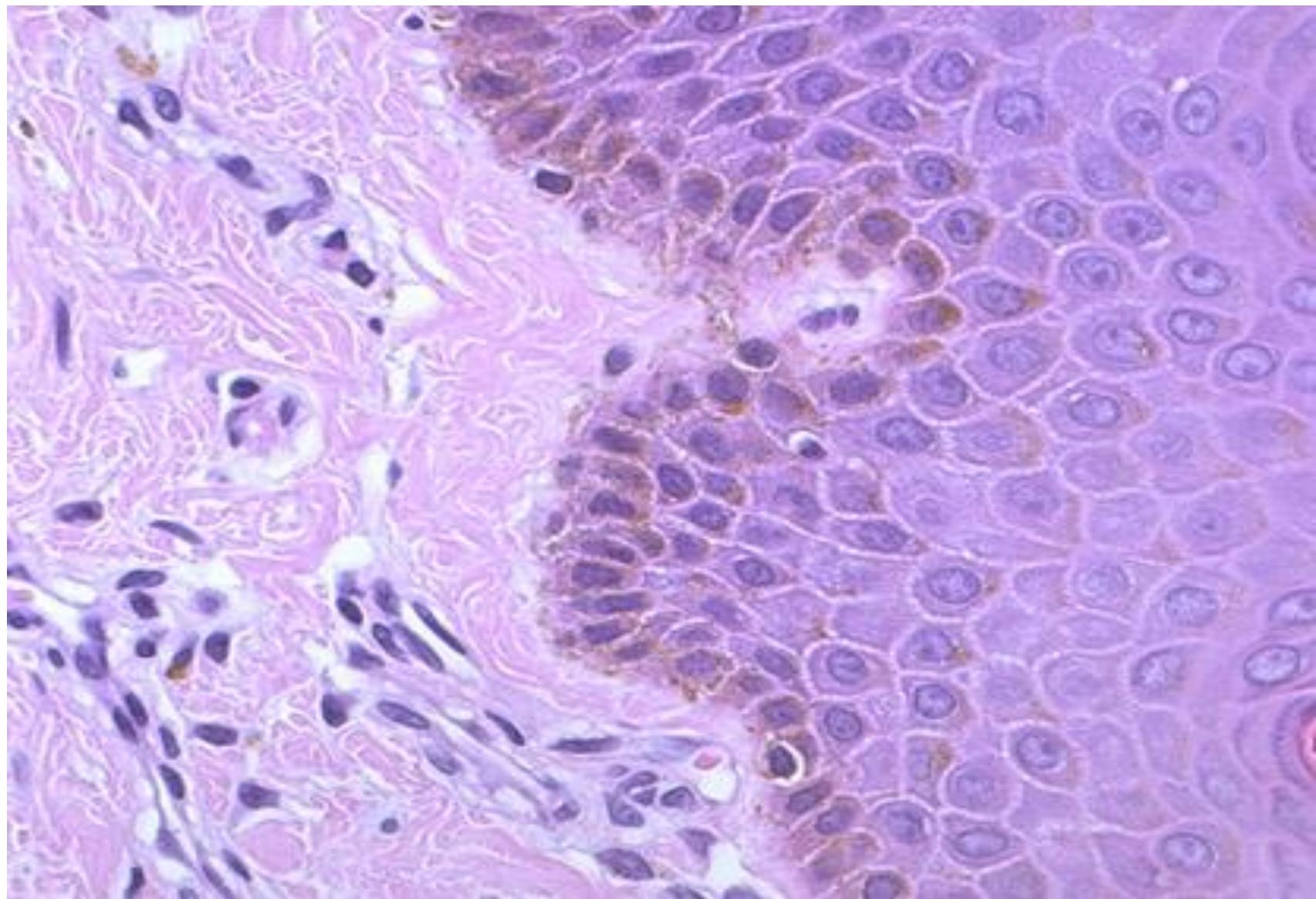

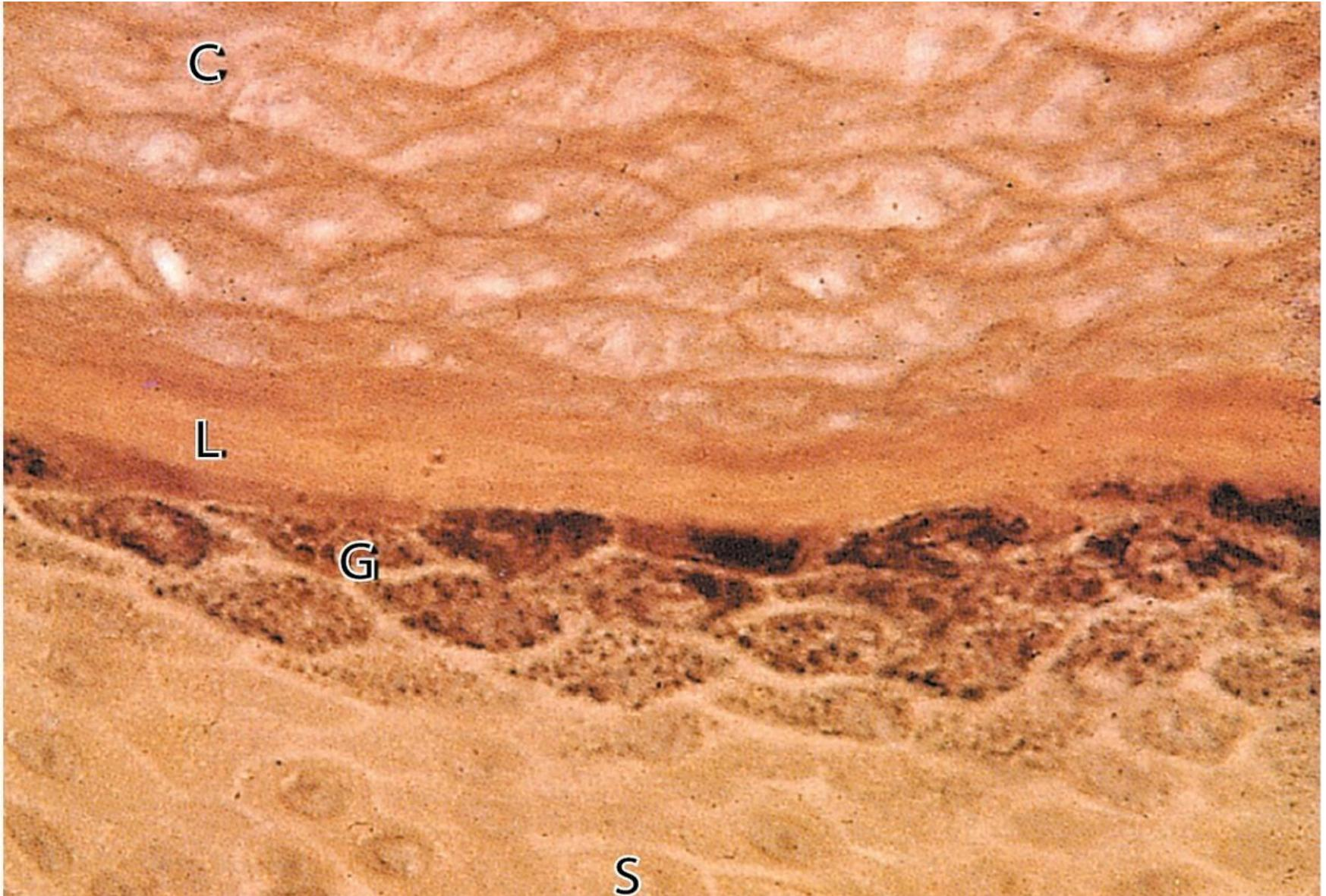

C

L

G

S

